โรงพยาบาลจักราช

30 ตำบล จักราช อำเภอ จักราช นครราชสีมา 30230

HN : 0125537

Name : นางกัญณิการ์ หล่านามน

Gender : หญิง

Age : 51 ปี

Operation Date : 12-06-2568 (12:00:24)

โครงการคัดกรองมะเร็งลำไส้ (Colonoscopy Screening)

Screening Report (Colonoscopy)

ENDOSCOPIST
พ.ญ.วิชชุตา กลมอ่อน

ASSISTANTS
N/A

ATTENDENT

PATIENT IN: 12:00:24
OPERATION TIME : 12:00:24 - 12:11:02 (10 Minutes)
WITHDRAWAL TIME :
INSERTION TIME :
PLACE :
ENDOSCOPE USED : medica SN 00000 [medica]
BRIEF HISTORY : FIT test positive
INDICATION : Fit Positive
ANESTHESIA : IV sedation
MEDICATION : Dormicum
Pethidine
PRE-DIAGNOSTIC : LGIB
BOWEL PREPARATION : Excellent
TECHNIQUE : None
FINDINGS:

Anal canal:	Normal
Rectum:	Normal
Sigmoid Colon:	Normal
Descending Colon:	Normal
Splenic flexure:	Normal
Transverse Colon:	Small sessile polyp at 80 cm from AV --> biopsy
Hepatic flexure:	Normal
Ascending Colon:	Normal
Appendiceal Orifice:	Normal
Cecum:	Normal
Terminal ileum:	Normal

POST-DIAGNOSTIC
K635 Colonic polyp
PROCEDURE
4523 Colonoscopy
4525 Biopsy
SPECIMEN : 1 polyp Bottle
COMPLICATION : No Immediate Complication
ESTIMATED BLOOD LOSS : N/A
BLOOD TRANSFUSION : N/A
PLAN : N/A

[1]Cecum

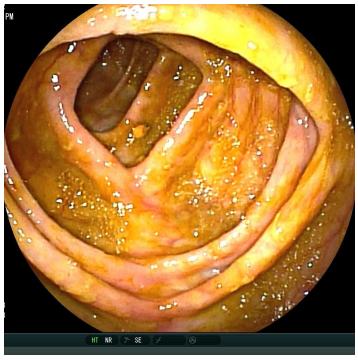
[2]Ascending Colon

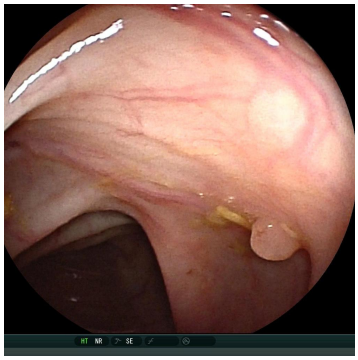
[3]Transverse Colon

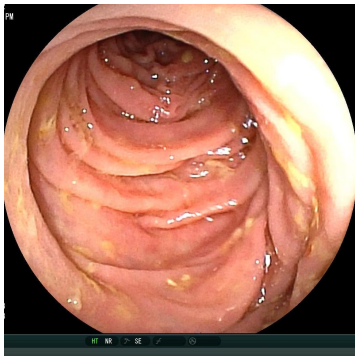
[4]Descending Colon

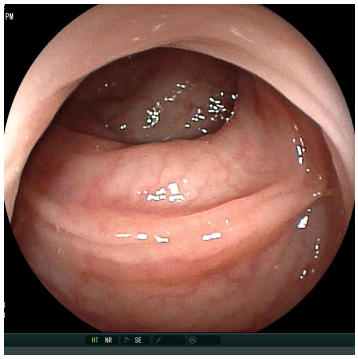
[5]Sigmoid Colon

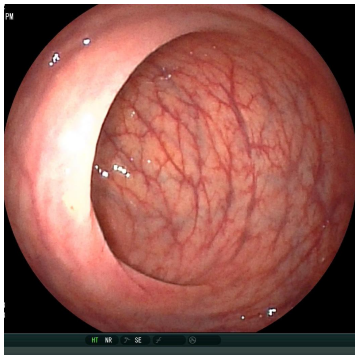
[6]Rectum

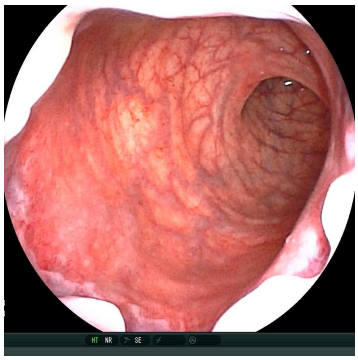
[7]Anal canal

Signature_____ พ.ญ.วิชชุตา กลมอ่อน

Reported by EndoCAPTURE