



โรงพยาบาลพุทธชินราช
989/17, แขวงนวลจันทร์ เขตบึงกุ่ม
กรุงเทพมหานคร 10230

HN : 06-TEST

Patient Name : นางหก ส่องกล้อง

Location :

Operation Date : 23-07-2568

Treatment Coverage :

AN :

Gender : Female

Age : 66 ปี

หน่วยส่องกล้องทางเดินอาหาร

Digestive Endoscopy Department

Digestive Endoscopy Report (Colonoscopy)

ENDOSCOPIST

CONSULTANT

ENDOSCOPY NURSE

ASSISTANTS

อ.ณรงค์ศักดิ์ รุ่งสกุลกิจ

PATIENT IN: 13:36:24

OPERATION TIME : 13:36:24 -
13:36:32 (0 Minutes)

WITHDRAWAL TIME : -

PLACE : Scope 2

ENDOSCOPE USED :

BRIEF HISTORY :

INDICATION :

ANESTHESIA : N/A

MEDICATION : N/A

BOWEL PREPARATION :

Good

TECHNIQUE : None

FINDINGS:

Terminal ileum: Unremarkable

Cecum: N/A

Appendiceal Orifice: Unremarkable

Ascending Colon: Unremarkable

Hepatic flexure: Unremarkable

Transverse Colon: Unremarkable

Splenic flexure: Unremarkable

Descending Colon: Unremarkable

Sigmoid Colon: Unremarkable

Rectum: Unremarkable

Anal canal: Unremarkable

POST-DIAGNOSTIC

K621 Rectal polyp

Simple Test - Diagnostic

PROCEDURE

4525 Biopsy

COMPLICATION : Hypoxia

ESTIMATED BLOOD LOSS :

N/A

BLOOD TRANSFUSION : N/A

PLAN : N/A



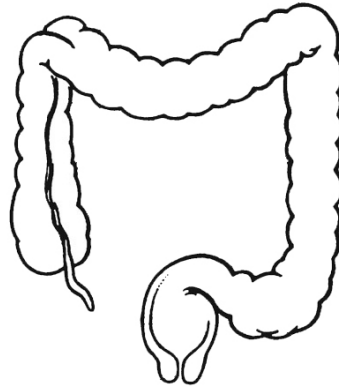

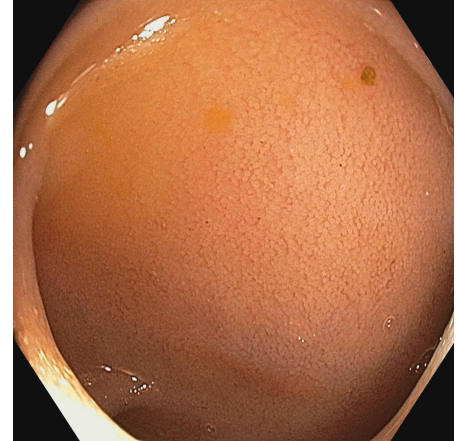

[1]Simple Test



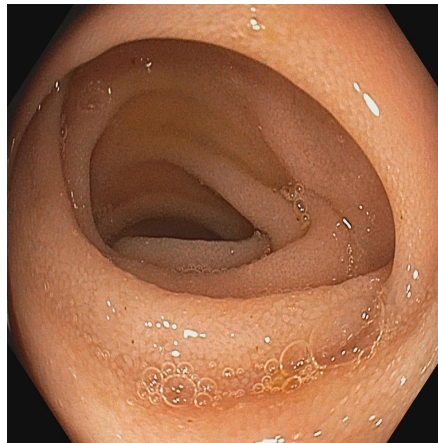

[2]Ascending Colon



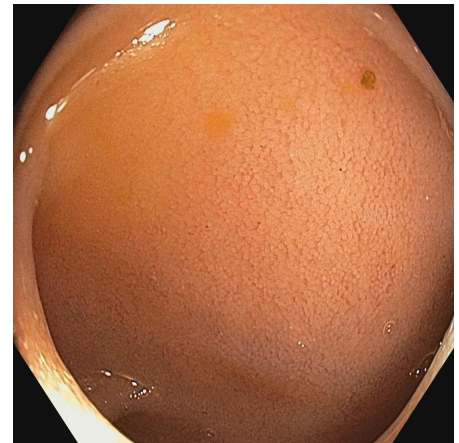

[3]



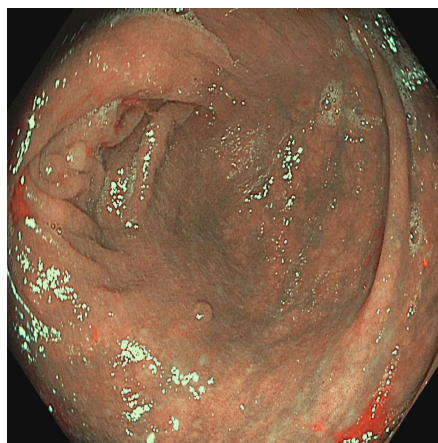

[4]Polyp



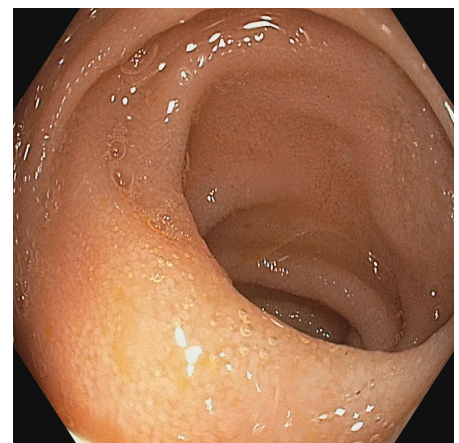

[5]



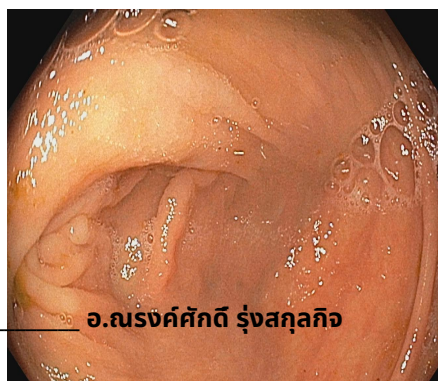

อ.ณรงค์ศักดิ์ รุ่งสกุลกิจ

Signature

Reported by EndoINDEX