



โรงพยาบาลพุทธชินราช
989/17, แขวงนวลจันทร์ เขตบึงกุ่ม
กรุงเทพมหานคร 10230

HN : 06-TEST

Patient Name : นางหก ส่องกล้อง

Location :

Operation Date : 23-07-2568

Treatment Coverage :

AN :

Gender : Female

Age : 66 ปี

หน่วยส่องกล้องทางเดินอาหาร

Digestive Endoscopy Department

Digestive Endoscopy Report (Colonoscopy)

ENDOSCOPIST

CONSULTANT

ENDOSCOPY NURSE

ASSISTANTS

อ.ณรงค์ศักดิ์ รุ่งสกุลกิจ

PATIENT IN: 13:36:24

OPERATION TIME : 13:36:24 - 13:36:32 (0 Minutes)

WITHDRAWAL TIME : -

PLACE : Scope 2

ENDOSCOPE USED :

BRIEF HISTORY :

INDICATION :

ANESTHESIA : N/A

MEDICATION : N/A

BOWEL PREPARATION : Good

TECHNIQUE : None

FINDINGS:

Terminal ileum:	Unremarkable
Cecum:	N/A
Appendiceal Orifice:	Unremarkable
Ascending Colon:	Unremarkable
Hepatic flexure:	Unremarkable
Transverse Colon:	Unremarkable
Splenic flexure:	Unremarkable
Descending Colon:	Unremarkable
Sigmoid Colon:	Unremarkable
Rectum:	Unremarkable
Anal canal:	Unremarkable

POST-DIAGNOSTIC

K621 Rectal polyp

Simple Test - Diagnostic

PROCEDURE

4525 Biopsy

COMPLICATION : Hypoxia

ESTIMATED BLOOD LOSS : N/A

BLOOD TRANSFUSION : N/A

PLAN : N/A



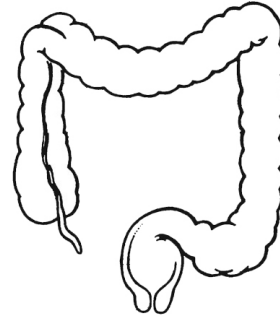

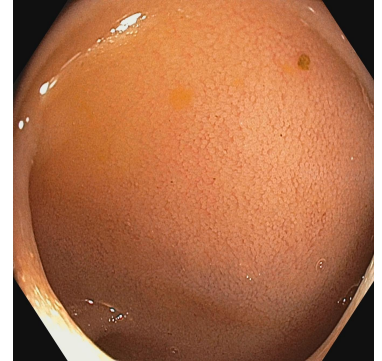

[1] Simple Test



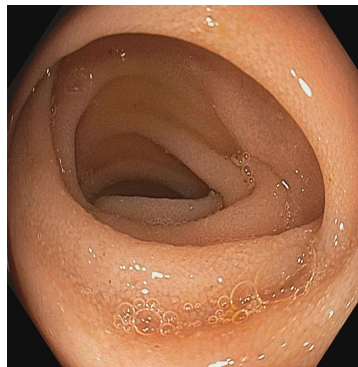

[2] Ascending Colon



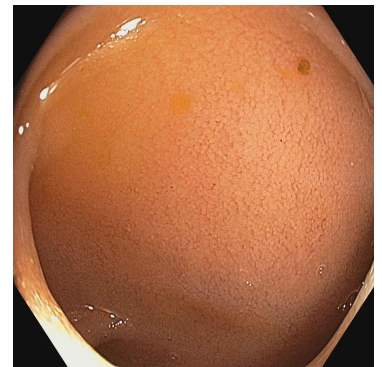

[3]



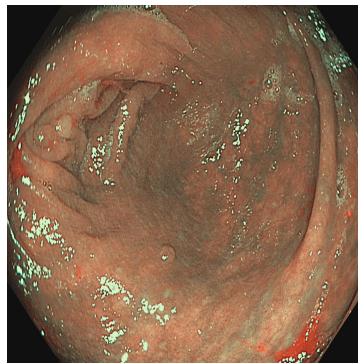

[4] Polyp



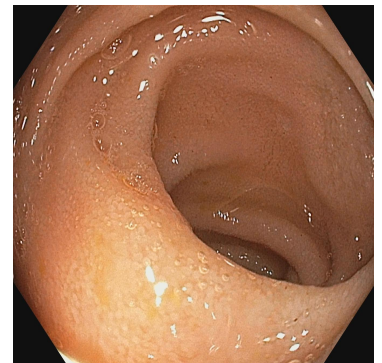

[5]



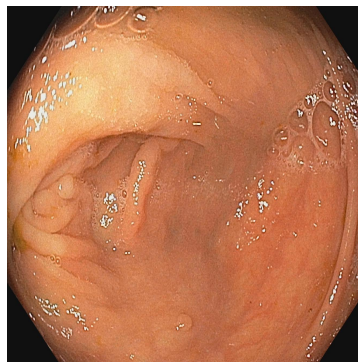

[6]

Signature _____ อ.ณรงค์ศักดิ์ รุ่งสกุลกิจ

Reported by EndoINDEX