โรงพยาบาลเลย

32/1 ถ.มลิวรรณ หมู่ 1 ตำบล/แขวง กุดป่อง อำเภอ/เขต เมืองเลย จังหวัด เลย 42000

HN : 0079318

Name : นางคำปุน สุวรรณชัย
Gender : หญิง
Age : 55 ปี
Operation Date : 14-06-2568 (11:20:40)

โครงการคัดกรองมะเร็งลำไส้ (Colonoscopy Screening)
Screening Report (Colonoscopy)

ENDOSCOPIST
พญ.เขมิสรา ฤกษ์สุดแสน

ASSISTANTS
N/A

ATTENDENT

PATIENT IN: 11:20:40
OPERATION TIME : 11:20:40 - 11:52:35 (31 Minutes)
WITHDRAWAL TIME :
INSERTION TIME :
PLACE : Station 1
ENDOSCOPE USED : medica SN 00000 [medica]
BRIEF HISTORY : FIT positive
INDICATION : CRC screening
Fit Positive
ANESTHESIA : TIVA
MEDICATION : N/A
PRE-DIAGNOSTIC :
Boston Bowel Prep Score : -
BOWEL PREPARATION : Excellent
TECHNIQUE : None
FINDINGS:

Anal canal:	Normal
Rectum:	Normal
Sigmoid Colon:	Normal
Descending Colon:	Normal
Splenic flexure:	Normal
Transverse Colon:	Normal
Hepatic flexure:	Normal
Ascending Colon:	sessile colonic polyp 0.2cm at ascending colon S/P polypectomy with forcep and hemocilp*1, diverticulum seen no bleeding
Appendiceal Orifice:	Normal
Cecum:	Normal
Terminal ileum:	N/A

POST-DIAGNOSTIC
K635 Colonic polyp
PROCEDURE
4523 Colonoscopy
4542 Polypectomy
Hemoclip 1 pcs.
SPECIMEN : colonic polyp 1 Bottle
COMPLICATION : No Immediate Complication
ESTIMATED BLOOD LOSS : N/A
BLOOD TRANSFUSION : N/A
PLAN : N/A

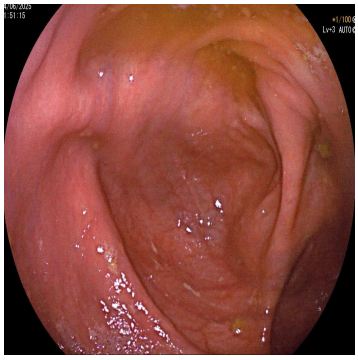
[1]

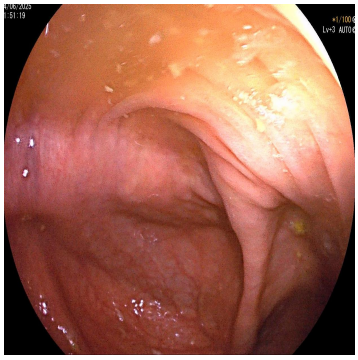
[2]

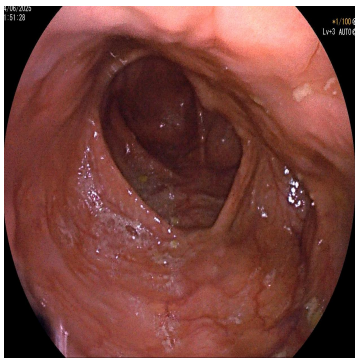
[3]

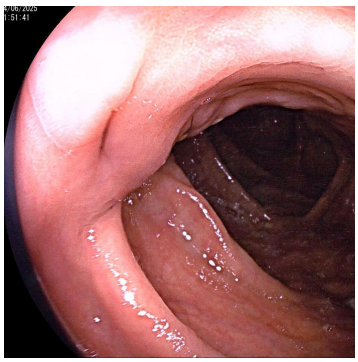
[4]diverticulum

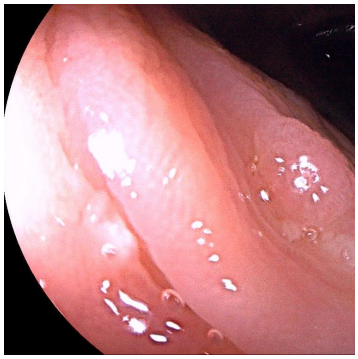
[5]colonic polyp

[6]

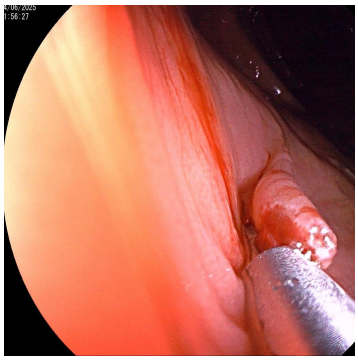
[7]

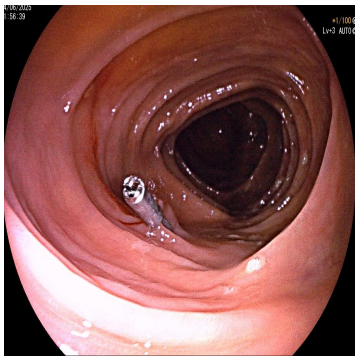
[8]

Signature พญ.เขมิสรา ฤกษ์สุดแสน **Reported by EndoCAPTURE**

โรงพยาบาลเลย

32/1 ถ.มลิวรรณ หมู่ 1 ตำบล/แขวง กุดป่อง อำเภอ/เขต เมืองเลย จังหวัด เลย 42000

HN : 0079318

Name : นางคำปุน สุวรรณชัย
Gender : หญิง
Age : 55 ปี
Operation Date : 14-06-2568 (11:20:40)

โครงการคัดกรองมะเร็งลำไส้ (Colonoscopy Screening)
Screening Report (Colonoscopy)

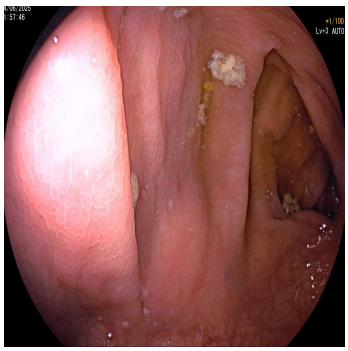
[9]

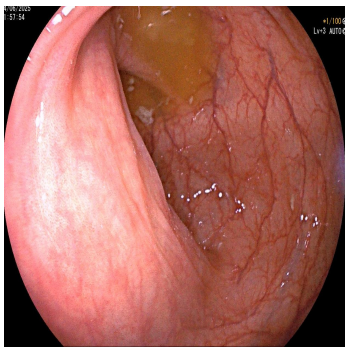
[10]

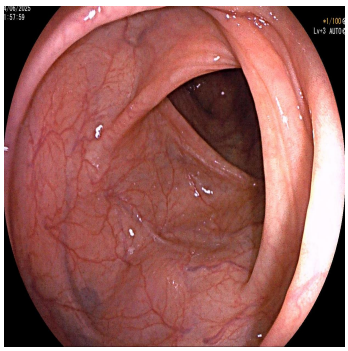
[11]

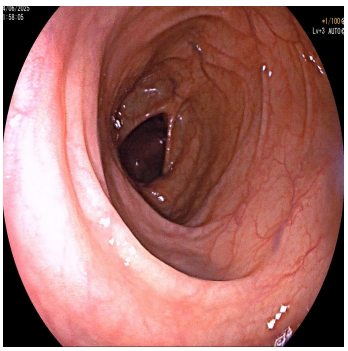
[12]

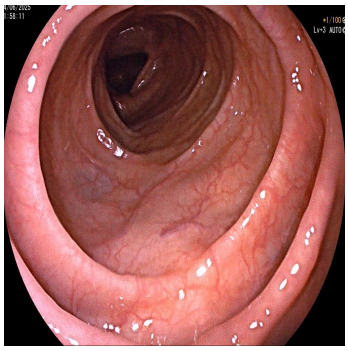
[13]

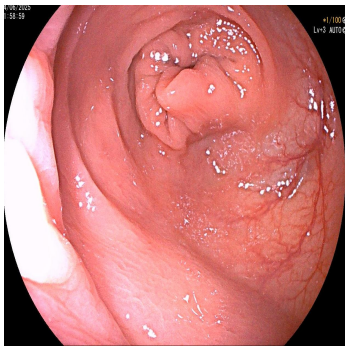
[14]

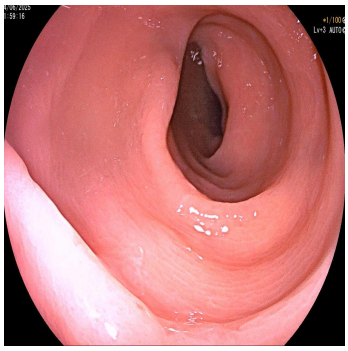
[15]

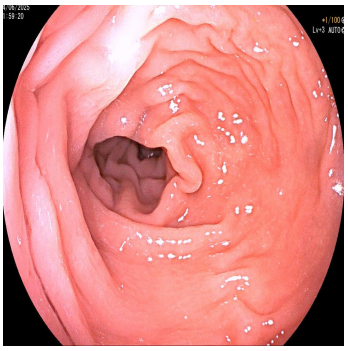
[16]

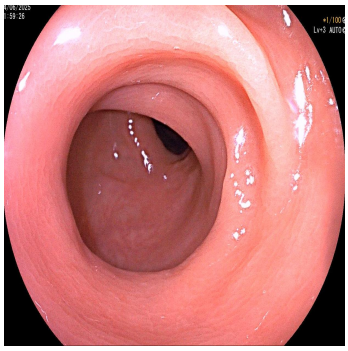
[17]

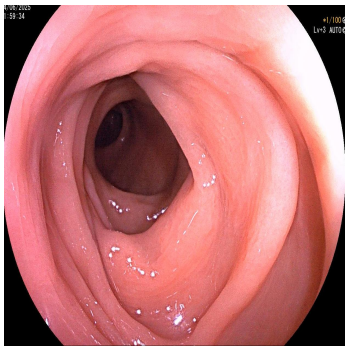
[18]

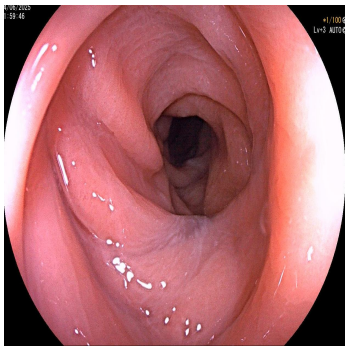
[19]

[20]

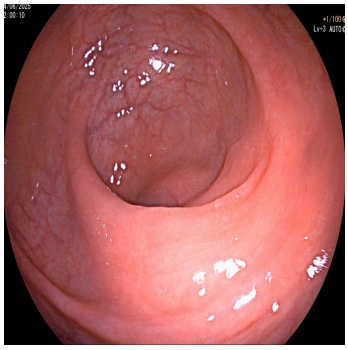
[21]

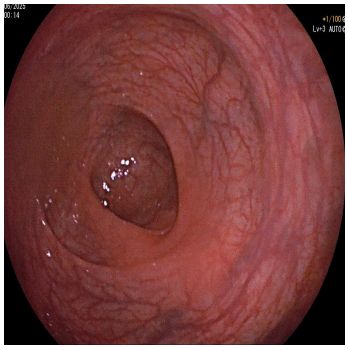
[22]

Signature พญ.เขมิสรา ฤกษ์สุดแสน Reported by EndoCAPTURE