



โรงพยาบาลเลย

32/1 ถ.มลิวรรณ หมู่ 1 ตำบล/แขวง กุดป่อง อำเภอ/เขต เมืองเลย จังหวัด
เลย 42000

HN : 0084922

Name : นางสาวเวียน อธิสมงคล

Gender : หญิง

Age : 54 ปี

Operation Date : 14-06-2568 (12:50:00)

โครงการคัดกรองมะเร็งลำไส้ (Colonoscopy Screening)

Screening Report (Colonoscopy)

ENDOSCOPIST

นพปฐมพงษ์ ตั้งจิตธรรม

ASSISTANTS

N/A

ATTENDENT

PATIENT IN: -

OPERATION TIME: -

WITHDRAWAL TIME: -

INSERTION TIME: -

PLACE: -

ENDOSCOPE USED: -

BRIEF HISTORY: -

INDICATION: -

ANESTHESIA: N/A

MEDICATION: N/A

Boston Bowel Prep Score: -

BOWEL PREPARATION: Good

TECHNIQUE: None

FINDINGS:

Anal canal:

Normal

Rectum:

Normal

Sigmoid Colon:

Normal

Descending Colon:

Normal

Splenic flexure:

Normal

Transverse Colon:

Normal

Hepatic flexure:

Normal

Ascending Colon:

Normal

Appendiceal Orifice:

Normal

Cecum:

Normal

Terminal ileum:

Normal

POST-DIAGNOSTIC

Normal Colonoscopy

PROCEDURE

4523 Colonoscopy

COMPLICATION: None Complication

ESTIMATED BLOOD LOSS: N/A

BLOOD TRANSFUSION: N/A

PLAN: N/A



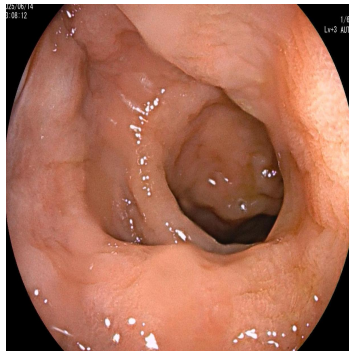

[1]Anal canal



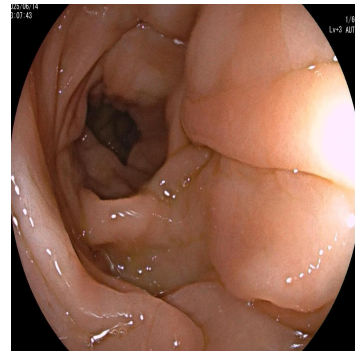

[2]Rectum



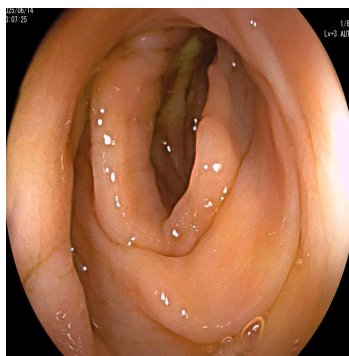

[3]Sigmoid Colon



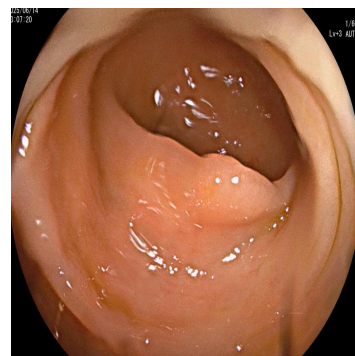

[4]Sigmoid Colon



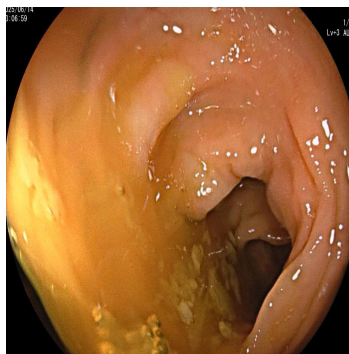

[5]Sigmoid Colon



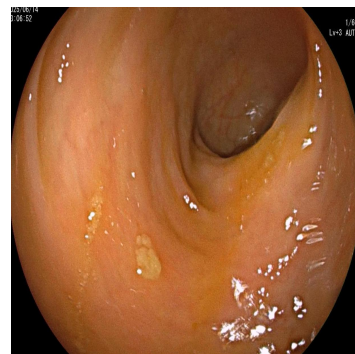

[6]Descending Colon



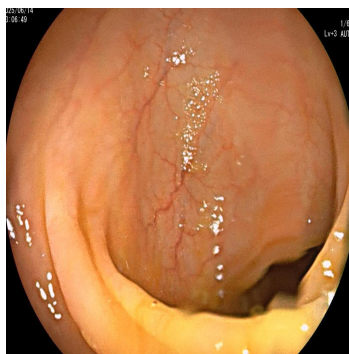

[7]Descending Colon



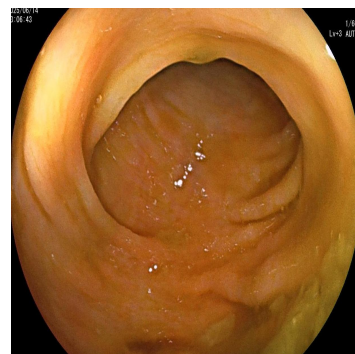

[8]Splenic flexure

Signature

นพปฐมพงษ์ ตั้งจิตธรรม

Reported by EndoCAPTURE



โรงพยาบาลเลย

32/1 ถ.มลิวรรณ หมู่ 1 ตำบล/แขวง กุดป่อง อำเภอ/เขต เมืองเลย จังหวัด
เลย 42000

HN : 0084922

Name : นางสาวเวียน อธิสมงคล

Gender : หญิง

Age : 54 ปี

Operation Date : 14-06-2568 (12:50:00)

โครงการคัดกรองมะเร็งลำไส้ (Colonoscopy Screening)
Screening Report (Colonoscopy)



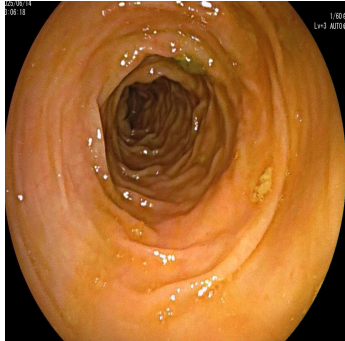

[9] Transverse Colon



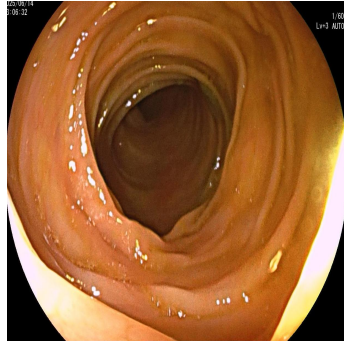

[10]



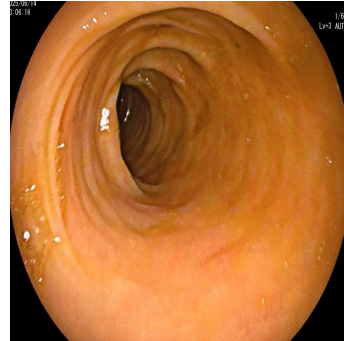

[11]



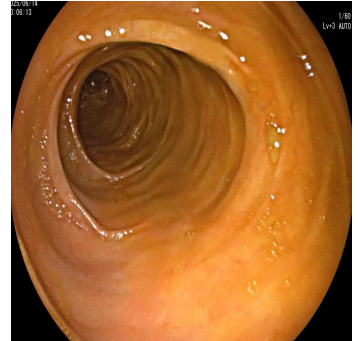

[12] Transverse Colon



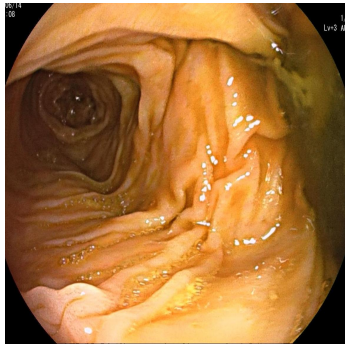

[13] Transverse Colon



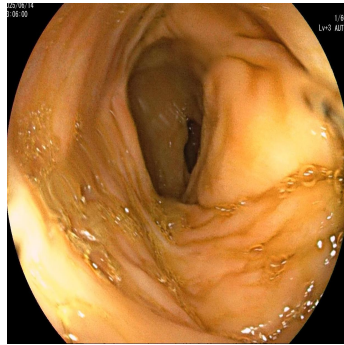

[14] Transverse Colon



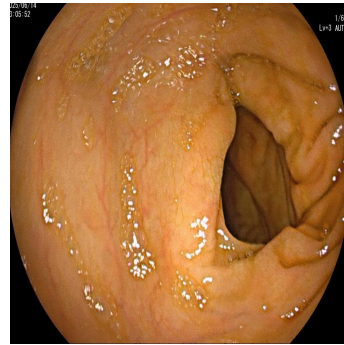

[15] Transverse Colon



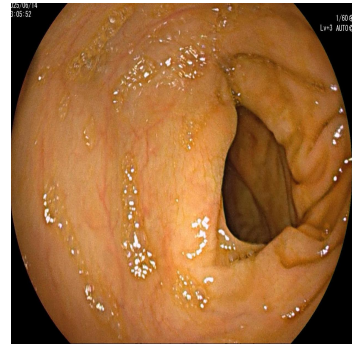

[16]



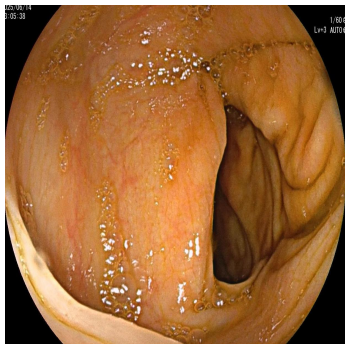

[17] Hepatic flexure



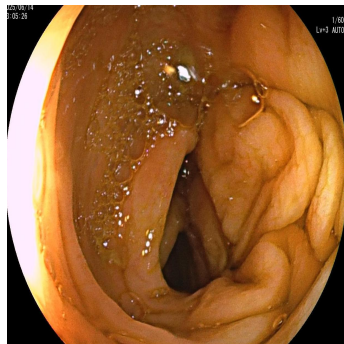

[18]



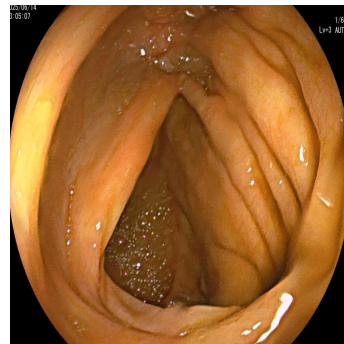

[19] Ascending Colon



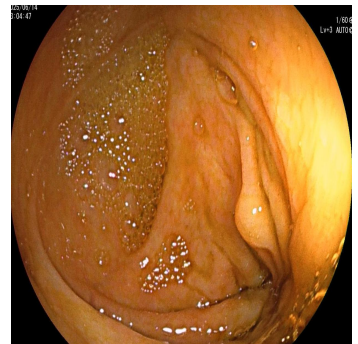

[20]



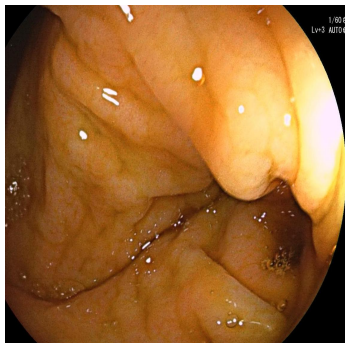

[21]



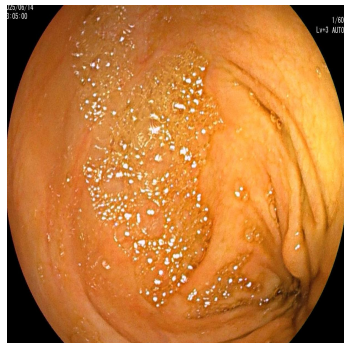

[22] Cecum



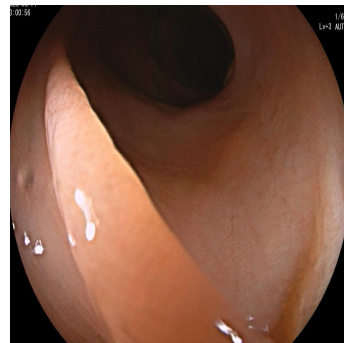

[23]



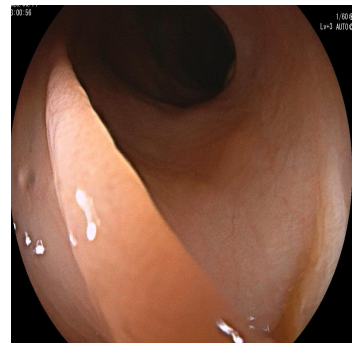

[24]

Signature

Signature

นพ.ปฐมพงษ์ ตั้งจิตธรรม

Reported by EndoCAPTURE



โรงพยาบาลเลย

32/1 ถ.มลิวรรณ หมู่ 1 ตำบล/แขวง กุดป่อง อำเภอ/เขต เมืองเลย จังหวัด
เลย 42000

HN : 0084922

Name : นางสาวเวียน อธิสมงคล

Gender : หญิง

Age : 54 ปี

Operation Date : 14-06-2568 (12:50:00)

โครงการคัดกรองมะเร็งลำไส้ (Colonoscopy Screening)

Screening Report (Colonoscopy)



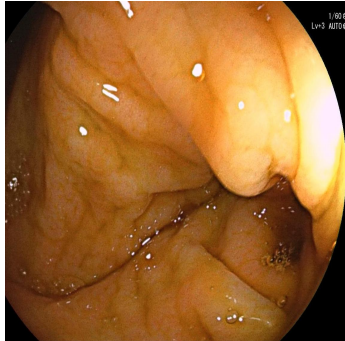

[25]



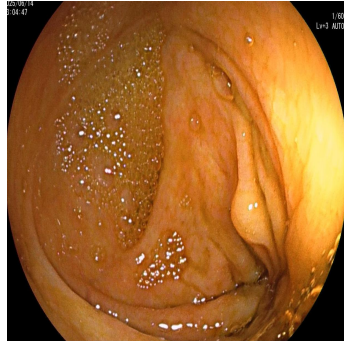

[26]



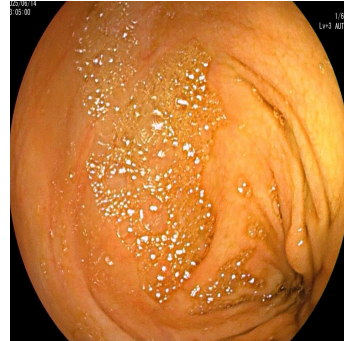

[27]



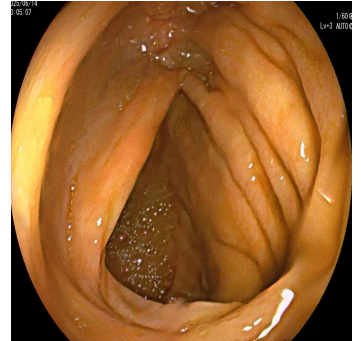

[28]



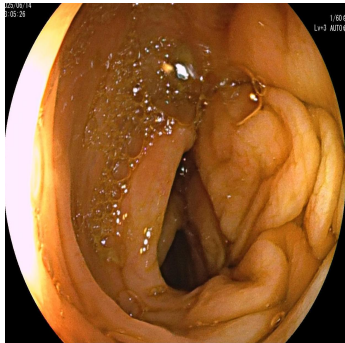

[29]



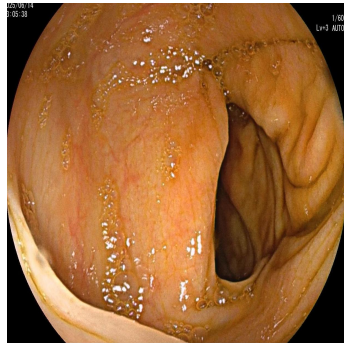

[30]



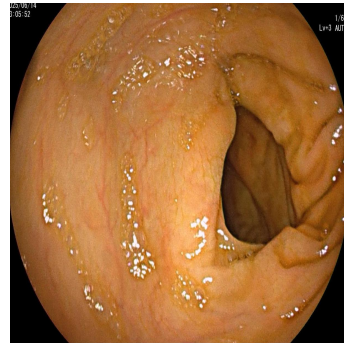

[31]



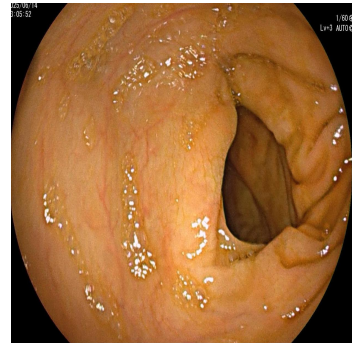

[32]



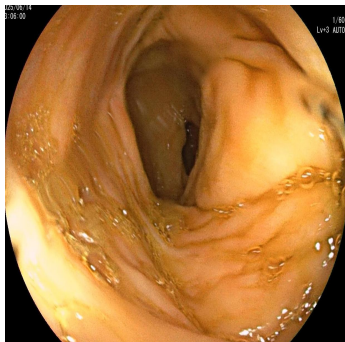

[33]



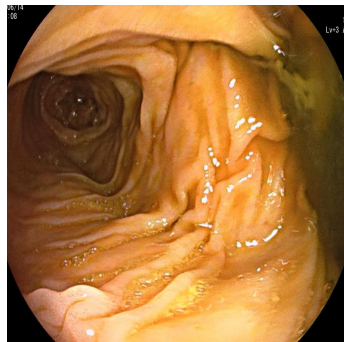

[34]



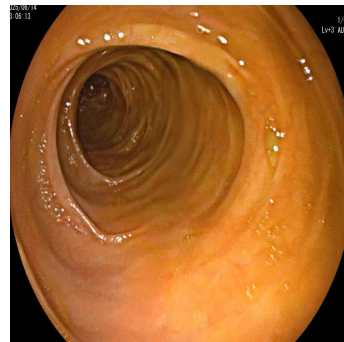

[35]



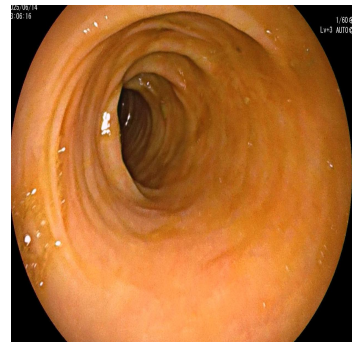

[36]



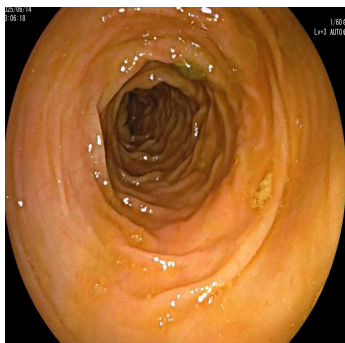

[37]



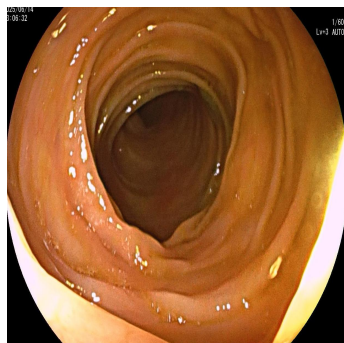

[38]



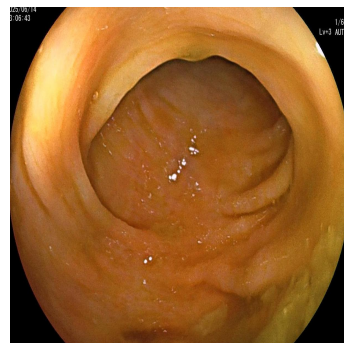

[39]



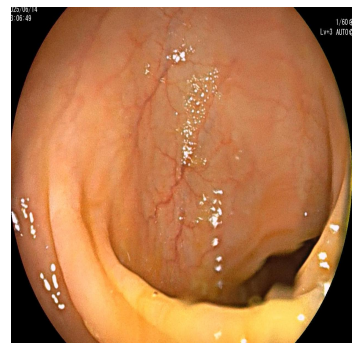

[40]

Signature

Signature

นพ.ปฐมพงษ์ ตั้งจิตธรรม

Reported by EndoCAPTURE



โรงพยาบาลเลย

32/1 ถ.มลิวรรณ หมู่ 1 ตำบล/แขวง กุดป่อง อำเภอ/เขต เมืองเลย จังหวัด
เลย 42000

HN : 0084922

Name : นางสาวเวียน อธิสุขมงคล

Gender : หญิง

Age : 54 ปี

Operation Date : 14-06-2568 (12:50:00)

โครงการคัดกรองมะเร็งลำไส้ (Colonoscopy Screening)

Screening Report (Colonoscopy)



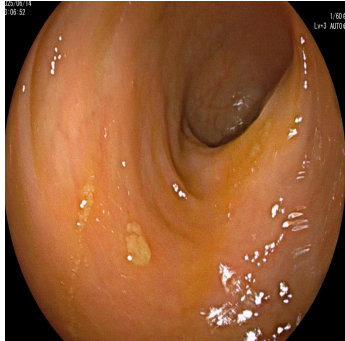

[41]



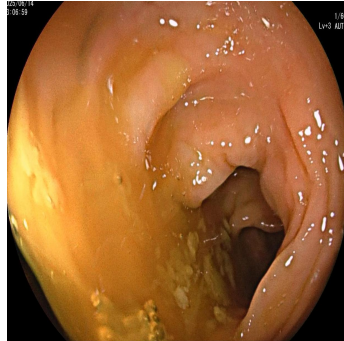

[42]



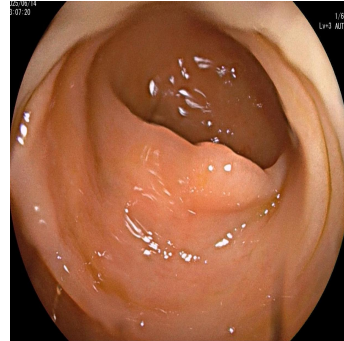

[43]



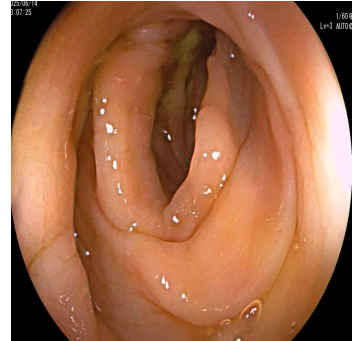

[44]



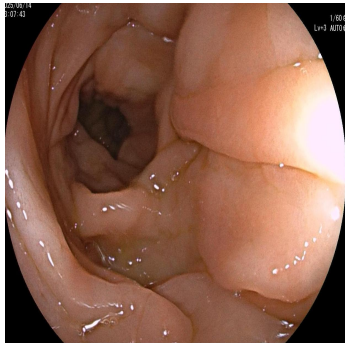

[45]



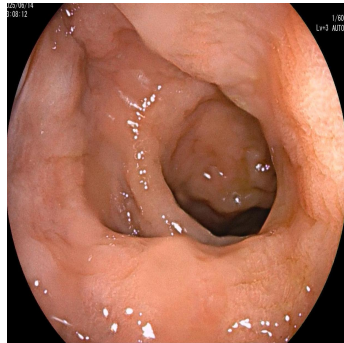

[46]

Signature

นพ.ปฐมพงษ์ ตั้งจิตธรรม

Reported by EndoCAPTURE