



โรงพยาบาลเลย

32/1 ถ.มลิวรรณ หมู่ 1 ตำบล/แขวง กุดป่อง อำเภอ/เขต เมืองเลย จังหวัด
เลย 42000

HN : 0085599

Name : นายบุญส่ง สาสีศรี

Gender : ชาย

Age : 62 ปี

Operation Date : 14-06-2568 (13:47:13)

โครงการคัดกรองมะเร็งลำไส้ (Colonoscopy Screening) Screening Report (Colonoscopy)

ENDOSCOPIST

นพ.กฤตยา อุ้วีเชียส

ASSISTANTS

N/A

ATTENDENT

PATIENT IN: 13:47:13

OPERATION TIME : 13:47:13 - 14:04:57 (17
Minutes)

WITHDRAWAL TIME :

INSERTION TIME :

PLACE :

ENDOSCOPE USED : medica SN 00000 [medica]

BRIEF HISTORY : โครงการคัดกรองมะเร็งลำไส้ใหญ่

INDICATION : Fit Positive

ANESTHESIA : MAC

MEDICATION : N/A

PRE-DIAGNOSTIC : None Pre-Diagnosis

Boston Bowel Prep Score : -

BOWEL PREPARATION : Excellent

TECHNIQUE : None

FINDINGS:

Anal canal:	Normal
Rectum:	Normal
Sigmoid Colon:	Normal
Descending Colon:	Normal
Splenic flexure:	Normal
Transverse Colon:	Polyp
Hepatic flexure:	Normal
Ascending Colon:	Normal
Appendiceal Orifice:	Normal
Cecum:	Normal
Terminal ileum:	Normal

POST-DIAGNOSTIC

K635 Colonic polyp

PROCEDURE

4523 Colonoscopy

Polyectomy with Hot snare

COMPLICATION : None Complication

ESTIMATED BLOOD LOSS : N/A

BLOOD TRANSFUSION : N/A

PLAN : N/A



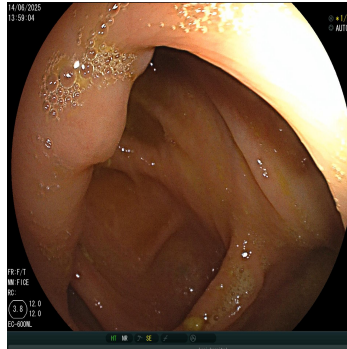

[1]Cecum



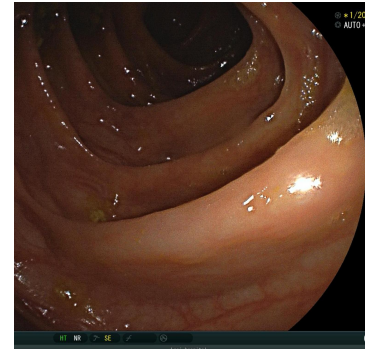

[2]Ascending Colon



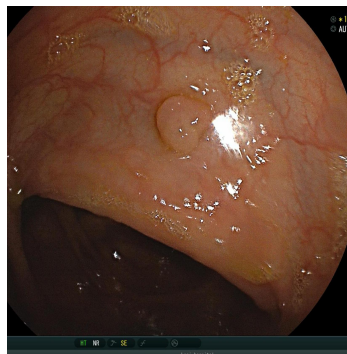

[3]Transverse Colon
Polyp



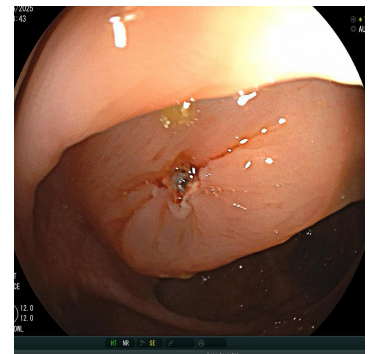

[4]Transverse Colon
S/P polypectomy



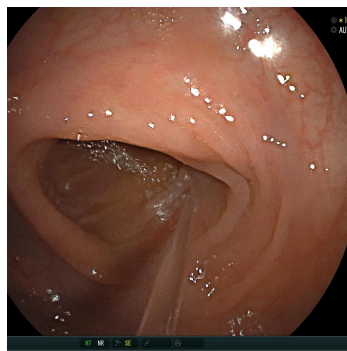

[5]Descending Colon



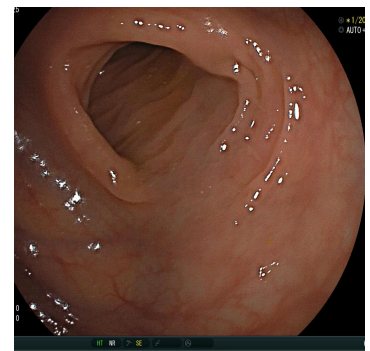

[6]Descending Colon



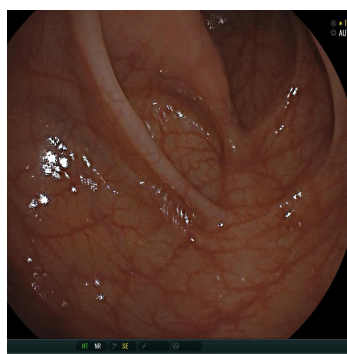

[7]Sigmoid Colon



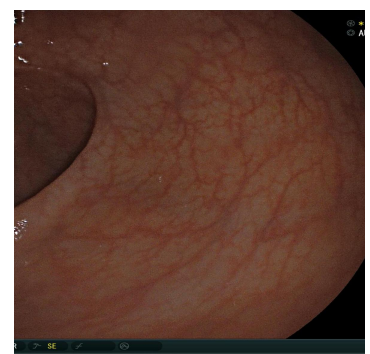

[8]Rectum

Signature _____ นพ.กฤตยา อุ้วีเชียส

Reported by EndoCAPTURE