



โรงพยาบาลเลย

32/1 ถ.มลิวรรณ หมู่ 1 ตำบล/แขวง กุดป่อง อำเภอ/เขต เมืองเลย จังหวัด
เลย 42000

HN : 0117196

Name : นายบุญชู แก้วดวงดี

Gender : ชาย

Age : 61 ปี

Operation Date : 14-06-2568 (10:52:08)

โครงการคัดกรองมะเร็งลำไส้ (Colonoscopy Screening)

Screening Report (Colonoscopy)

ENDOSCOPIST

นพ.นิธิรจน์ กิตติธีระพัฒน์

ASSISTANTS

N/A

ATTENDENT

PATIENT IN: 10:52:08

OPERATION TIME : 10:52:08 - 11:30:41 (38
Minutes)

WITHDRAWAL TIME :

INSERTION TIME :

PLACE : Station02

ENDOSCOPE USED : medica SN 00000 [medica]

BRIEF HISTORY :

INDICATION : Fit Positive

ANESTHESIA : N/A

MEDICATION : N/A

Boston Bowel Prep Score : -

BOWEL PREPARATION : Poor

TECHNIQUE : None

FINDINGS:

Anal canal:

Normal

Rectum:

Normal

Sigmoid Colon:

polyp 3 mm NICE 1 at 30
cm from AV cannot
perform polypectomy due
to angulation

Descending Colon:

Normal

Splenic flexure:

Normal

Transverse Colon:

Normal

Hepatic flexure:

Normal

Ascending Colon:

Normal

Appendiceal Orifice:

Normal

Cecum:

Normal

Terminal ileum:

N/A

POST-DIAGNOSTIC

K635 Colonic polyp

PROCEDURE

4523 Colonoscopy

COMPLICATION : None Complication

ESTIMATED BLOOD LOSS : N/A

BLOOD TRANSFUSION : N/A

PLAN : N/A



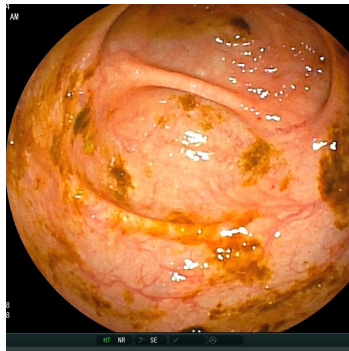

[1]Cecum



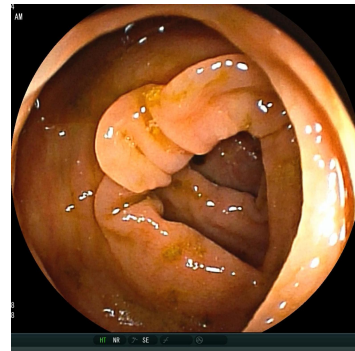

[2]Ascending Colon



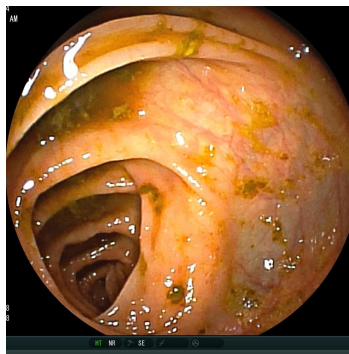

[3]Hepatic flexure



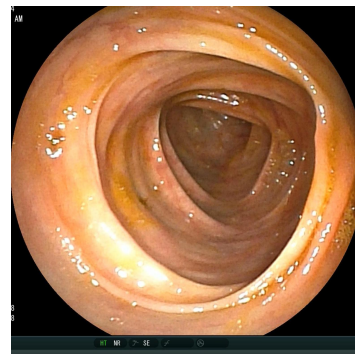

[4]Transverse Colon



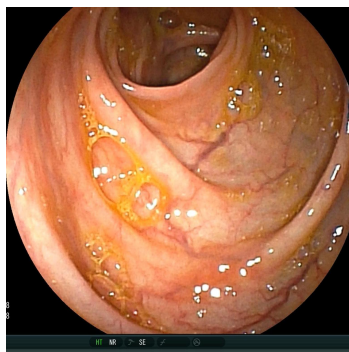

[5]Descending Colon



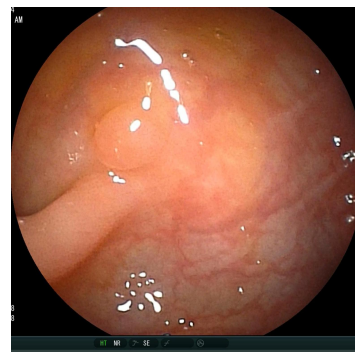

[6]Sigmoid Colon
polyp 3 mm NICE 1



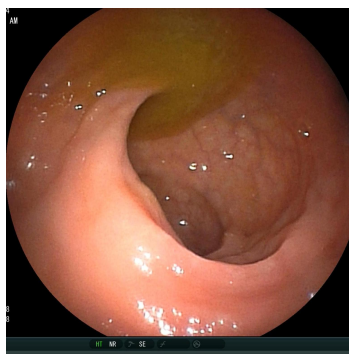

[7]Rectum

Signature _____ นพ.นิธิรจน์ กิตติธีระพัฒน์

Reported by EndoCAPTURE