



โรงพยาบาลเลย

32/1 ถ.มลิวรรณ หมู่ 1 ตำบล/แขวง กุดป่อง อำเภอ/เขต เมืองเลย จังหวัด  
เลย 42000

HN : 0154360

Name : นางพลอยศรี พิมพ์ภรณ์

Gender : หญิง

Age : 53 ปี

Operation Date : 14-06-2568 (10:47:33)

## โครงการคัดกรองมะเร็งลำไส้ (Colonoscopy Screening) Screening Report (Colonoscopy)

### ENDOSCOPIST

นพ.กฤตยา อุ้วะเชีย

### ASSISTANTS

N/A

### ATTENDENT

PATIENT IN: 10:47:33

OPERATION TIME : 10:47:33 - 11:05:17 ( 17  
Minutes )

WITHDRAWAL TIME :

INSERTION TIME :

PLACE :

ENDOSCOPE USED : medica SN 00000 [medica]

BRIEF HISTORY : โครงการคัดกรองมะเร็งลำไส้ใหญ่

INDICATION : Fit Positive

ANESTHESIA : MAC

MEDICATION : N/A

PRE-DIAGNOSTIC : None Pre-Diagnosis

Boston Bowel Prep Score : A (SUCCESS)

BOWEL PREPARATION : Good

TECHNIQUE : None

### FINDINGS:

|                      |        |
|----------------------|--------|
| Anal canal:          | Normal |
| Rectum:              | Normal |
| Sigmoid Colon:       | Normal |
| Descending Colon:    | Normal |
| Splenic flexure:     | Normal |
| Transverse Colon:    | Normal |
| Hepatic flexure:     | Normal |
| Ascending Colon:     | Normal |
| Appendiceal Orifice: | Normal |
| Cecum:               | Normal |
| Terminal ileum:      | N/A    |

### POST-DIAGNOSTIC

Normal Colonoscopy

### PROCEDURE

4523 Colonoscopy

COMPLICATION : No Immediate Complication

ESTIMATED BLOOD LOSS : N/A

BLOOD TRANSFUSION : N/A

PLAN : N/A



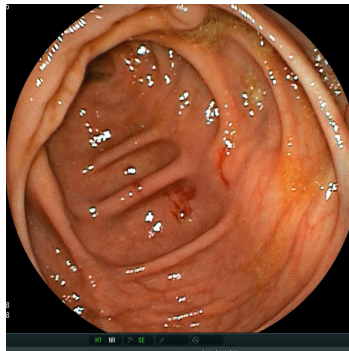

[1]Cecum



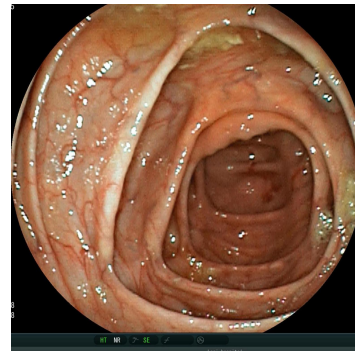

[2]Ascending Colon



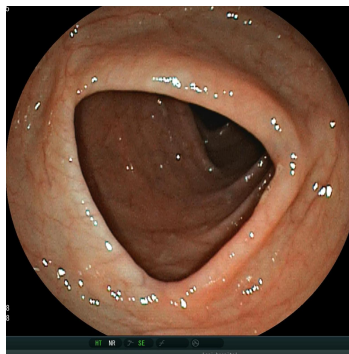

[3]Transverse Colon



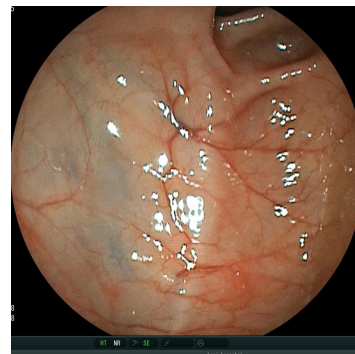

[4]Hepatic flexure



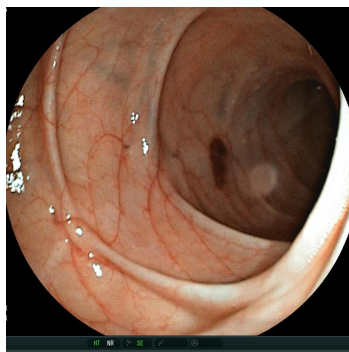

[5]Descending Colon



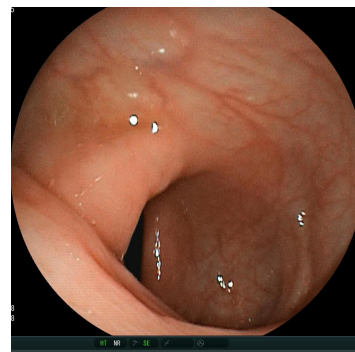

[6]Sigmoid Colon



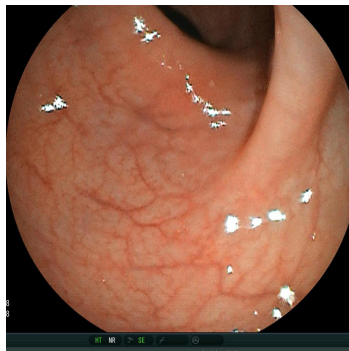

[7]Sigmoid Colon



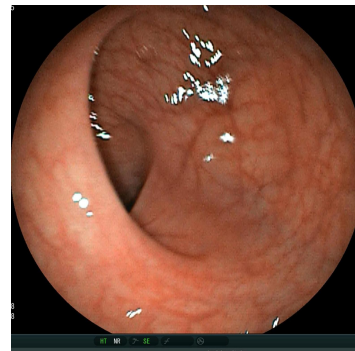

[8]Rectum

Signature

นพ.กฤตยา อุ้วะเชีย

Reported by EndoCAPTURE