



โรงพยาบาลเลย

32/1 ถ.มลิวรรณ หมู่ 1 ตำบล/แขวง กุดป่อง อำเภอ/เขต เมืองเลย จังหวัด
เลย 42000

HN : 0204944

Name : นางลำไย สิริมงคล

Gender : หญิง

Age : 53 ปี

Operation Date : 14-06-2568 (14:09:36)

โครงการคัดกรองมะเร็งลำไส้ (Colonoscopy Screening)
Screening Report (Colonoscopy)

ENDOSCOPIST

นพปฐมพงษ์ ตั้งจิตธรรม

ASSISTANTS

N/A

ATTENDENT

PATIENT IN: 14:09:34

OPERATION TIME : 14:09:36 - 14:25:06 (15
Minutes)

WITHDRAWAL TIME :

INSERTION TIME :

PLACE :

ENDOSCOPE USED : medica SN 00000 [medica]

BRIEF HISTORY :

INDICATION : Fit Positive

ANESTHESIA : N/A

MEDICATION : N/A

Boston Bowel Prep Score : -

BOWEL PREPARATION : Good

TECHNIQUE : None

FINDINGS:

Anal canal:

Normal

Rectum:

Normal

Sigmoid Colon:

Diverticulosis

Descending Colon:

Diverticulosis

Splenic flexure:

Diverticulosis

Transverse Colon:

Diverticulosis

Hepatic flexure:

Diverticulosis

Ascending Colon:

Diverticulosis

Appendiceal Orifice:

Normal

Cecum:

Iatrogenic Contusion

Terminal ileum:

Normal

POST-DIAGNOSTIC

K573 Diverticulitis/Diverticulosis/Diverticulum

PROCEDURE

4523 Colonoscopy

COMPLICATION : None Complication

ESTIMATED BLOOD LOSS : N/A

BLOOD TRANSFUSION : N/A

PLAN : N/A



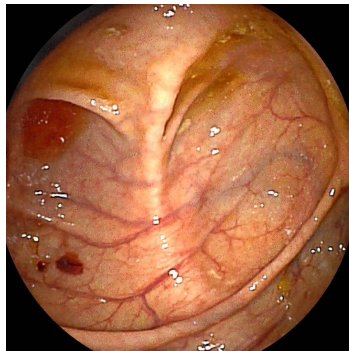

[1]Cecum



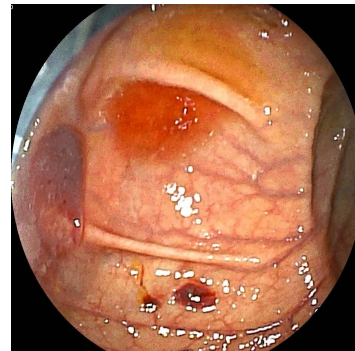

[2]Cecum



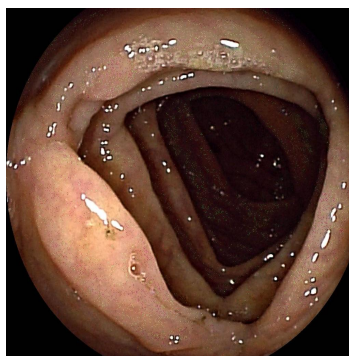

[3]Ascending Colon



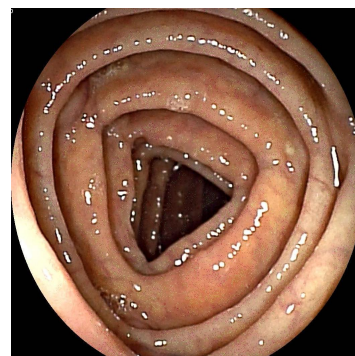

[4]Hepatic flexure



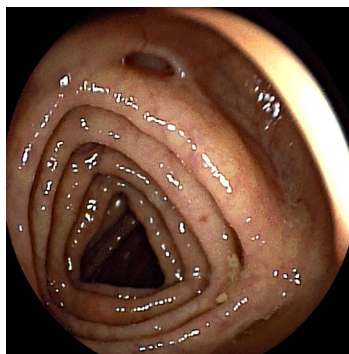

[5]Transverse Colon



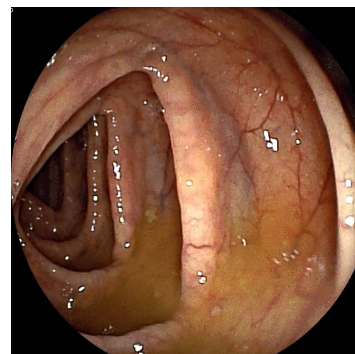

[6]Transverse Colon



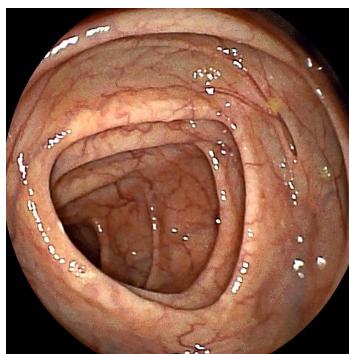

[7]Transverse Colon



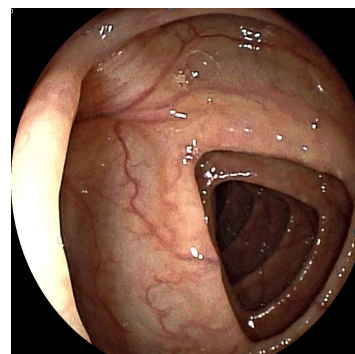

[8]Splenic flexure

Signature _____ นพปฐมพงษ์ ตั้งจิตธรรม

Reported by EndoCAPTURE



โรงพยาบาลเลย

32/1 ถ.มลิวรรณ หมู่ 1 ตำบล/แขวง กุดป่อง อำเภอ/เขต เมืองเลย จังหวัด
เลย 42000

HN : 0204944

Name : นางลำไย สิริมงคล

Gender : หญิง

Age : 53 ปี

Operation Date : 14-06-2568 (14:09:36)

โครงการคัดกรองมะเร็งลำไส้ (Colonoscopy Screening)

Screening Report (Colonoscopy)



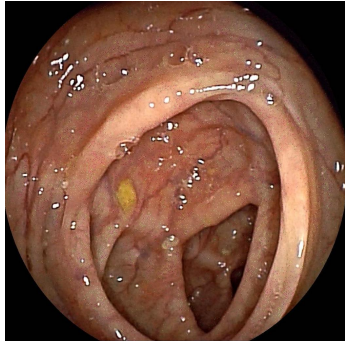

[9] Descending Colon



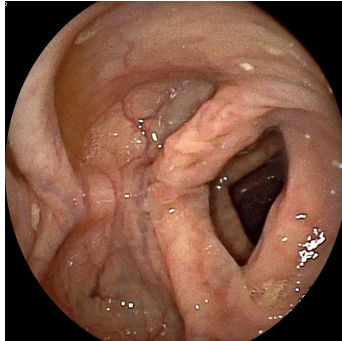

[10] Descending Colon



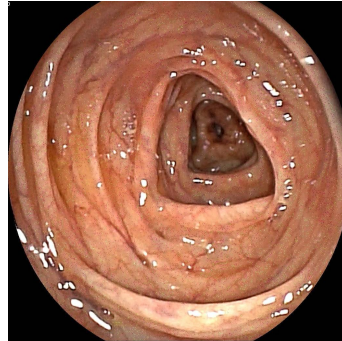

[11] Sigmoid Colon



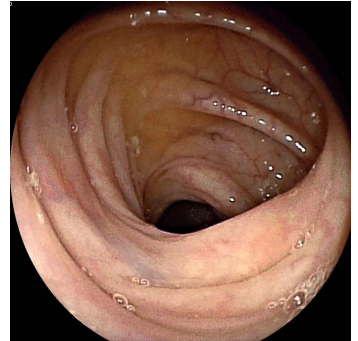

[12] Sigmoid Colon



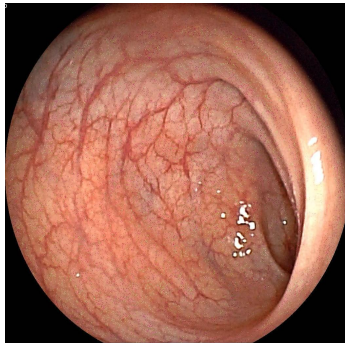

[13] Rectum



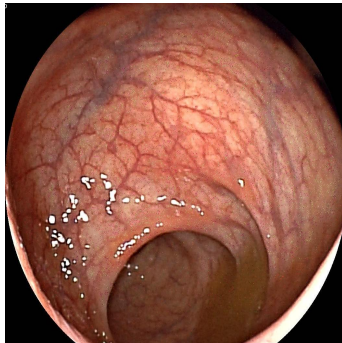

[14] Anal canal

Signature _____ นพปฐมพงษ์ ตั้งจิตธรรม

Reported by EndoCAPTURE