โรงพยาบาลเลย

32/1 ถ.มลิวรรณ หมู่ 1 ตำบล/แขวง กุดป่อง อำเภอ/เขต เมืองเลย จังหวัด เลย 42000

HN : 0204944

Name : นางลำใย สิทธิมงคล

Gender : หญิง

Age : 53 ปี

Operation Date : 14-06-2568 (14:09:36)

โครงการคัดกรองมะเร็งลำไส้ (Colonoscopy Screening)

Screening Report (Colonoscopy)

ENDOSCOPIST
นพปฐมพงษ์ ตั้งจิตธรรม

ASSISTANTS
N/A

ATTENDENT

PATIENT IN: 14:09:34
OPERATION TIME : 14:09:36 - 14:25:06 (15 Minutes)
WITHDRAWAL TIME :
INSERTION TIME :
PLACE :
ENDOSCOPE USED : medica SN 00000 [medica]
BRIEF HISTORY :
INDICATION : Fit Positive
ANESTHESIA : N/A
MEDICATION : N/A
Boston Bowel Prep Score : -
BOWEL PREPARATION : Good
TECHNIQUE : None
FINDINGS:

Anal canal:	Normal
Rectum:	Normal
Sigmoid Colon:	Diverticulosis
Descending Colon:	Diverticulosis
Splenic flexure:	Diverticulosis
Transverse Colon:	Diverticulosis
Hepatic flexure:	Diverticulosis
Ascending Colon:	Diverticulosis
Appendiceal Orifice:	Normal
Cecum:	Iatrogenic Contusion
Terminal ileum:	Normal

POST-DIAGNOSTIC
K573 Diverticulitis/Diverticulosis/Diverticulum
PROCEDURE
4523 Colonoscopy

COMPLICATION : None Complication
ESTIMATED BLOOD LOSS : N/A
BLOOD TRANSFUSION : N/A
PLAN : N/A

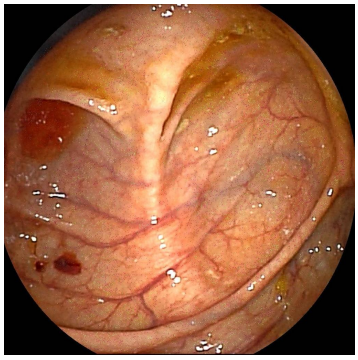
[1]Cecum

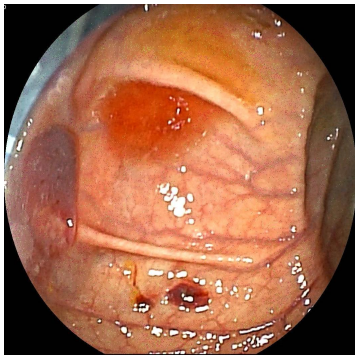
[2]Cecum

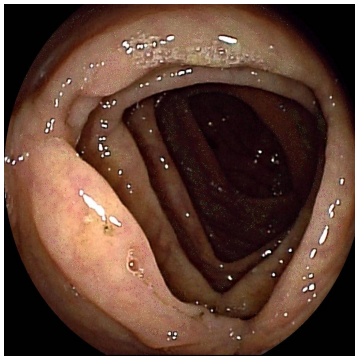
[3]Ascending Colon

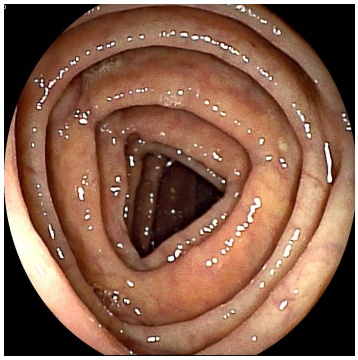
[4]Hepatic flexure

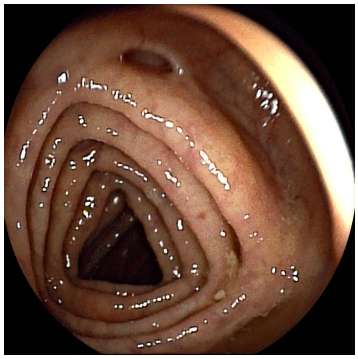
[5]Transverse Colon

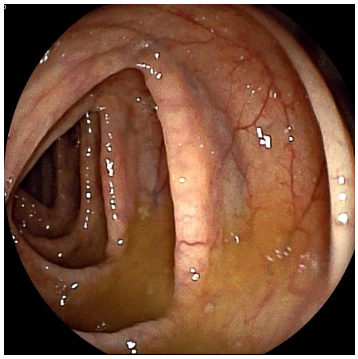
[6]Transverse Colon

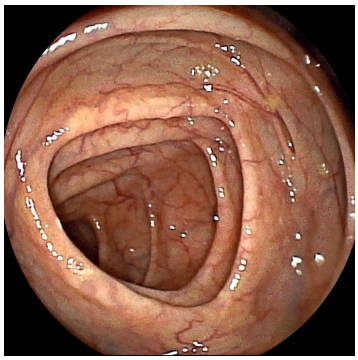
[7]Transverse Colon

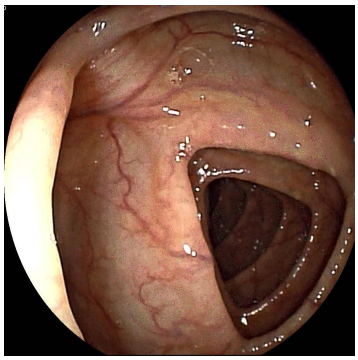
[8]Splenic flexure

Signature นพปฐมพงษ์ ตั้งจิตธรรม **Reported by EndoCAPTURE**

โรงพยาบาลเลย

32/1 ถ.มลิวรรณ หมู่ 1 ตำบล/แขวง กุดป่อง อำเภอ/เขต เมืองเลย จังหวัด เลย 42000

HN : 0204944

Name : นางลำใย สิทธิมงคล
Gender : หญิง
Age : 53 ปี
Operation Date : 14-06-2568 (14:09:36)

โครงการคัดกรองมะเร็งลำไส้ (Colonoscopy Screening)
Screening Report (Colonoscopy)

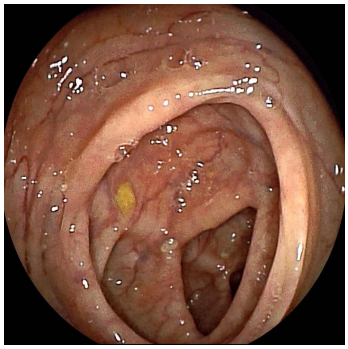

[9] Descending Colon

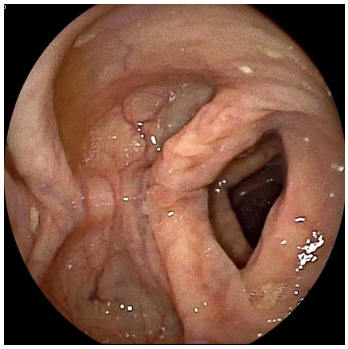

[10] Descending Colon

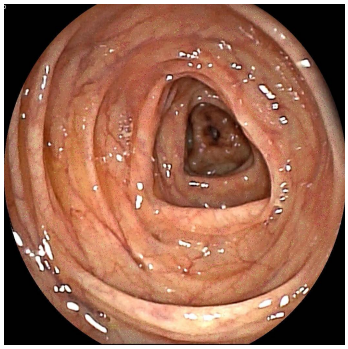

[11] Sigmoid Colon

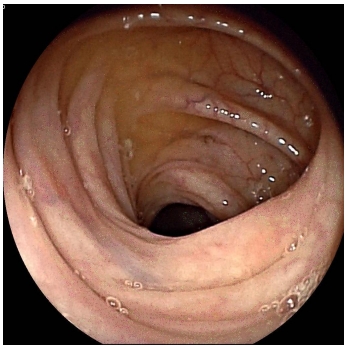

[12] Sigmoid Colon

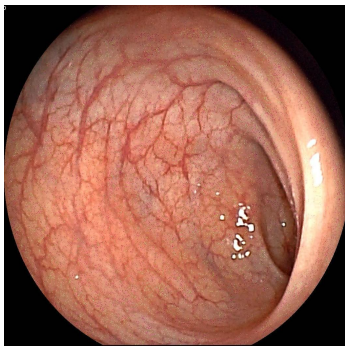

[13] Rectum

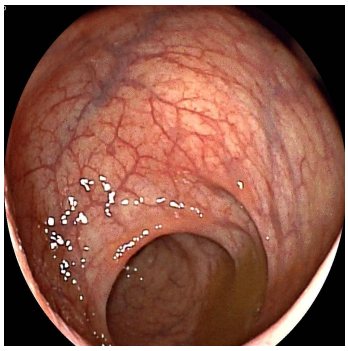

[14] Anal canal

Signature

นพปฐมพงษ์ ตั้งจิตธรรม

Reported by EndoCAPTURE