



โรงพยาบาลเลย

32/1 ถ.มลิวรรณ หมู่ 1 ตำบล/แขวง ภูโปลอง อำเภอ/เขต เมืองเลย จังหวัด
เลย 42000

HN : 0272691

Name : นายหนูกัน บุษ

Gender : ชาย

Age : 69 ปี

Operation Date : 14-06-2568 (09:53:52)

โครงการคัดกรองมะเร็งลำไส้ (Colonoscopy Screening)

Screening Report (Colonoscopy)

ENDOSCOPIST

พ.ญ.สุชาวดี ไตรภักษากุล

ASSISTANTS

N/A

ATTENDENT

PATIENT IN: 09:53:52

OPERATION TIME : 09:53:52 - 10:08:14 (14
Minutes)

WITHDRAWAL TIME :

INSERTION TIME :

PLACE : Station02

ENDOSCOPE USED : medica SN 00000 [medica]

BRIEF HISTORY :

INDICATION :

ANESTHESIA : N/A

MEDICATION : N/A

Boston Bowel Prep Score : -

BOWEL PREPARATION : Good

TECHNIQUE : None

FINDINGS:

Anal canal:

Normal

Rectum:

Normal

Sigmoid Colon:

Normal

Descending Colon:

multiple diverticulosis

Splenic flexure:

multiple diverticulosis

Transverse Colon:

multiple diverticulosis

Hepatic flexure:

multiple diverticulosis

Ascending Colon:

multiple diverticulosis

Appendiceal Orifice:

Normal

Cecum:

Normal

Terminal ileum:

N/A

POST-DIAGNOSTIC

K573 Diverticulitis/Diverticulosis/Diverticulum

PROCEDURE

None Other Procedure

COMPLICATION : No Immediate Complication

ESTIMATED BLOOD LOSS : N/A

BLOOD TRANSFUSION : N/A

PLAN : N/A



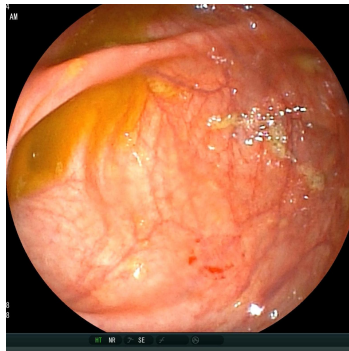

[1]Cecum



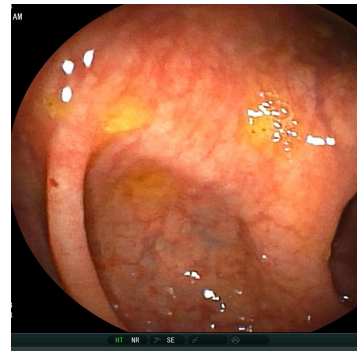

[2]Cecum



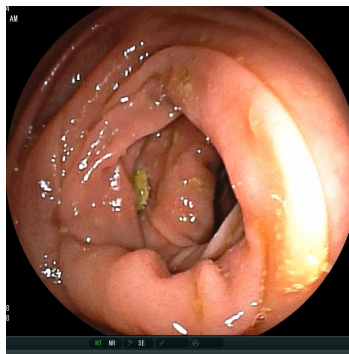

[3]Ascending Colon



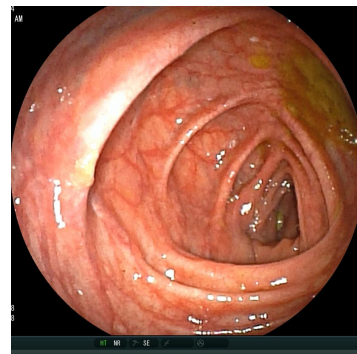

[4]Transverse Colon



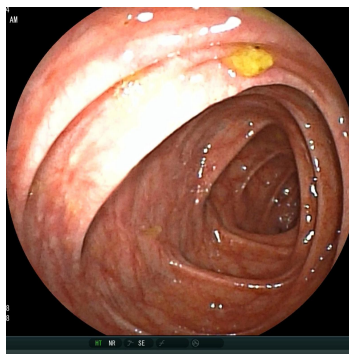

[5]Transverse Colon



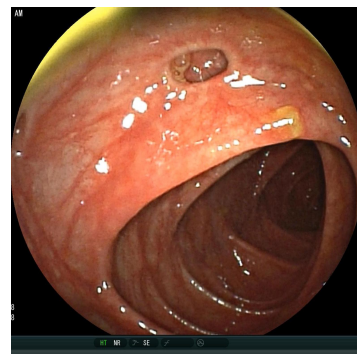

[6]Transverse Colon



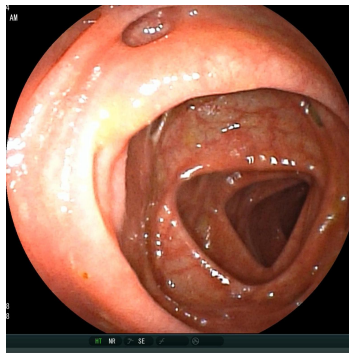

[7]Transverse Colon



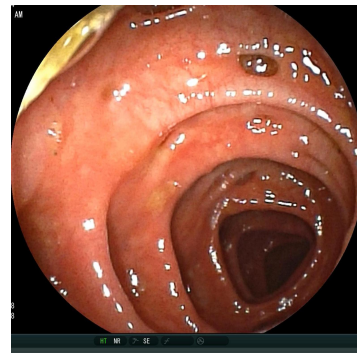

[8]Transverse Colon

Signature

พ.ญ.สุชาวดี ไตรภักษากุล

Reported by EndoCAPTURE



โรงพยาบาลเลย

32/1 ถ.มลิวรรณ หมู่ 1 ตำบล/แขวง กุดป่อง อำเภอ/เขต เมืองเลย จังหวัด
เลย 42000

HN : 0272691

Name : นายหนูกัน บุษ

Gender : ชาย

Age : 69 ปี

Operation Date : 14-06-2568 (09:53:52)

โครงการคัดกรองมะเร็งลำไส้ (Colonoscopy Screening)

Screening Report (Colonoscopy)



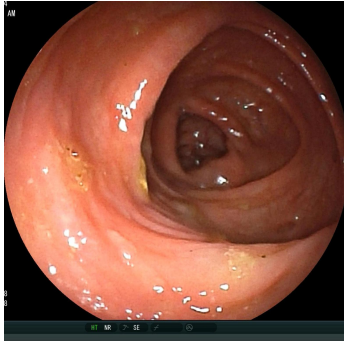

[9] Transverse Colon



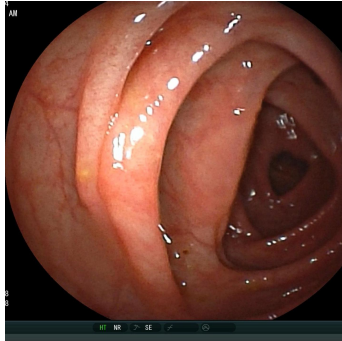

[10] Transverse Colon



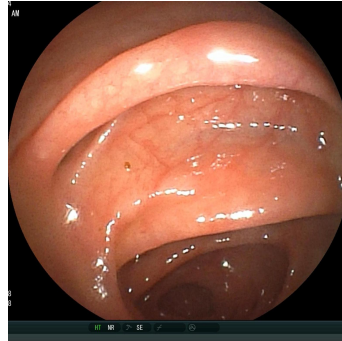

[11] Descending Colon



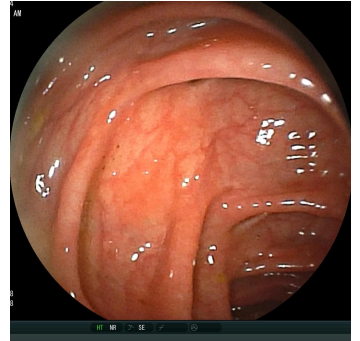

[12] Descending Colon



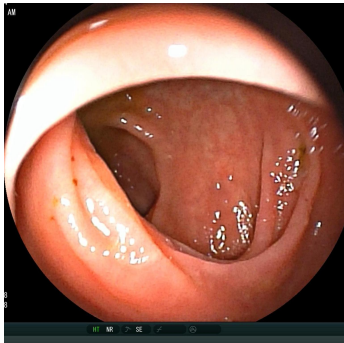

[13] Descending Colon



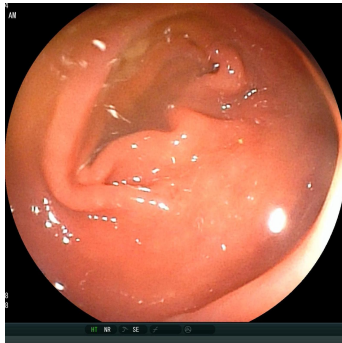

[14] Sigmoid Colon



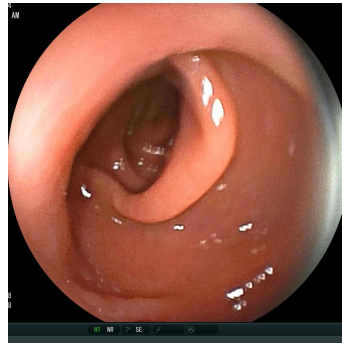

[15] Sigmoid Colon



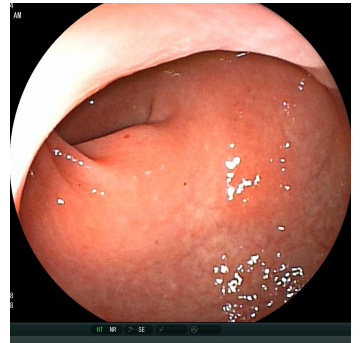

[16] Rectum



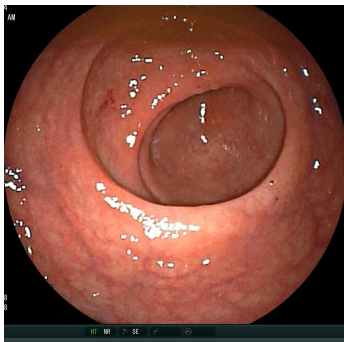

[17] Rectum

Signature

พ.ญ.สุชาวดี ไตรภักษกุล

Reported by EndoCAPTURE