โรงพยาบาลเลย

32/1 ถ.มลิวรรณ หมู่ 1 ตำบล/แขวง กุดป่อง อำเภอ/เขต เมืองเลย จังหวัด เลย 42000

HN : 0333922

Name : นางสมร สาระแสน
Gender : หญิง
Age : 69 ปี
Operation Date : 14-06-2568 (12:24:58)

โครงการคัดกรองมะเร็งลำไส้ (Colonoscopy Screening)
Screening Report (Colonoscopy)

ENDOSCOPIST
นพ.สามารถ ภูวไพรศิริศาล

ASSISTANTS
วนิดา สุติยะวัน กัญญารัตน์ เกตุกลม

ATTENDENT

PATIENT IN: 12:24:58
OPERATION TIME : 12:24:58 - 12:45:47 (20 Minutes)
WITHDRAWAL TIME :
INSERTION TIME :
PLACE :
ENDOSCOPE USED :
BRIEF HISTORY : CRC screening
INDICATION : CRC screening
ANESTHESIA : IV sedation
MEDICATION : Fentanyl 50 mcg.
PRE-DIAGNOSTIC : CRC screening
Boston Bowel Prep Score : -
BOWEL PREPARATION : Good
TECHNIQUE : None
FINDINGS:

Anal canal:	Normal
Rectum:	Normal
Sigmoid Colon:	sessile polyp 0.3 cm NICE II at 30 cm from AV--> CSP
Descending Colon:	Normal
Splenic flexure:	Normal
Transverse Colon:	sessile polyp 0.3 cm NICE II at 60 cm from AV--> CSP
Hepatic flexure:	Normal
Ascending Colon:	Normal
Appendiceal Orifice:	Normal
Cecum:	Normal
Terminal ileum:	Normal

POST-DIAGNOSTIC
K635 Colonic polyp
PROCEDURE
Polypectomy with Cold snare
SPECIMEN : polyp at T-colon and S-Colon 2 Bottle
COMPLICATION : No Immediate Complication
ESTIMATED BLOOD LOSS : N/A
BLOOD TRANSFUSION : N/A
PLAN : N/A

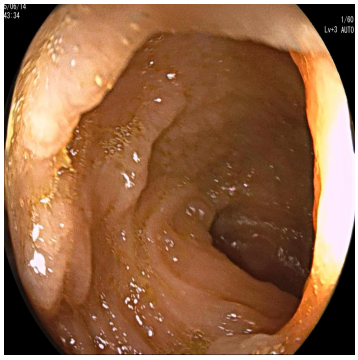
[1]

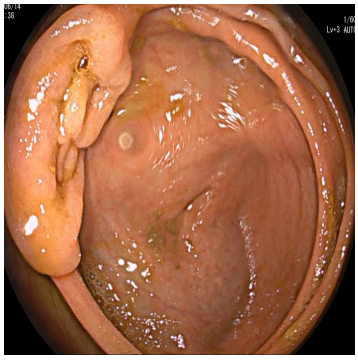
[2]

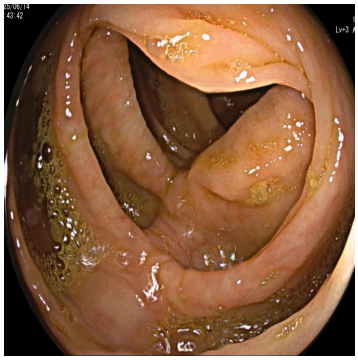
[3]

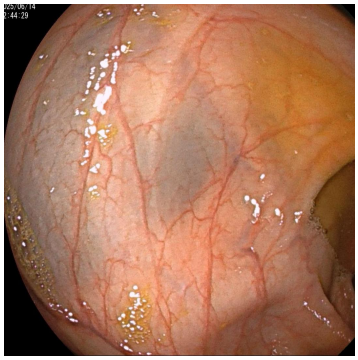
[4]

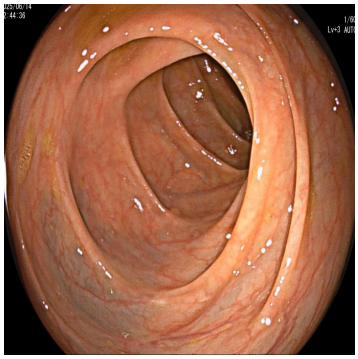
[5]

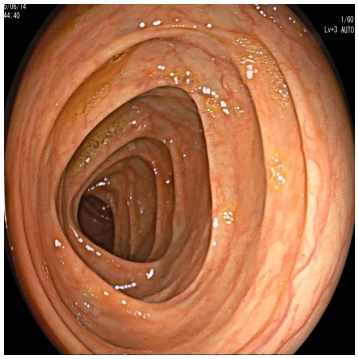
[6]

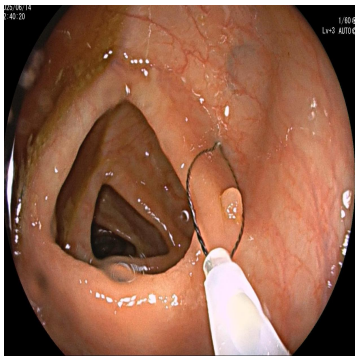
[7]

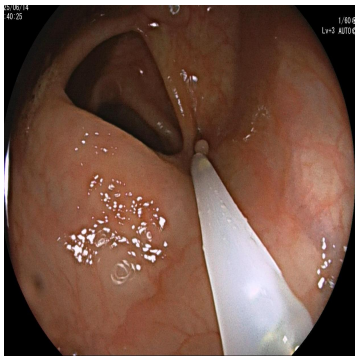
[8]

Signature นพ.สามารถ ภูวไพรศิริศาล **Reported by EndoCAPTURE**

โรงพยาบาลเลย

32/1 ถ.มลิวรรณ หมู่ 1 ตำบล/แขวง กุดป่อง อำเภอ/เขต เมืองเลย จังหวัด เลย 42000

HN : 0333922

Name : นางสมร สาระแสน
Gender : หญิง
Age : 69 ปี
Operation Date : 14-06-2568 (12:24:58)

โครงการคัดกรองมะเร็งลำไส้ (Colonoscopy Screening)
Screening Report (Colonoscopy)

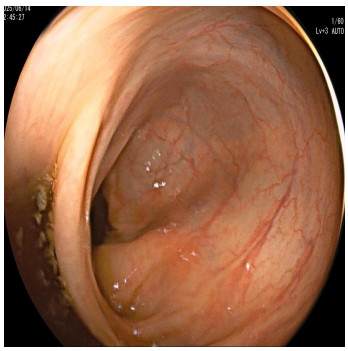
[9]

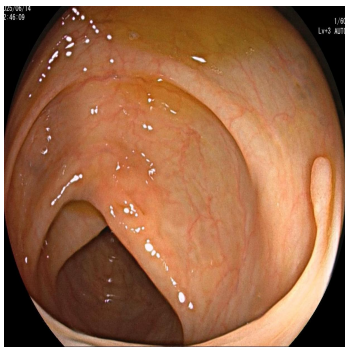
[10]

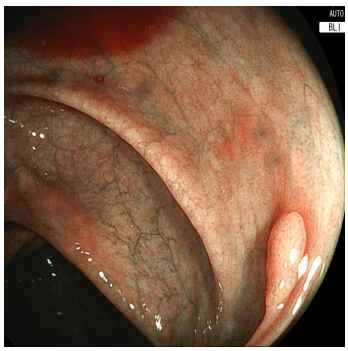
[11]

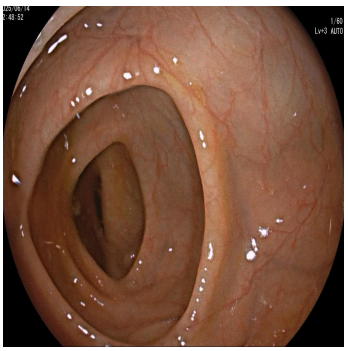
[12]

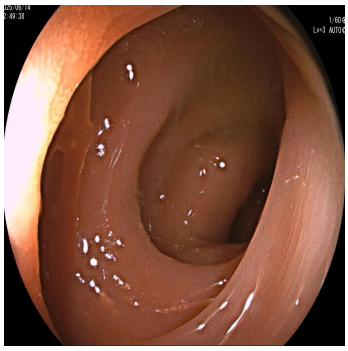
[13]

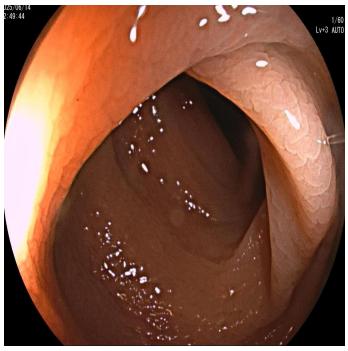
[14]

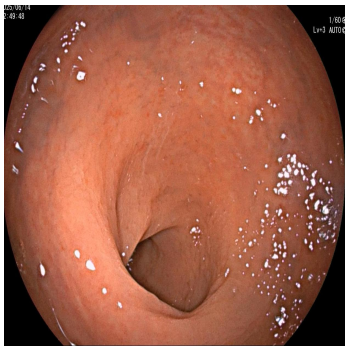
[15]

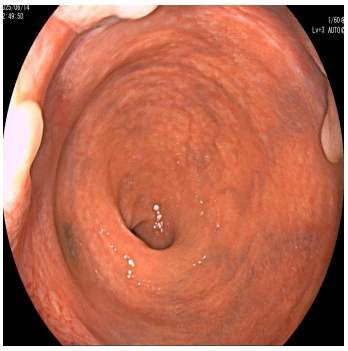
[16]

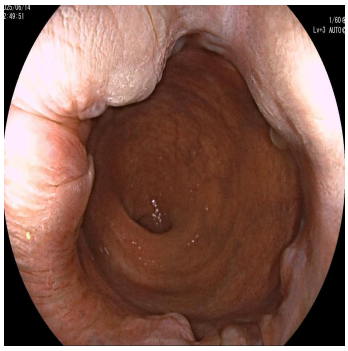
[17]

Signature

นพ.สามารถ ภูวไพรศิริศาล

Reported by EndoCAPTURE