



โรงพยาบาลเลย

32/1 ถ.มลิวรรณ หมู่ 1 ตำบล/แขวง กุดป่อง อำเภอ/เขต เมืองเลย จังหวัด  
เลย 42000

HN : 0333922

Name : นางสาว สารแสน

Gender : หญิง

Age : 69 ปี

Operation Date : 14-06-2568 (12:24:58)

## โครงการคัดกรองมะเร็งลำไส้ (Colonoscopy Screening) Screening Report (Colonoscopy)

### ENDOSCOPIST

นพ.สามารถ ภูพรศิริศา

### ASSISTANTS

วนิดา สุติยะวัน ภัณฑารัตน์ เกตุกลม

### ATTENDENT

PATIENT IN: 12:24:58

OPERATION TIME : 12:24:58 - 12:45:47 ( 20  
Minutes )

WITHDRAWAL TIME :

INSERTION TIME :

PLACE :

ENDOSCOPE USED :

BRIEF HISTORY : CRC screening

INDICATION : CRC screening

ANESTHESIA : IV sedation

MEDICATION : Fentanyl 50 mcg.

PRE-DIAGNOSTIC : CRC screening

Boston Bowel Prep Score : -

BOWEL PREPARATION : Good

TECHNIQUE : None

### FINDINGS:

|                      |                                                         |
|----------------------|---------------------------------------------------------|
| Anal canal:          | Normal                                                  |
| Rectum:              | Normal                                                  |
| Sigmoid Colon:       | sessile polyp 0.3 cm NICE<br>II at 30 cm from AV--> CSP |
| Descending Colon:    | Normal                                                  |
| Splenic flexure:     | Normal                                                  |
| Transverse Colon:    | sessile polyp 0.3 cm NICE<br>II at 60 cm from AV--> CSP |
| Hepatic flexure:     | Normal                                                  |
| Ascending Colon:     | Normal                                                  |
| Appendiceal Orifice: | Normal                                                  |
| Cecum:               | Normal                                                  |
| Terminal ileum:      | Normal                                                  |

### POST-DIAGNOSTIC

K635 Colonic polyp

### PROCEDURE

Polypectomy with Cold snare

SPECIMEN : polyp at T-colon and S-Colon 2 Bottle

COMPLICATION : No Immediate Complication

ESTIMATED BLOOD LOSS : N/A

BLOOD TRANSFUSION : N/A

PLAN : N/A



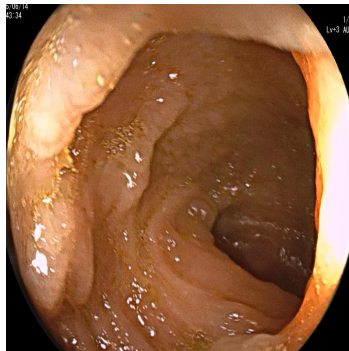

[1]



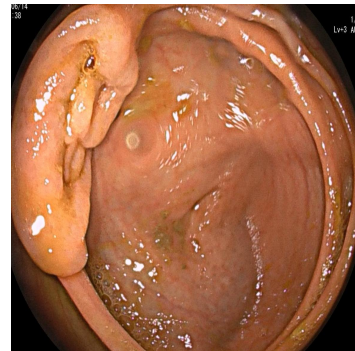

[2]



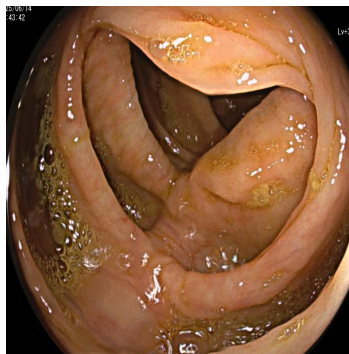

[3]



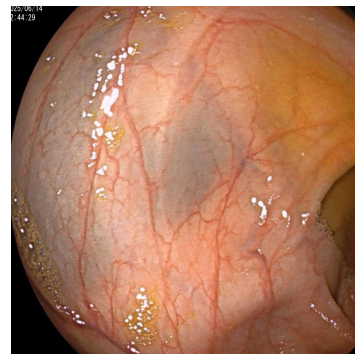

[4]



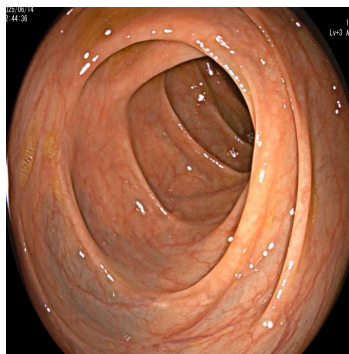

[5]



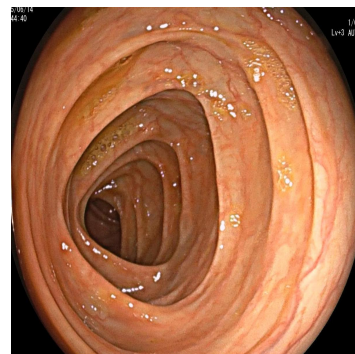

[6]



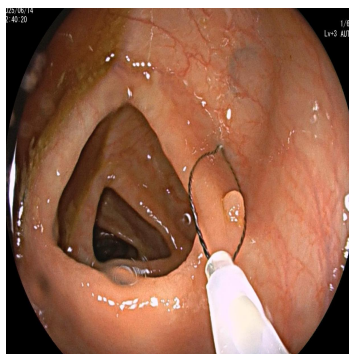

[7]



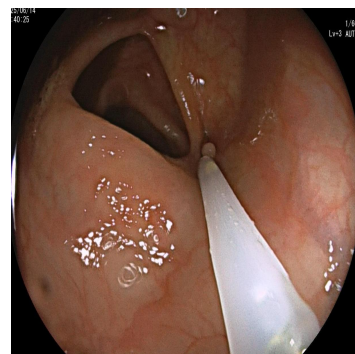

[8]

Signature

นพ.สามารถ ภูพรศิริศา

Reported by EndoCAPTURE



โรงพยาบาลเลย

32/1 ถ.มลิวรรณ หมู่ 1 ตำบล/แขวง กุดป่อง อำเภอ/เขต เมืองเลย จังหวัด  
เลย 42000

HN : 0333922

Name : นางสมร สารแสน

Gender : หญิง

Age : 69 ปี

Operation Date : 14-06-2568 (12:24:58)

## โครงการคัดกรองมะเร็งลำไส้ (Colonoscopy Screening)

### Screening Report (Colonoscopy)



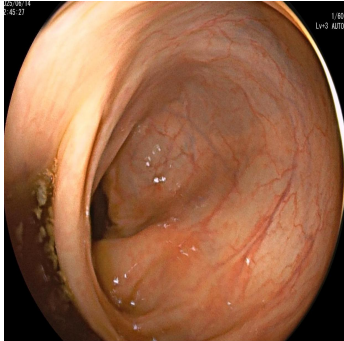

[9]



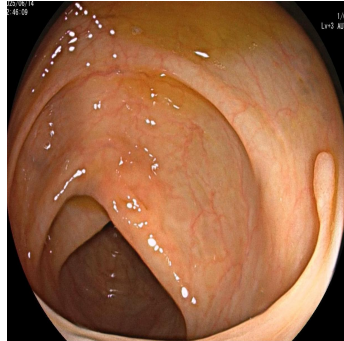

[10]



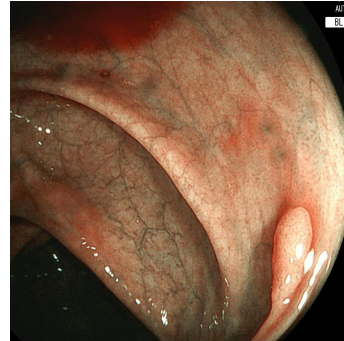

[11]



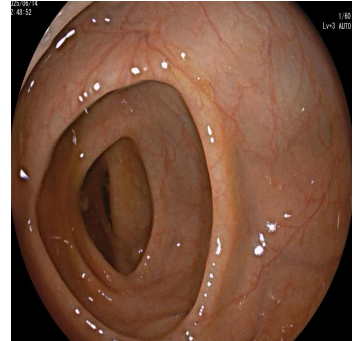

[12]



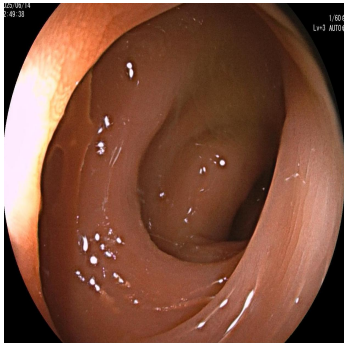

[13]



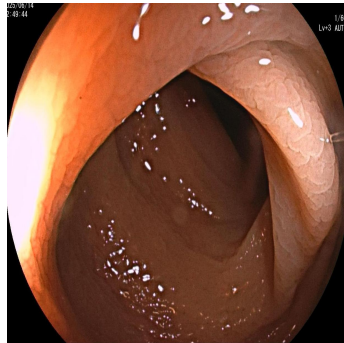

[14]



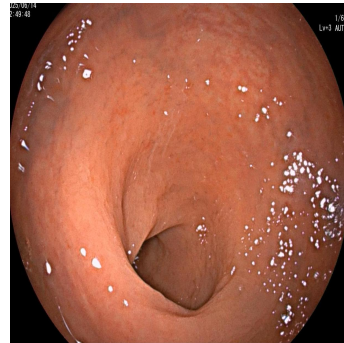

[15]



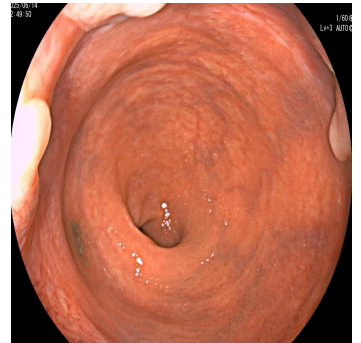

[16]



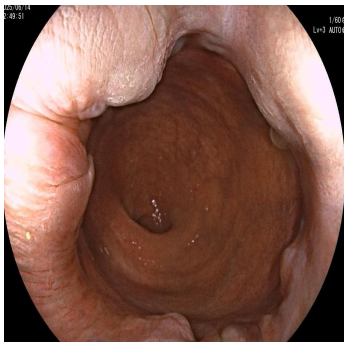

[17]

Signature

*Sam Samratt*

นพ.สามารถ ภูวไพริศริศา

Reported by EndoCAPTURE