



โรงพยาบาลเลย

32/1 ถ.มลิวรรณ หมู่ 1 ตำบล/แขวง กุดป่อง อำเภอ/เขต เมืองเลย จังหวัด
เลย 42000

HN : 0334430

Name : นางทองไผ่ กวาน

Gender : หญิง

Age : 63 ปี

Operation Date : 14-06-2568 (12:17:37)

โครงการคัดกรองมะเร็งลำไส้ (Colonoscopy Screening)
Screening Report (Colonoscopy)

ENDOSCOPIST

พว.นิธิรุจน์ กิตติธีระพัฒน์

ASSISTANTS

N/A

ATTENDENT

PATIENT IN: 12:17:37

OPERATION TIME : 12:17:37 - 12:34:38 (17
Minutes)

WITHDRAWAL TIME :

INSERTION TIME :

PLACE : Station02

ENDOSCOPE USED : medica SN 00000 [medica]

BRIEF HISTORY :

INDICATION :

ANESTHESIA : N/A

MEDICATION : N/A

Boston Bowel Prep Score : -

BOWEL PREPARATION : Good

TECHNIQUE : None

FINDINGS:

Anal canal:

Normal

Rectum:

Normal

Sigmoid Colon:

sessile polyp size ~ 2 cm
at 20 cm from AV

Descending Colon:

Normal

Splenic flexure:

Normal

Transverse Colon:

polyp 1 cm s/p hot snare
polypectomy + hemoclip
x 1

Hepatic flexure:

Normal

Ascending Colon:

Normal

Appendiceal Orifice:

Normal

Cecum:

Normal

Terminal ileum:

Normal

POST-DIAGNOSTIC

K635 Colonic polyp

PROCEDURE

4542 Polypectomy

Hemoclip 1 pcs.

SPECIMEN : transverse colonic polyp 1 Bottle

COMPLICATION : None Complication

ESTIMATED BLOOD LOSS : N/A

BLOOD TRANSFUSION : N/A

PLAN : plan ESD lesion at 20 cm from AV



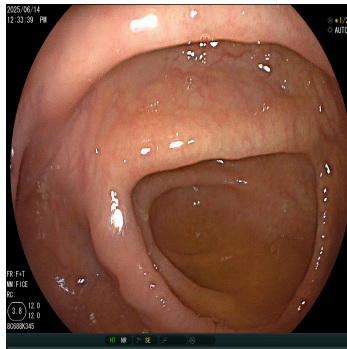

[1]Cecum



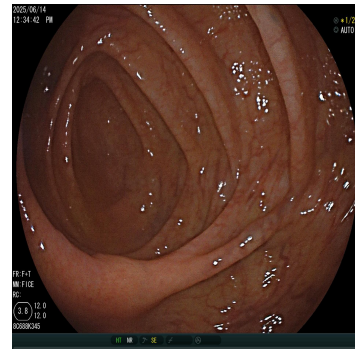

[2]Ascending Colon



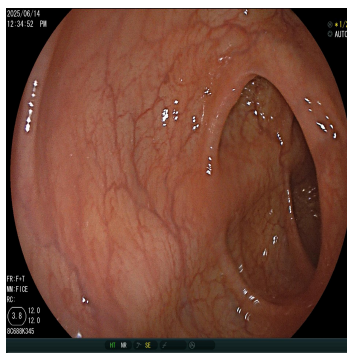

[3]Hepatic flexure



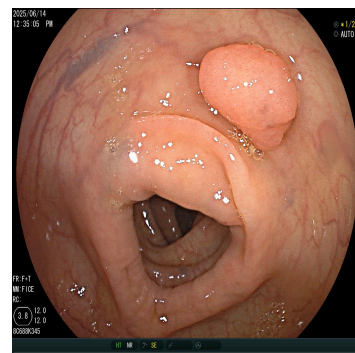

[4]Transverse Colon



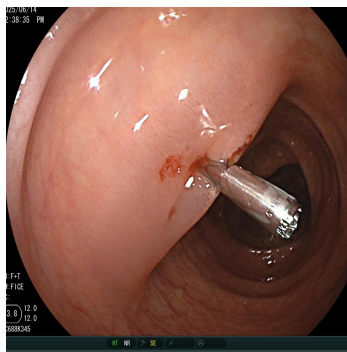

[5]Transverse Colon



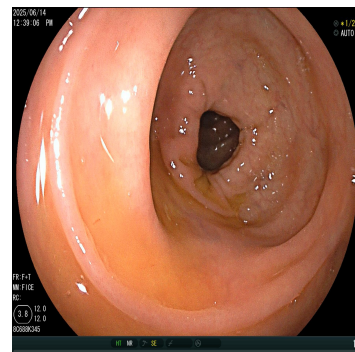

[6]Descending Colon



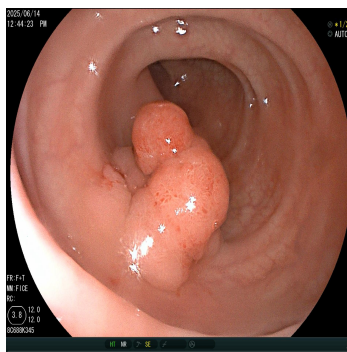

[7]Sigmoid Colon



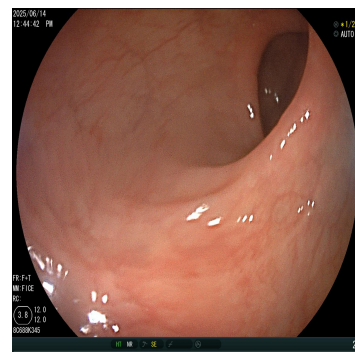

[8]Rectum

Signature _____ พว.นิธิรุจน์ กิตติธีระพัฒน์

Reported by EndoCAPTURE