



โรงพยาบาลเลย

32/1 ถ.มลิวรรณ หมู่ 1 ตำบล/แขวง กุดป่อง อำเภอ/เขต เมืองเลย จังหวัด  
เลย 42000

HN : 0412642

Name : นายวิฑูร หงษา

Gender : ชาย

Age : 63 ปี

Operation Date : 14-06-2568 (09:27:40)

## โครงการคัดกรองมะเร็งลำไส้ (Colonoscopy Screening)

### Screening Report (Colonoscopy)

#### ENDOSCOPIST

นพ.นภาพงษ์ ประดับสุข

#### ASSISTANTS

N/A

#### ATTENDENT

PATIENT IN: 09:27:37

OPERATION TIME : 09:27:40 - 09:50:19 ( 22  
Minutes )

WITHDRAWAL TIME :

INSERTION TIME :

PLACE :

ENDOSCOPE USED : medica SN 00000 [medica]

BRIEF HISTORY : FIT test +ve

INDICATION : Fit Positive

ANESTHESIA : N/A

MEDICATION : N/A

PRE-DIAGNOSTIC :

Boston Bowel Prep Score : -

BOWEL PREPARATION : None

TECHNIQUE : None

#### FINDINGS:

|                      |                    |
|----------------------|--------------------|
| Anal canal:          | Normal             |
| Rectum:              | Normal             |
| Sigmoid Colon:       | Normal             |
| Descending Colon:    | Normal             |
| Splenic flexure:     | colonic polyp 1 cm |
| Transverse Colon:    | Normal             |
| Hepatic flexure:     | Normal             |
| Ascending Colon:     | Normal             |
| Appendiceal Orifice: | Normal             |
| Cecum:               | Normal             |
| Terminal ileum:      | Normal             |

#### POST-DIAGNOSTIC

K635 Colonic polyp

#### PROCEDURE

4523 Colonoscopy

4542 Polypectomy

Hemoclip 1 pcs.

COMPLICATION : None Complication

ESTIMATED BLOOD LOSS : N/A

BLOOD TRANSFUSION : N/A

PLAN : N/A



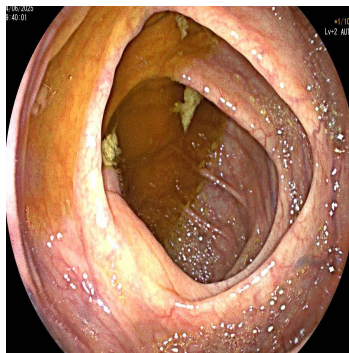

[1]



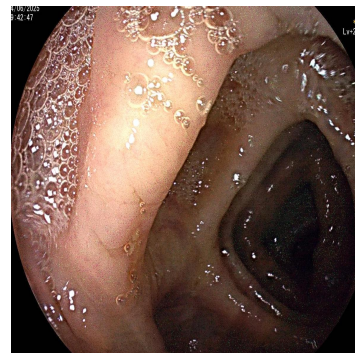

[2]



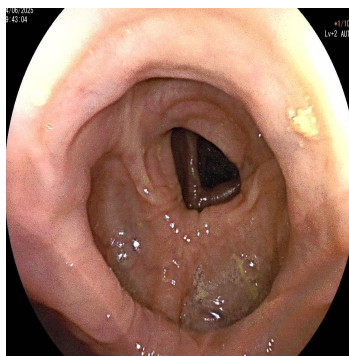

[3]



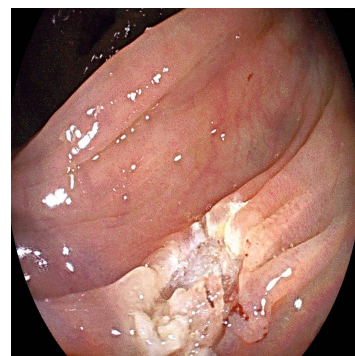

[4]



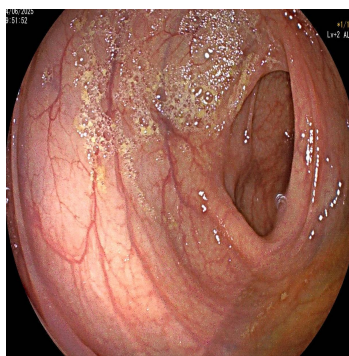

[5]



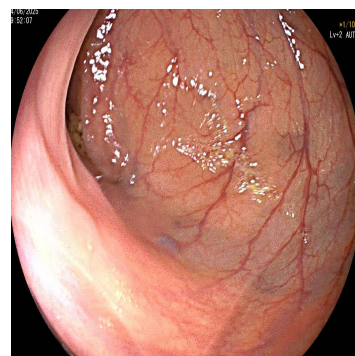

[6]



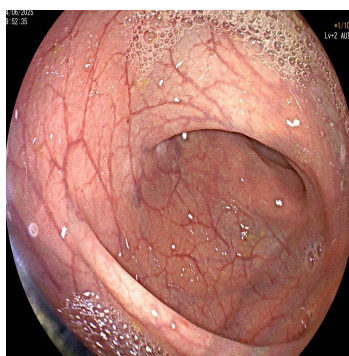

[7]



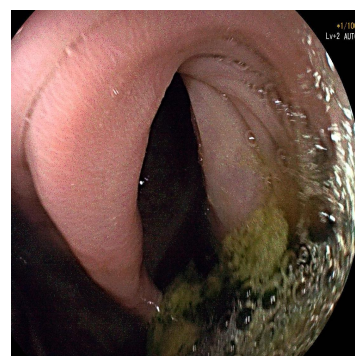

[8]

Signature

นพ.นภาพงษ์ ประดับสุข

Reported by EndoCAPTURE