



โรงพยาบาลเลย

32/1 ถ.มลิวรรณ หมู่ 1 ตำบล/แขวง กุดป่อง อำเภอ/เขต เมืองเลย จังหวัด
เลย 42000

HN : 0633987

Name : นางวานี โชโสภา

Gender : หญิง

Age : 61 ปี

Operation Date : 14-06-2568 (12:21:38)

โครงการคัดกรองมะเร็งลำไส้ (Colonoscopy Screening)

Screening Report (Colonoscopy)

ENDOSCOPIST

พ.ญ.สุชาวดี ไตรภักษาสกุล

ASSISTANTS

N/A

ATTENDENT

PATIENT IN: 12:21:38

OPERATION TIME : 12:21:38 - 12:37:33 (15
Minutes)

WITHDRAWAL TIME :

INSERTION TIME :

PLACE :

ENDOSCOPE USED : medica SN 00000 [medica]

BRIEF HISTORY :

INDICATION :

ANESTHESIA : N/A

MEDICATION : N/A

Boston Bowel Prep Score : -

BOWEL PREPARATION : Good

TECHNIQUE : None

FINDINGS:

Anal canal:

Normal

Rectum:

Normal

Sigmoid Colon:

Normal

Descending Colon:

Normal

Splenic flexure:

Normal

Transverse Colon:

Normal

Hepatic flexure:

Normal

Ascending Colon:

Normal

Appendiceal Orifice:

Normal

Cecum:

Normal

Terminal ileum:

N/A

POST-DIAGNOSTIC

Normal Colonoscopy

PROCEDURE

4523 Colonoscopy

COMPLICATION : No Immediate Complication

ESTIMATED BLOOD LOSS : N/A

BLOOD TRANSFUSION : N/A

PLAN : N/A



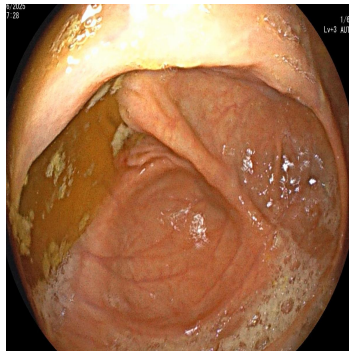

[1]Cecum



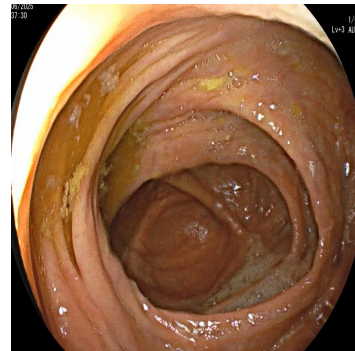

[2]Cecum



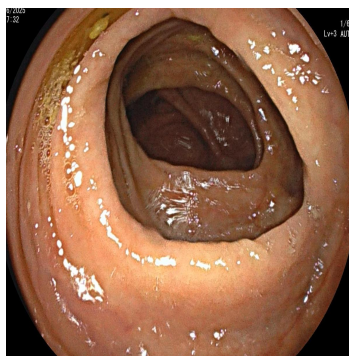

[3]Ascending Colon



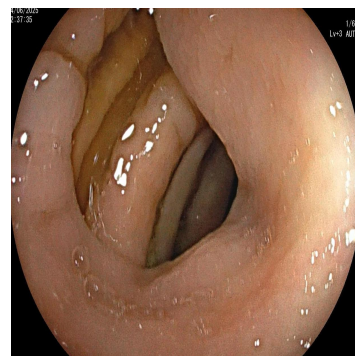

[4]Ascending Colon



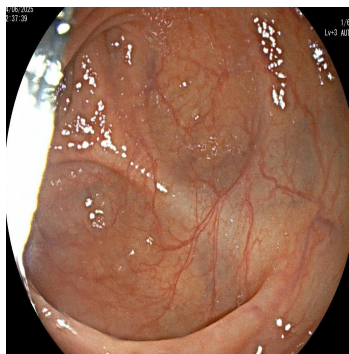

[5]Hepatic flexure



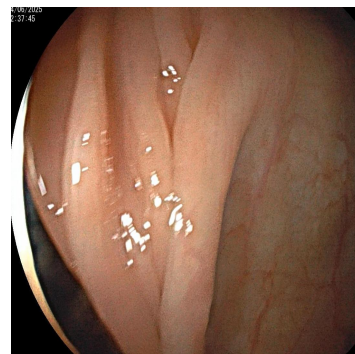

[6]Hepatic flexure



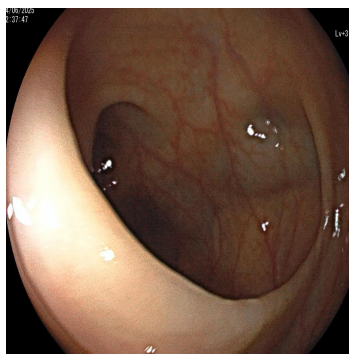

[7]Transverse Colon



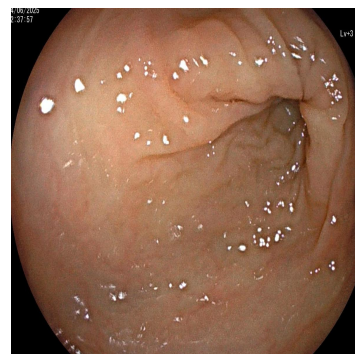

[8]Transverse Colon

Signature

พ.ญ.สุชาวดี ไตรภักษาสกุล

Reported by EndoCAPTURE



โรงพยาบาลเลย

32/1 ถ.มลิวรรณ หมู่ 1 ตำบล/แขวง กุดป่อง อำเภอ/เขต เมืองเลย จังหวัด
เลย 42000

HN : 0633987

Name : นางวานี โซโสภา

Gender : หญิง

Age : 61 ปี

Operation Date : 14-06-2568 (12:21:38)

โครงการคัดกรองมะเร็งลำไส้ (Colonoscopy Screening)
Screening Report (Colonoscopy)



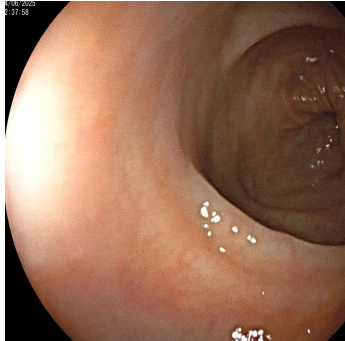

[9] Transverse Colon



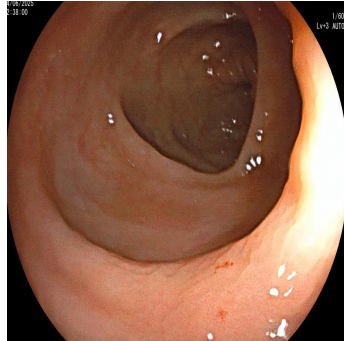

[10] Splenic flexure



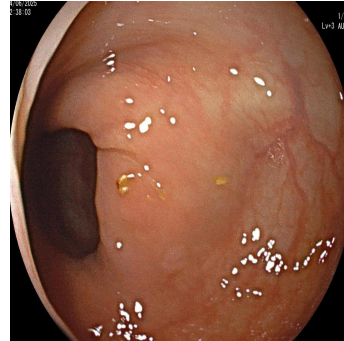

[11] Descending Colon



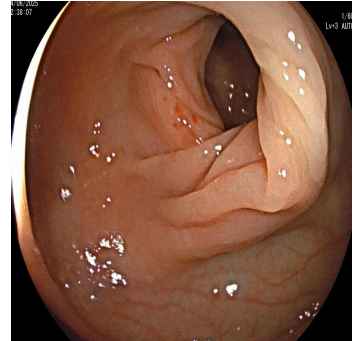

[12] Descending Colon



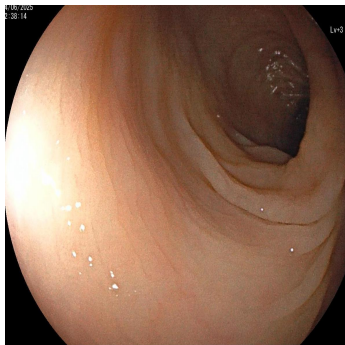

[13] Descending Colon



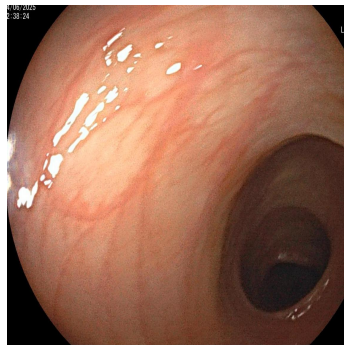

[14] Descending Colon



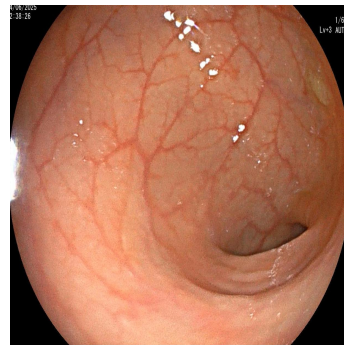

[15] Descending Colon



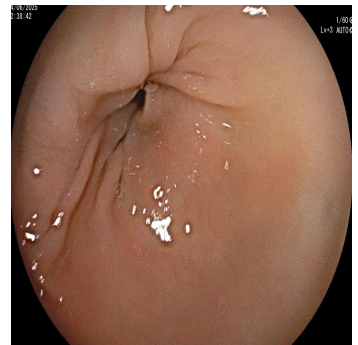

[16] Descending Colon



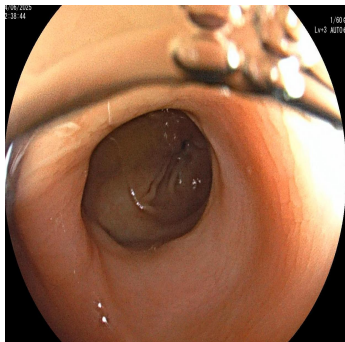

[17] Sigmoid Colon



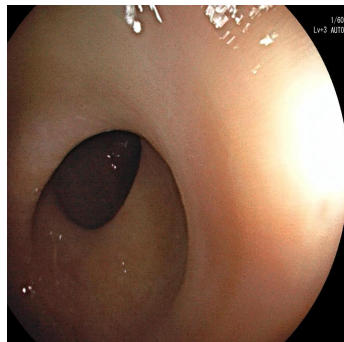

[18] Sigmoid Colon



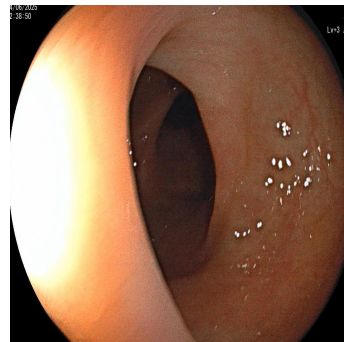

[19] Sigmoid Colon



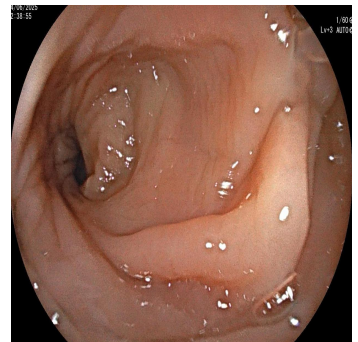

[20] Sigmoid Colon



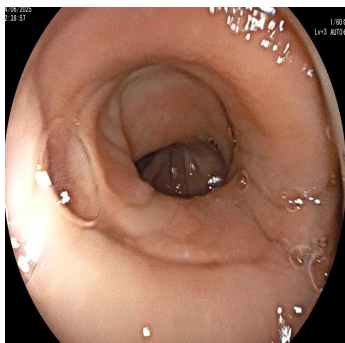

[21] Sigmoid Colon



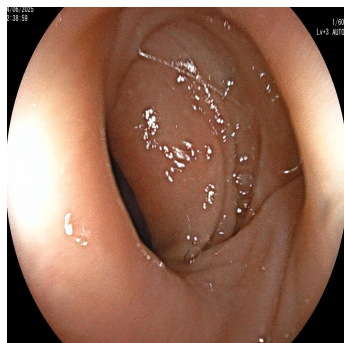

[22] Rectum



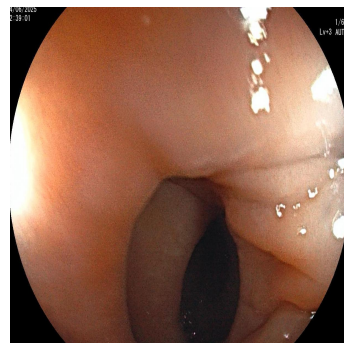

[23] Rectum



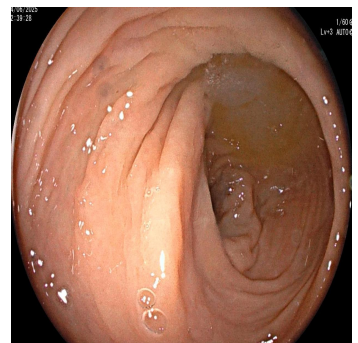

[24] Rectum

Signature

พ.ญ.สุชาวดี ไตรรักษาสุภา

Reported by EndoCAPTURE