



โรงพยาบาลเลย

32/1 ถ.มลิวรรณ หมู่ 1 ตำบล/แขวง ภูหลวง อำเภอ/เขต เมืองเลย จังหวัด
เลย 42000

HN : 0672781

Name : นายนิลัน ราชบุตร

Gender : ชาย

Age : 62 ปี

Operation Date : 15-06-2568 (09:46:07)

โครงการคัดกรองมะเร็งลำไส้ (Colonoscopy Screening)

Screening Report (Colonoscopy)

ENDOSCOPIST

อชิรญา มานะรัฐะ

ASSISTANTS

N/A

ATTENDENT

PATIENT IN: 09:46:07

OPERATION TIME : 09:46:07 - 10:17:23 (31
Minutes)

WITHDRAWAL TIME :

INSERTION TIME :

PLACE :

ENDOSCOPE USED : medica SN 00000 [medica]

BRIEF HISTORY : FIT +ve

INDICATION : Fit Positive

ANESTHESIA : N/A

MEDICATION : N/A

PRE-DIAGNOSTIC : FIT +

Boston Bowel Prep Score : -

BOWEL PREPARATION : None

TECHNIQUE : None

FINDINGS:

Anal canal: Normal

Rectum: Normal

Sigmoid Colon: pedunculated polyp 40
cm from AV

Descending Colon: pedunculated polyp 60
cm from AV

Splenic flexure: Normal

Transverse Colon: pedunculated poly 80 cm
from AV

Hepatic flexure: Normal

Ascending Colon: Normal

Appendiceal Orifice: Normal

Cecum: Normal

Terminal ileum: Normal

POST-DIAGNOSTIC

K635 Colonic polyp

PROCEDURE

4523 Colonoscopy

4542 Polypectomy

Hemoclip 3 pcs.

COMPLICATION : None Complication

ESTIMATED BLOOD LOSS : N/A

BLOOD TRANSFUSION : N/A

PLAN : N/A



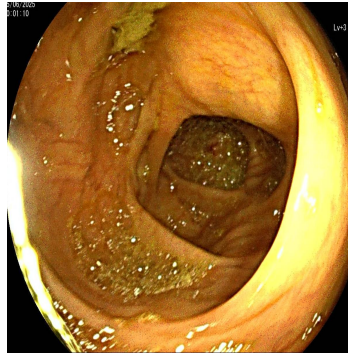

[1]



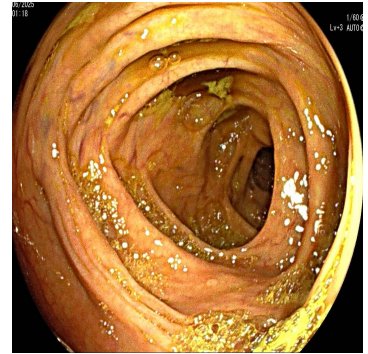

[2]



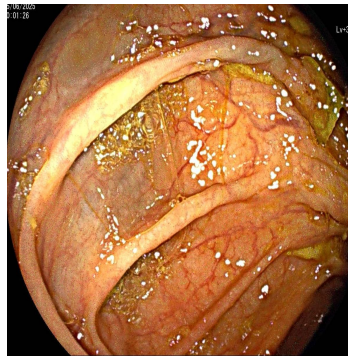

[3]



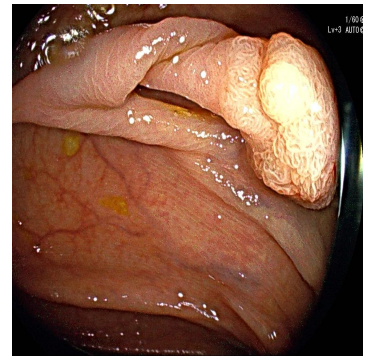

[4] 80 cm from AV



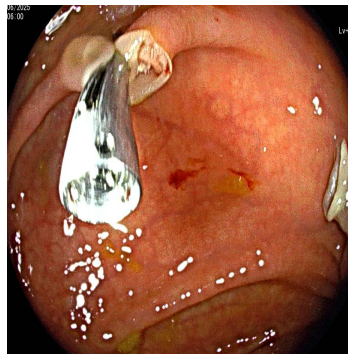

[5]



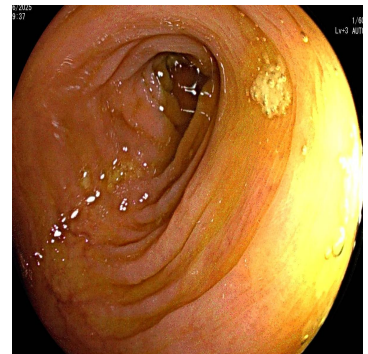

[6]



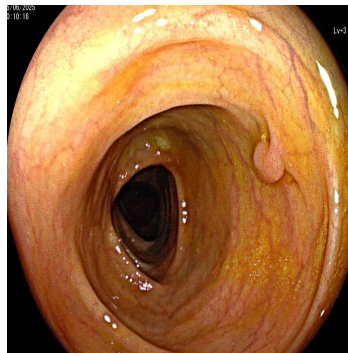

[7] 60 cm from AV



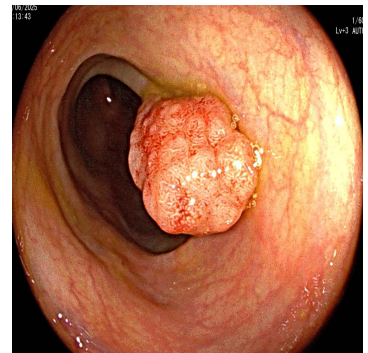

[8] 40 cm from AV

Signature

อชิรญา

อชิรญา มานะรัฐะ

Reported by EndoCAPTURE