โรงพยาบาลเลย

32/1 ถ.มลิวรรณ หมู่ 1 ตำบล/แขวง กุดป่อง อำเภอ/เขต เมืองเลย จังหวัด เลย 42000

HN : 0687350

Name : นายเทวดา ใจเผื่อ

Gender : ชาย

Age : 68 ปี

Operation Date : 14-06-2568 (09:04:03)

โครงการคัดกรองมะเร็งลำไส้ (Colonoscopy Screening)

Screening Report (Colonoscopy)

ENDOSCOPIST
นพ.นิธิรุจน์ กิตติธีระพัฒน์

ASSISTANTS
N/A

ATTENDENT

PATIENT IN: 09:04:00
OPERATION TIME : 09:04:03 - 09:49:15 (45 Minutes)
WITHDRAWAL TIME :
INSERTION TIME :
PLACE :
ENDOSCOPE USED : medica SN 00000 [medica]
BRIEF HISTORY : FIT test positive
INDICATION : Fit Positive
ANESTHESIA : N/A
MEDICATION : Fentanyl 75 mcg.
PRE-DIAGNOSTIC :
Boston Bowel Prep Score : -
BOWEL PREPARATION : Fair
TECHNIQUE : None
FINDINGS:

Anal canal:	Normal
Rectum:	Normal
Sigmoid Colon:	Normal
Descending Colon:	Normal
Splenic flexure:	Normal
Transverse Colon:	polyp 4 mm s/p cold snare polypectomy + Hemoclip x1, polyp 2 mm s/p cold snare polypectomy + Hemoclip x1 (distal transverse)
Hepatic flexure:	polyp 5 mm s/p cold snare polypectomy + Hemoclip x1
Ascending Colon:	polyp 2 mm, polyp 5 mm s/p cold snare polypectomy x2 + Hemoclip x1
Appendiceal Orifice:	Normal
Cecum:	Normal
Terminal ileum:	N/A

POST-DIAGNOSTIC
K635 Colonic polyp
PROCEDURE
4542 Polypectomy
Hemoclip 4 pcs. Polypectomy with Cold snare
SPECIMEN : 4 Bottle
COMPLICATION : None Complication
ESTIMATED BLOOD LOSS : N/A
BLOOD TRANSFUSION : N/A
PLAN : N/A

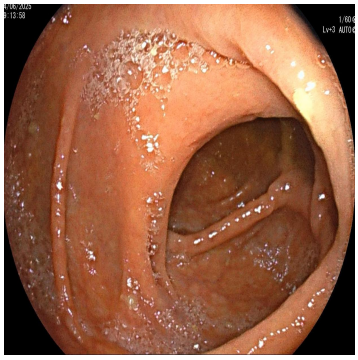

[1]Cecum

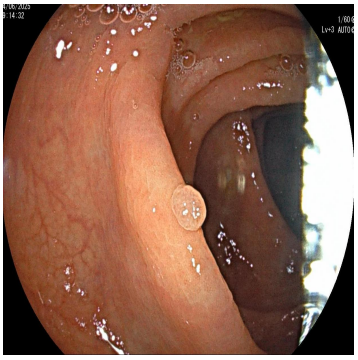

[2]Ascending Colon
polyp 2 mm s/p cold snare polypectomy

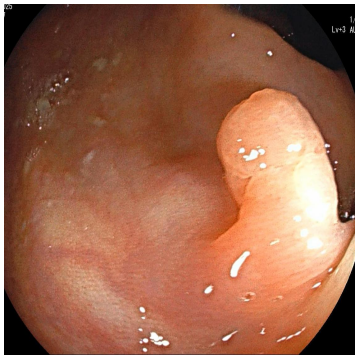

[3]Ascending Colon
polyp 5 mm s/p cold snare polypectomy

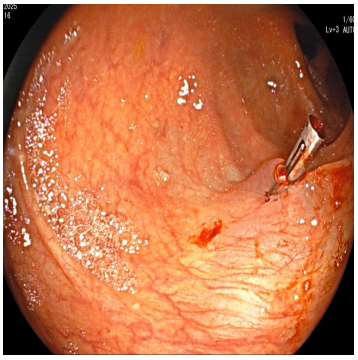

[4]Ascending Colon
Post polypectomy + Hemoclip

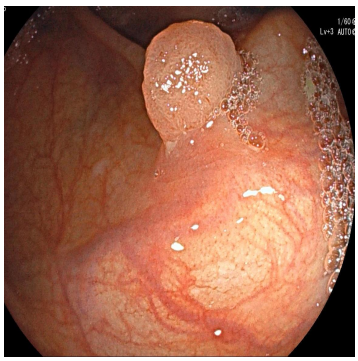

[5]Hepatic flexure
polyp 5 mm s/p cold snare polypectomy

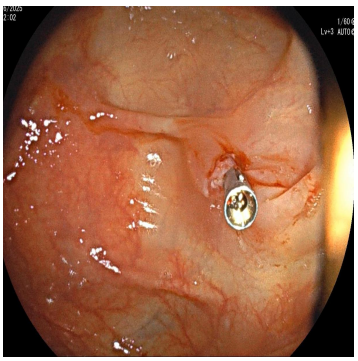

[6]Hepatic flexure
Post polypectomy + Hemoclip

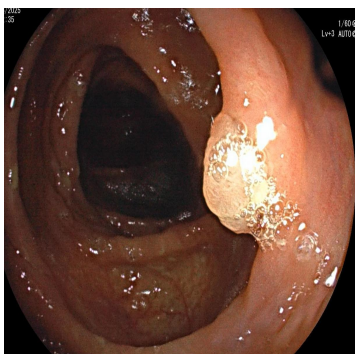

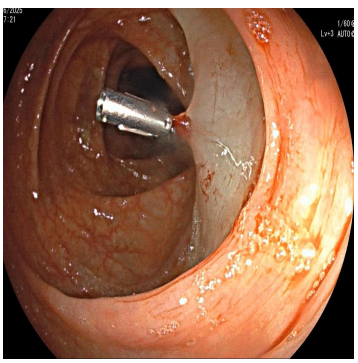

[8]Transverse Colon
Post polypectomy + Hemoclip

Signature_____ นพ.นิธิรุจน์ กิตติธีระพัฒน์

Reported by EndoCAPTURE

โรงพยาบาลเลย

32/1 ถ.มลิวรรณ หมู่ 1 ตำบล/แขวง กุดป่อง อำเภอ/เขต เมืองเลย จังหวัด เลย 42000

HN : 0687350

Name : นายเทวดา ใจเผื่อ
Gender : ชาย
Age : 68 ปี
Operation Date : 14-06-2568 (09:04:03)

โครงการคัดกรองมะเร็งลำไส้ (Colonoscopy Screening)
Screening Report (Colonoscopy)

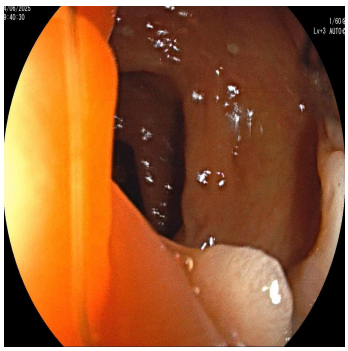

[9] Transverse Colon
polyp 2 mm s/p cold snare polypectomy

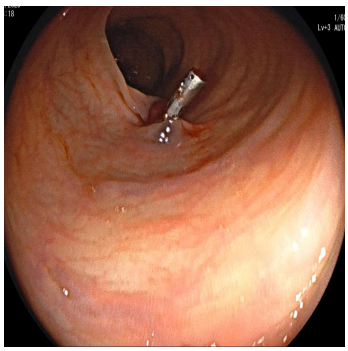

[10] Transverse Colon
Post polypectomy + Hemoclip

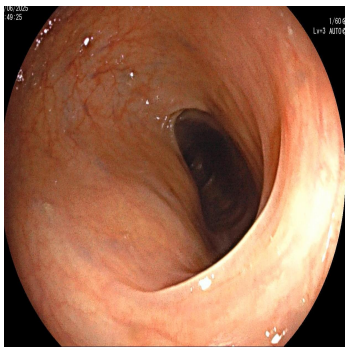

[11] Splenic flexure

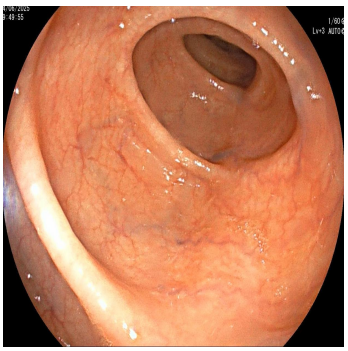

[12] Descending Colon

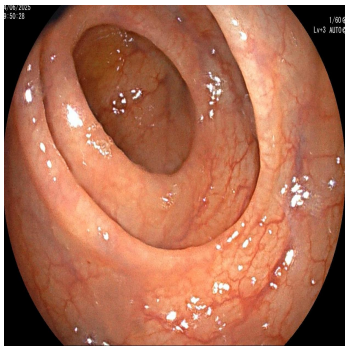

[13] Sigmoid Colon

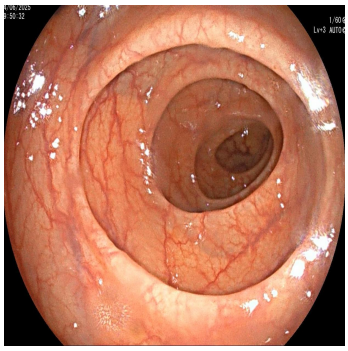

[14] Rectum

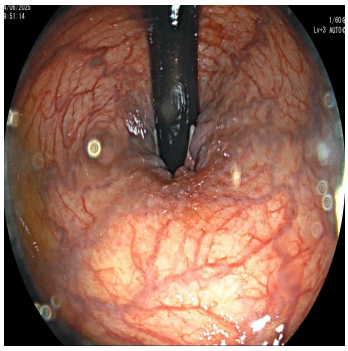

[15] Anal canal

Signature_____ นพ.นิธิรุจน์ กิตติธีระพัฒน์

Reported by EndoCAPTURE