



โรงพยาบาลเลย

32/1 ถ.มลิวรรณ หมู่ 1 ตำบล/แขวง กุดป่อง อำเภอ/เขต เมืองเลย จังหวัด
เลย 42000

HN : 0687350

Name : นายเทวตา ใจเฟื้อ

Gender : ชาย

Age : 68 ปี

Operation Date : 14-06-2568 (09:04:03)

โครงการคัดกรองมะเร็งลำไส้ (Colonoscopy Screening)
Screening Report (Colonoscopy)

ENDOSCOPIST

นพ.นิธิรจน์ กิตติธีระพัฒน์

ASSISTANTS

N/A

ATTENDENT

PATIENT IN: 09:04:00

OPERATION TIME : 09:04:03 - 09:49:15 (45
Minutes)

WITHDRAWAL TIME :

INSERTION TIME :

PLACE :

ENDOSCOPE USED : medica SN 00000 [medica]

BRIEF HISTORY : FIT test positive

INDICATION : Fit Positive

ANESTHESIA : N/A

MEDICATION : Fentanyl 75 mcg.

PRE-DIAGNOSTIC :

Boston Bowel Prep Score : -

BOWEL PREPARATION : Fair

TECHNIQUE : None

FINDINGS:

Anal canal:

Normal

Rectum:

Normal

Sigmoid Colon:

Normal

Descending Colon:

Normal

Splenic flexure:

Normal

Transverse Colon:

polyp 4 mm s/p cold
snare polypectomy +
Hemoclip x1, polyp 2 mm
s/p cold snare
polypectomy + Hemoclip
x1 (distal transverse)

Hepatic flexure:

polyp 5 mm s/p cold
snare polypectomy +
Hemoclip x1

Ascending Colon:

polyp 2 mm, polyp 5 mm
s/p cold snare
polypectomy x2 +
Hemoclip x1

Appendiceal Orifice:

Normal

Cecum:

Normal

Terminal ileum:

N/A

POST-DIAGNOSTIC

K635 Colonic polyp

PROCEDURE

4542 Polypectomy

Hemoclip 4 pcs. Polypectomy with Cold snare

SPECIMEN : 4 Bottle

COMPLICATION : None Complication

ESTIMATED BLOOD LOSS : N/A

BLOOD TRANSFUSION : N/A

PLAN : N/A



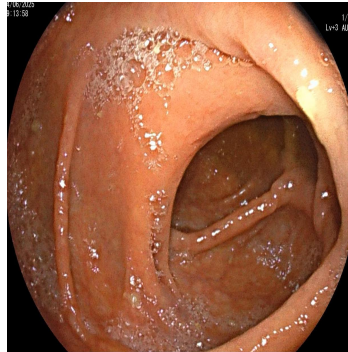

[1]Cecum



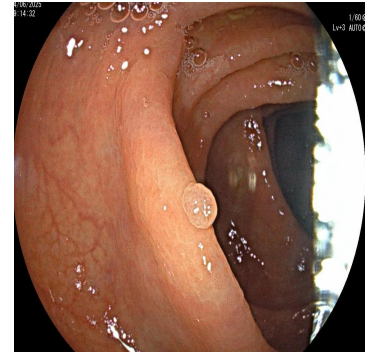

[2]Ascending Colon
polyp 2 mm s/p cold snare
polypectomy



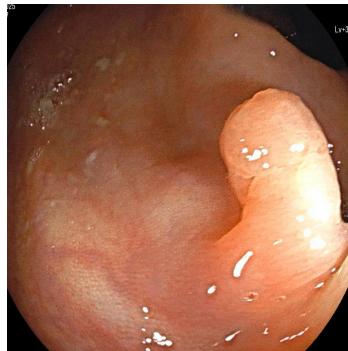

[3]Ascending Colon
polyp 5 mm s/p cold snare
polypectomy



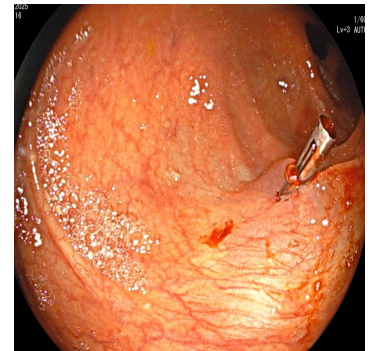

[4]Ascending Colon
Post polypectomy + Hemoclip



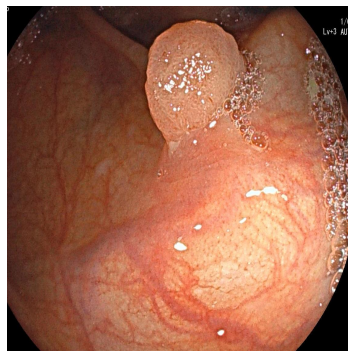

[5]Hepatic flexure
polyp 5 mm s/p cold snare
polypectomy



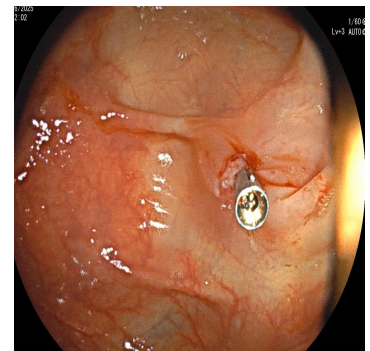

[6]Hepatic flexure
Post polypectomy + Hemoclip



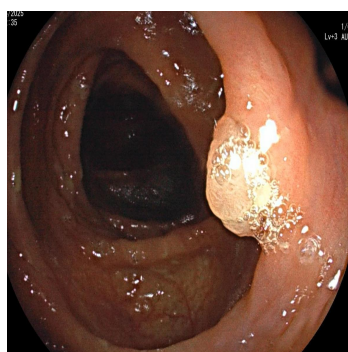

[7]Transverse Colon
polyp 4 mm s/p cold snare
polypectomy



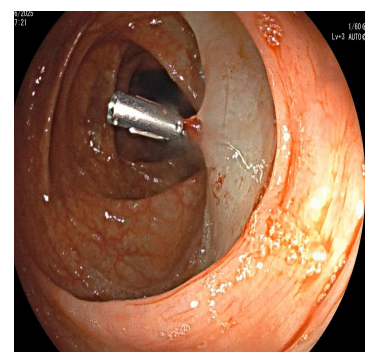

[8]Transverse Colon
Post polypectomy + Hemoclip

Signature

นพ.นิธิรจน์ กิตติธีระพัฒน์



โรงพยาบาลเลย

32/1 ถ.มลิวรรณ หมู่ 1 ตำบล/แขวง กุดป่อง อำเภอ/เขต เมืองเลย จังหวัด
เลย 42000

HN : 0687350

Name : นายเทวตา ใจเฟื้อ

Gender : ชาย

Age : 68 ปี

Operation Date : 14-06-2568 (09:04:03)

โครงการคัดกรองมะเร็งลำไส้ (Colonoscopy Screening)
Screening Report (Colonoscopy)



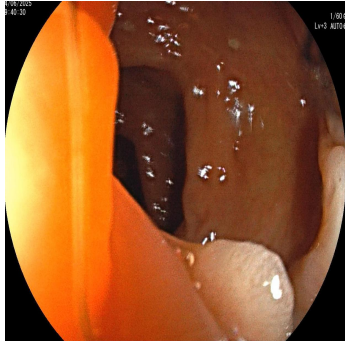

[9] Transverse Colon
polyp 2 mm s/p cold snare
polypectomy



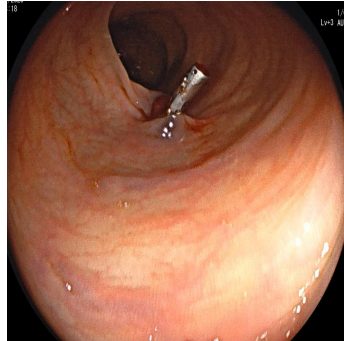

[10] Transverse Colon
Post polypectomy +
Hemoclip



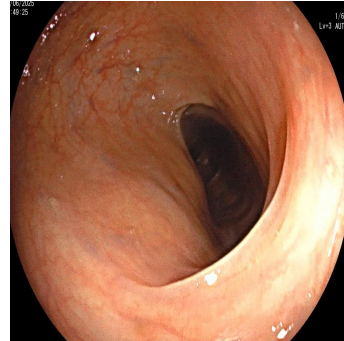

[11] Splenic flexure



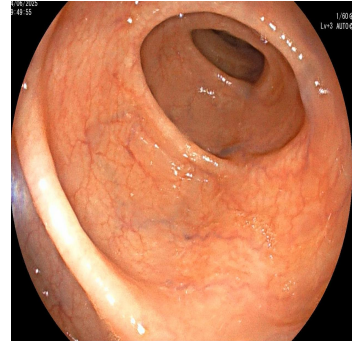

[12] Descending Colon



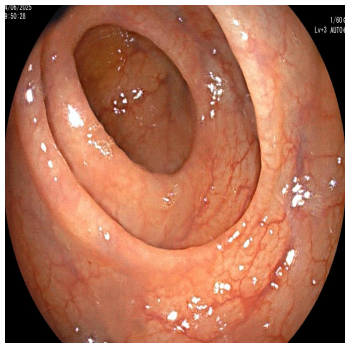

[13] Sigmoid Colon



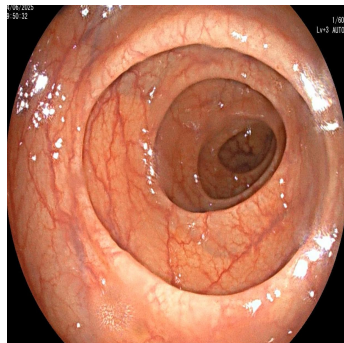

[14] Rectum



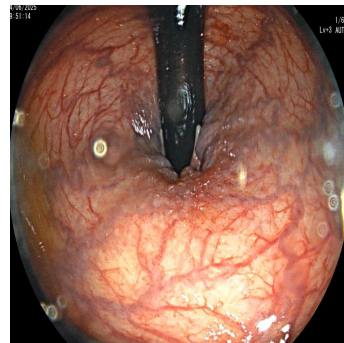

[15] Anal canal

Signature

พ.นัธิรณ กิตติระพัฒน์

Reported by EndoCAPTURE