



โรงพยาบาลเลย

32/1 ถ.มลิวรรณ หมู่ 1 ตำบล/แขวง กุดป่อง อำเภอ/เขต เมืองเลย จังหวัด
เลย 42000

HN : 0690363

Name : นายสุกัฏ วรรณลา

Gender : ชาย

Age : 69 ปี

Operation Date : 14-06-2568 (14:10:26)

โครงการคัดกรองมะเร็งลำไส้ (Colonoscopy Screening)

Screening Report (Colonoscopy)

ENDOSCOPIST

นพ.สามารถ ภูวไพริศริศา

ASSISTANTS

N/A

ATTENDENT

PATIENT IN: 14:10:26

OPERATION TIME : 14:10:26 - 14:40:11 (29
Minutes)

WITHDRAWAL TIME :

INSERTION TIME :

PLACE :

ENDOSCOPE USED :

BRIEF HISTORY : CRC screening

INDICATION : CRC screening

ANESTHESIA : IV sedation

MEDICATION : Fentanyl 50 mcg.

PRE-DIAGNOSTIC : CRC screening

Boston Bowel Prep Score : A (SUCCESS)

BOWEL PREPARATION : Good PEG 3000

TECHNIQUE : None

FINDINGS:

Anal canal:

Normal

Rectum:

Normal

Sigmoid Colon:

Large stalk pedunculated
polyp NICE II 1.5 cm at 25
cm from AV---->EMR with
clip x4

Descending Colon:

Normal

Splenic flexure:

Normal

Transverse Colon:

Normal

Hepatic flexure:

Normal

Ascending Colon:

Sessile polyp 0.5 cm NICE
II at 80 cm from AV---->
CSP

Appendiceal Orifice:

Normal

Cecum:

Normal

Terminal ileum:

Normal

POST-DIAGNOSTIC

K635 Colonic polyp

PROCEDURE

4836 EMR

Polypectomy with Cold snare

SPECIMEN : polyp x2 bottle (polyp at S-colon, A-
colon) 2 Bottle

COMPLICATION : No Immediate Complication

ESTIMATED BLOOD LOSS : N/A

BLOOD TRANSFUSION : N/A

PLAN : N/A



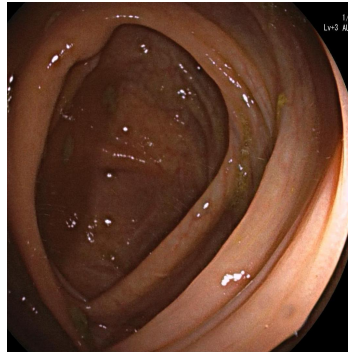

[1]



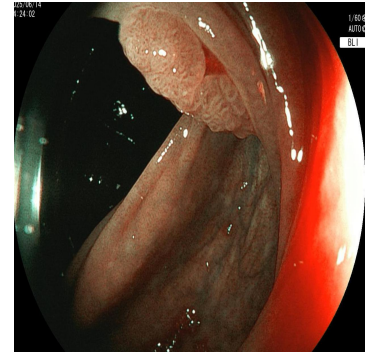

[2]



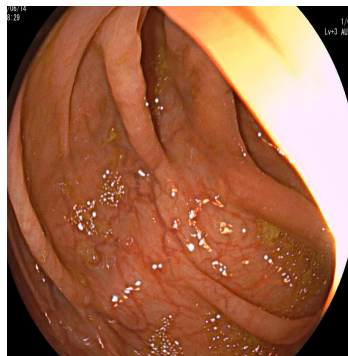

[3]



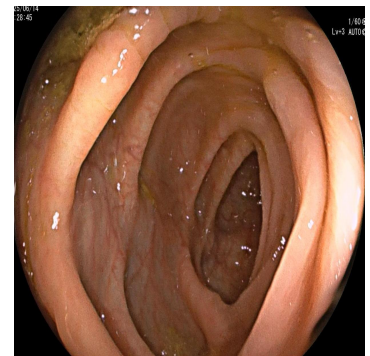

[4]



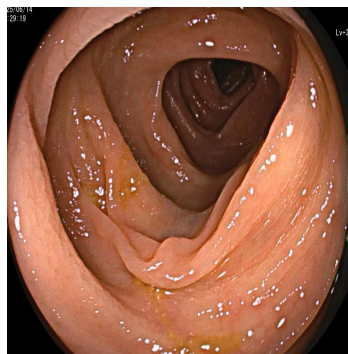

[5]



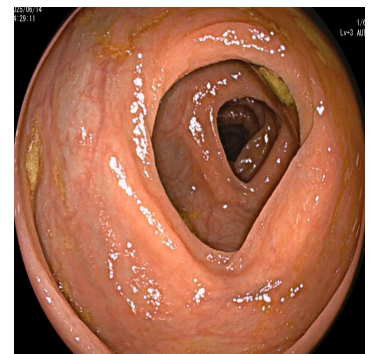

[6]



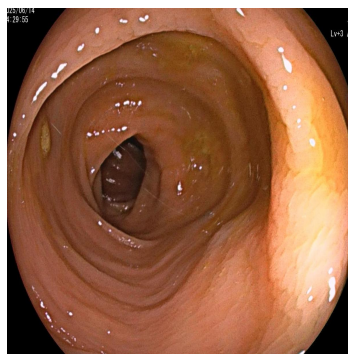

[7]



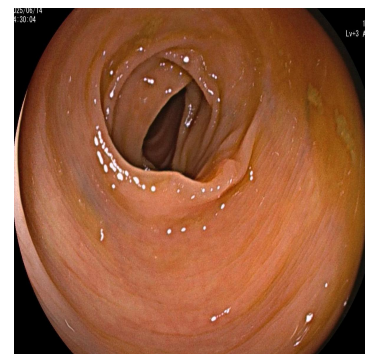

[8]

Signature _____ นพ.สามารถ ภูวไพริศริศา

Reported by EndoCAPTURE



โรงพยาบาลเลย

32/1 ถ.มลิวรรณ หมู่ 1 ตำบล/แขวง กุดป่อง อำเภอ/เขต เมืองเลย จังหวัด
เลย 42000

HN : 0690363

Name : นายสุกั วรรณลา

Gender : ชาย

Age : 69 ปี

Operation Date : 14-06-2568 (14:10:26)

โครงการคัดกรองมะเร็งลำไส้ (Colonoscopy Screening)

Screening Report (Colonoscopy)



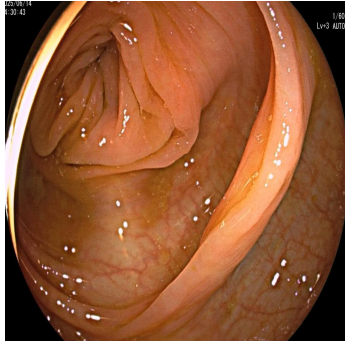

[9]



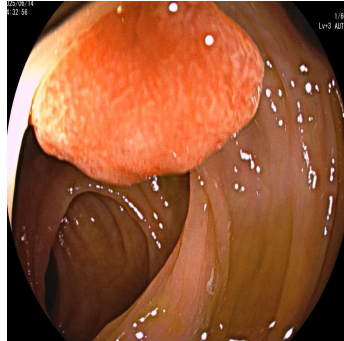

[10]



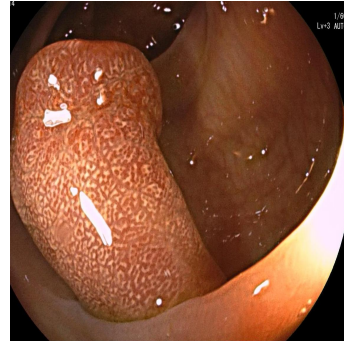

[11]



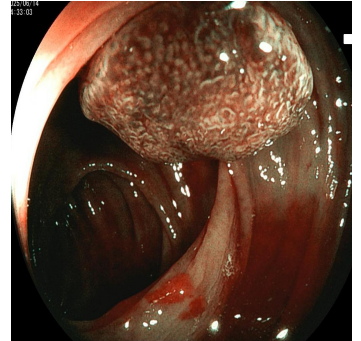

[12]



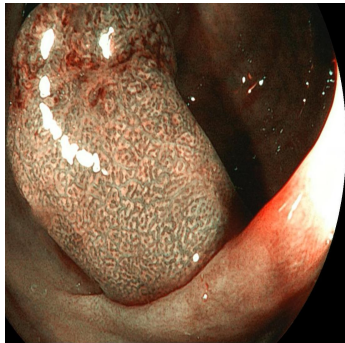

[13]



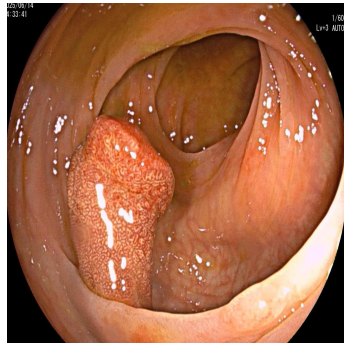

[14]



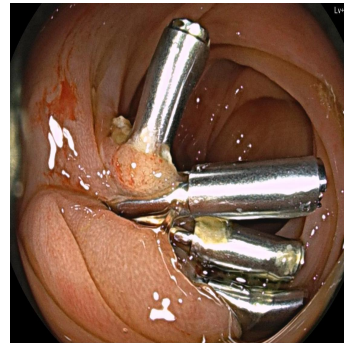

[15]



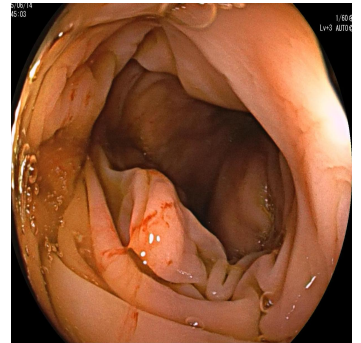

[16]



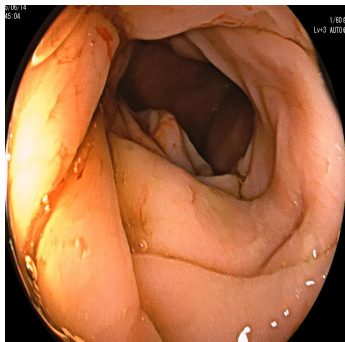

[17]



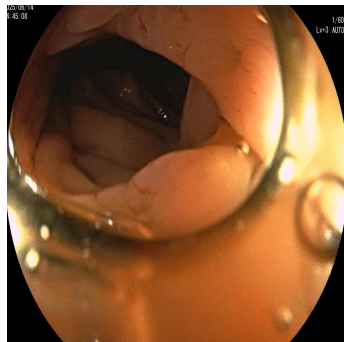

[18]

Signature _____ นพ.สามารถ ภูวไพริศิตา

Reported by EndoCAPTURE