



โรงพยาบาลเลย

32/1 ถ.มลิวรรณ หมู่ 1 ตำบล/แขวง ภูหลวง อำเภอ/เขต เมืองเลย จังหวัด
เลย 42000

HN : 0690590

Name : นางสาว เหตุเกษ

Gender : หญิง

Age : 61 ปี

Operation Date : 14-06-2568 (14:00:24)

โครงการคัดกรองมะเร็งลำไส้ (Colonoscopy Screening)

Screening Report (Colonoscopy)

ENDOSCOPIST

พว.นิธิรจน์ กิตติธีระพัฒน์

ASSISTANTS

N/A

ATTENDENT

PATIENT IN: 14:00:24

OPERATION TIME : 14:00:24 - 14:14:35 (14
Minutes)

WITHDRAWAL TIME :

INSERTION TIME :

PLACE : Station02

ENDOSCOPE USED : medica SN 00000 [medica]

BRIEF HISTORY :

INDICATION : CRC screening

ANESTHESIA : N/A

MEDICATION : N/A

Boston Bowel Prep Score : -

BOWEL PREPARATION : Good

TECHNIQUE : None

FINDINGS:

Anal canal:	Normal
Rectum:	Normal
Sigmoid Colon:	Normal
Descending Colon:	Normal
Splenic flexure:	Normal
Transverse Colon:	Normal
Hepatic flexure:	Normal
Ascending Colon:	Normal
Appendiceal Orifice:	Normal
Cecum:	Normal
Terminal ileum:	Normal

POST-DIAGNOSTIC

Normal Colonoscopy

PROCEDURE

4523 Colonoscopy

COMPLICATION : None Complication

ESTIMATED BLOOD LOSS : N/A

BLOOD TRANSFUSION : N/A

PLAN : N/A



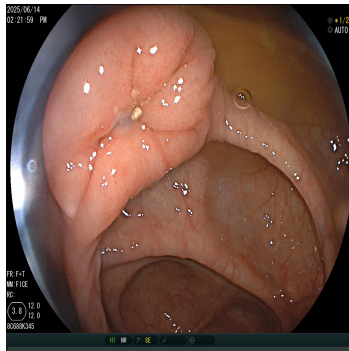

[1]Terminal ileum



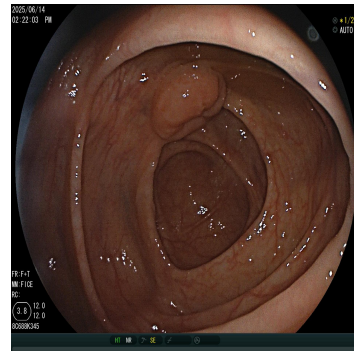

[2]Cecum



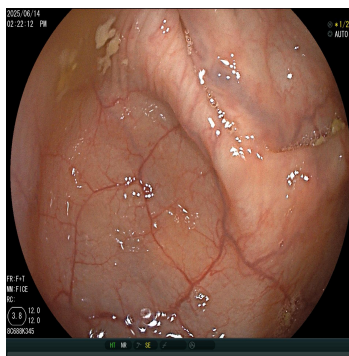

[3]Ascending Colon



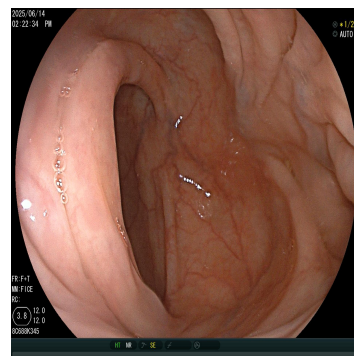

[4]Hepatic flexure



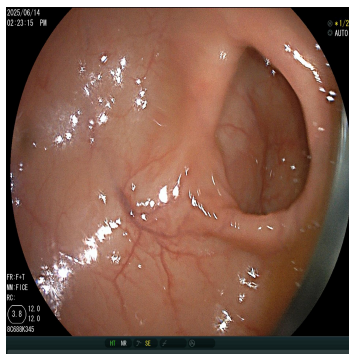

[5]Transverse Colon



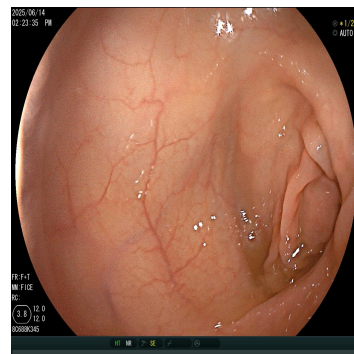

[6]Descending Colon



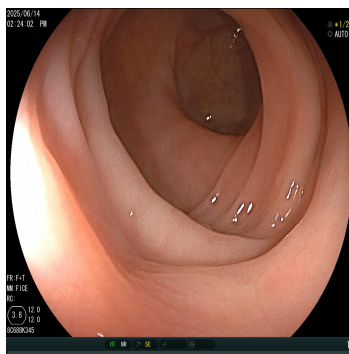

[7]Sigmoid Colon



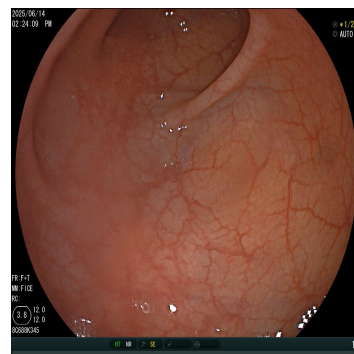

[8]Rectum

Signature

พว.นิธิรจน์ กิตติธีระพัฒน์

Reported by EndoCAPTURE