



โรงพยาบาลเลย

32/1 ถ.มลิวรรณ หมู่ 1 ตำบล/แขวง กุดป่อง อำเภอ/เขต เมืองเลย จังหวัด
เลย 42000

HN : 0690591

Name : นายจำเนียร ลาดลี

Gender : ชาย

Age : 47 ปี

Operation Date : 14-06-2568 (10:31:36)

โครงการคัดกรองมะเร็งลำไส้ (Colonoscopy Screening)
Screening Report (Colonoscopy)

ENDOSCOPIST

พญ.เขมิสร ฤกษ์สุดแสน

ASSISTANTS

N/A

ATTENDENT

PATIENT IN: 10:31:36

OPERATION TIME : 10:31:36 - 10:38:18 (6 Minutes)

WITHDRAWAL TIME :

INSERTION TIME :

PLACE : Station 1

ENDOSCOPE USED : medica SN 00000 [medica]

BRIEF HISTORY : FIT positive

INDICATION : Fit Positive

ANESTHESIA : TIVA

MEDICATION : Fentanyl

PRE-DIAGNOSTIC :

Boston Bowel Prep Score : -

BOWEL PREPARATION : Good

TECHNIQUE : None

FINDINGS:

Anal canal: Normal
Rectum: Normal
Sigmoid Colon: Normal
Descending Colon: Normal
Splenic flexure: Normal
Transverse Colon: Normal
Hepatic flexure: Normal
Ascending Colon: pedunculate polyp 0.3cm
at ascending colon S/P
polypectomy with hot
snare with hemoclip*1

Appendiceal Orifice: Normal

Cecum: Normal

Terminal ileum: N/A

POST-DIAGNOSTIC

K635 Colonic polyp

PROCEDURE

4523 Colonoscopy

4542 Polypectomy

Hemoclip 1 pcs.

SPECIMEN : colonic polyp 1 Bottle

COMPLICATION : No Immediate Complication

ESTIMATED BLOOD LOSS : N/A

BLOOD TRANSFUSION : N/A

PLAN : N/A



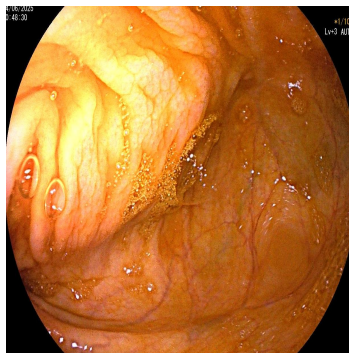

[1]Cecum



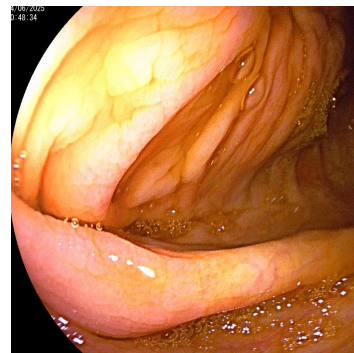

[2]



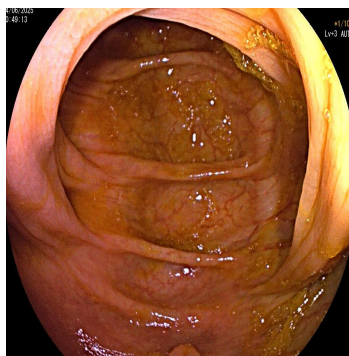

[3]



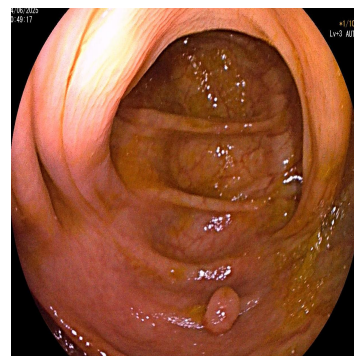

[4]



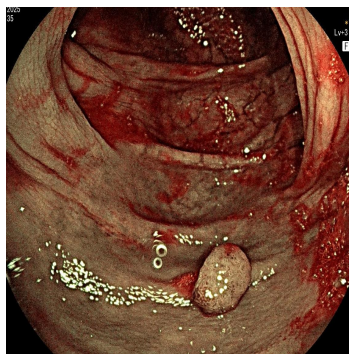

[5]



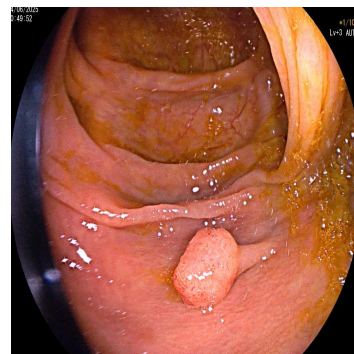

[6]



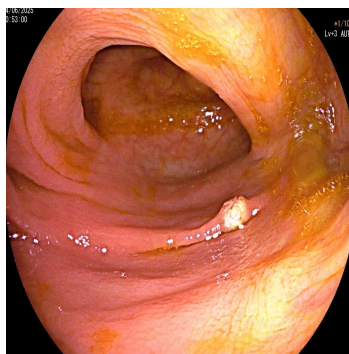

[7]



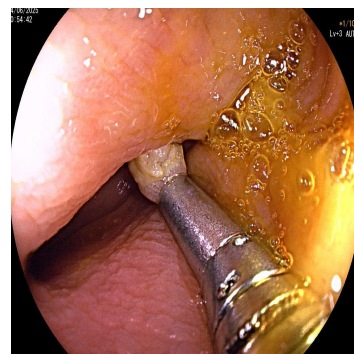

[8]

Signature

พญ.เขมิสร ฤกษ์สุดแสน

Reported by EndoCAPTURE



โรงพยาบาลเลย

32/1 ถ.มลิวรรณ หมู่ 1 ตำบล/แขวง กุดป่อง อำเภอ/เขต เมืองเลย จังหวัด
เลย 42000

HN : 0690591

Name : นายจำเนียร ลาดลี

Gender : ชาย

Age : 47 ปี

Operation Date : 14-06-2568 (10:31:36)

โครงการคัดกรองมะเร็งลำไส้ (Colonoscopy Screening)

Screening Report (Colonoscopy)



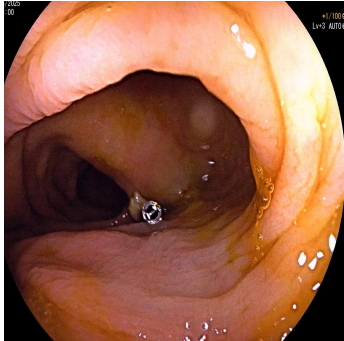

[9]



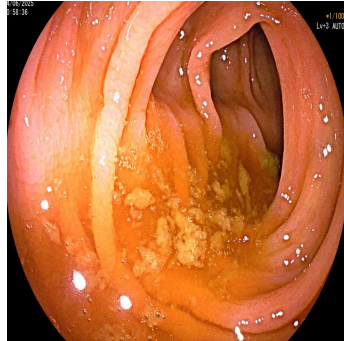

[10]



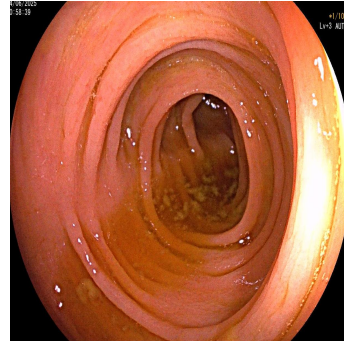

[11]



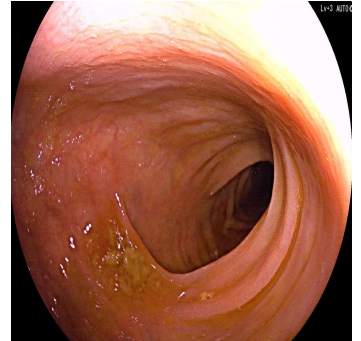

[12]



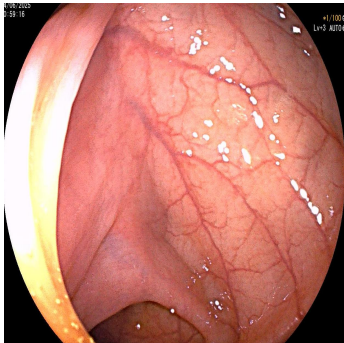

[13]



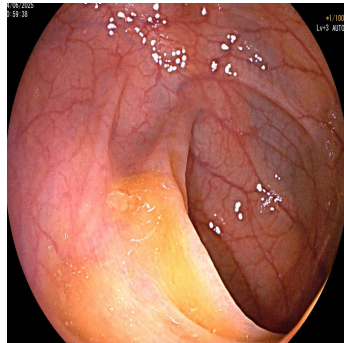

[14]



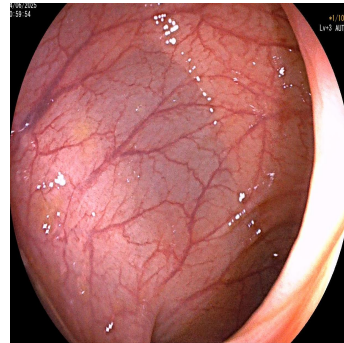

[15]



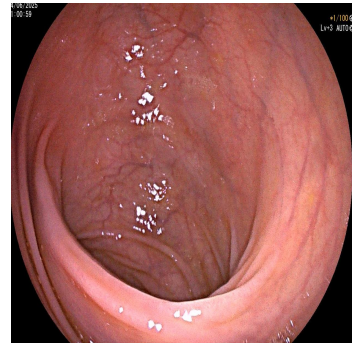

[16]



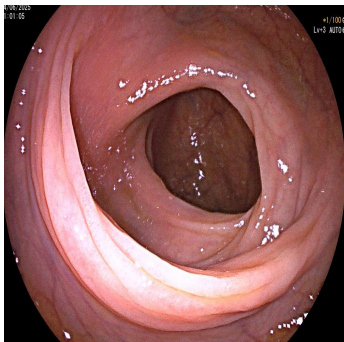

[17]

Signature

พญ.เขมิสร ฤกษ์สุดแสน

Reported by EndoCAPTURE