โรงพยาบาลเลย

32/1 ถ.มลิวรรณ หมู่ 1 ตำบล/แขวง กุดป่อง อำเภอ/เขต เมืองเลย จังหวัด เลย 42000

HN : 0690591

Name : นายจำเนียร ลาดลี

Gender : ชาย

Age : 47 ปี

Operation Date : 14-06-2568 (10:31:36)

โครงการคัดกรองมะเร็งลำไส้ (Colonoscopy Screening)

Screening Report (Colonoscopy)

ENDOSCOPIST
พญ.เขมิสรา ฤกษ์สุดแสน

ASSISTANTS
N/A

ATTENDENT

PATIENT IN: 10:31:36
OPERATION TIME : 10:31:36 - 10:38:18 (6 Minutes)
WITHDRAWAL TIME :
INSERTION TIME :
PLACE : Station 1
ENDOSCOPE USED : medica SN 00000 [medica]
BRIEF HISTORY : FIT positive
INDICATION : Fit Positive
ANESTHESIA : TIVA
MEDICATION : Fentanyl
PRE-DIAGNOSTIC :
Boston Bowel Prep Score : -
BOWEL PREPARATION : Good
TECHNIQUE : None
FINDINGS:

Anal canal:	Normal
Rectum:	Normal
Sigmoid Colon:	Normal
Descending Colon:	Normal
Splenic flexure:	Normal
Transverse Colon:	Normal
Hepatic flexure:	Normal
Ascending Colon:	pedunculate polyp 0.3cm at ascending colon S/P polypectomy with hot snare with hemoclip*1
Appendiceal Orifice:	Normal
Cecum:	Normal
Terminal ileum:	N/A

POST-DIAGNOSTIC
K635 Colonic polyp
PROCEDURE
4523 Colonoscopy
4542 Polypectomy
Hemoclip 1 pcs.
SPECIMEN : colonic polyp 1 Bottle
COMPLICATION : No Immediate Complication
ESTIMATED BLOOD LOSS : N/A
BLOOD TRANSFUSION : N/A
PLAN : N/A

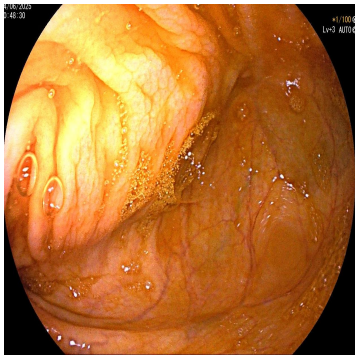
[1]Cecum

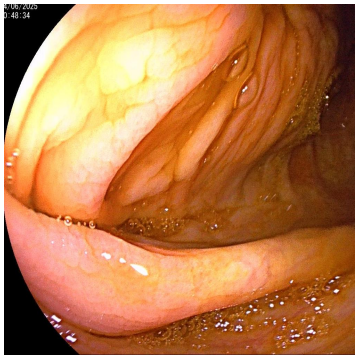
[2]

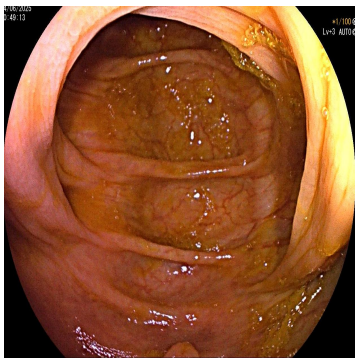
[3]

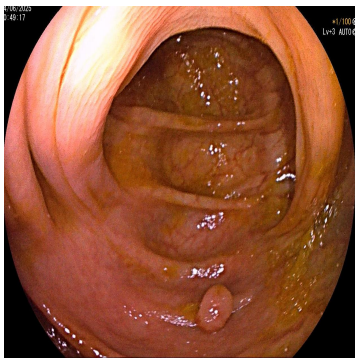
[4]

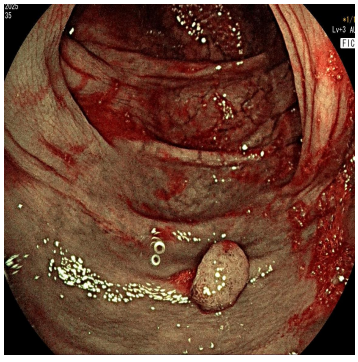
[5]

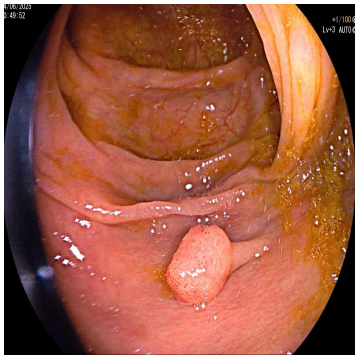
[6]

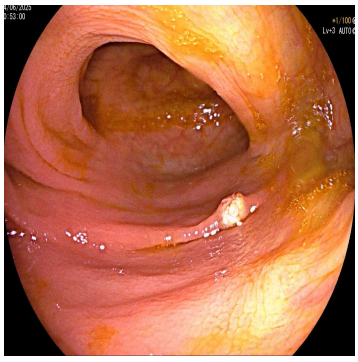
[7]

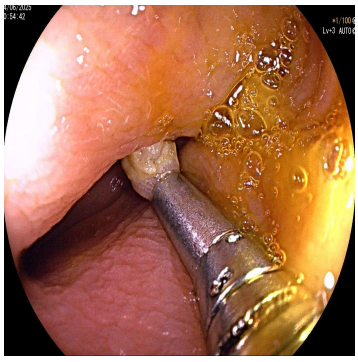
[8]

Signature **พญ.เขมิสรา ฤกษ์สุดแสน** **Reported by EndoCAPTURE**

โรงพยาบาลเลย

32/1 ถ.มลิวรรณ หมู่ 1 ตำบล/แขวง กุดป่อง อำเภอ/เขต เมืองเลย จังหวัด เลย 42000

HN : 0690591

Name : นายจำเนียร ลาดลี

Gender : ชาย

Age : 47 ปี

Operation Date : 14-06-2568 (10:31:36)

โครงการคัดกรองมะเร็งลำไส้ (Colonoscopy Screening)

Screening Report (Colonoscopy)

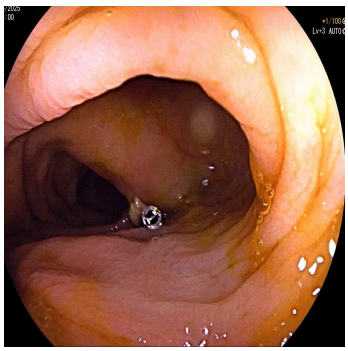

[9]

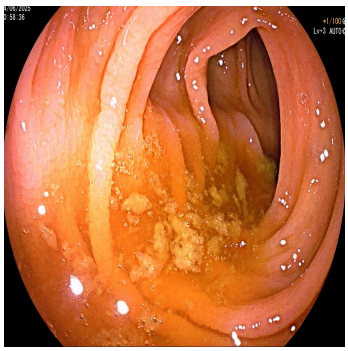

[10]

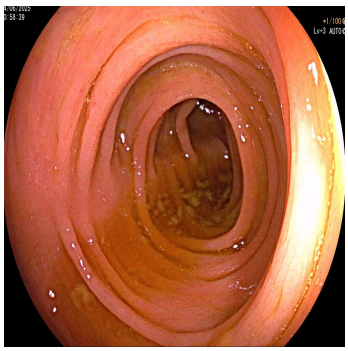

[11]

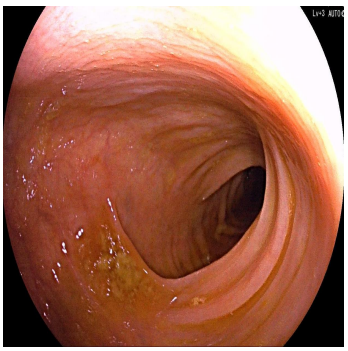

[12]

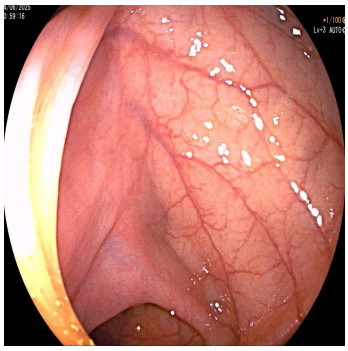

[13]

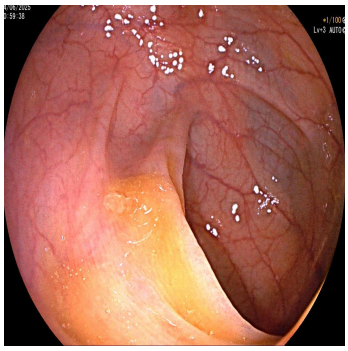

[14]

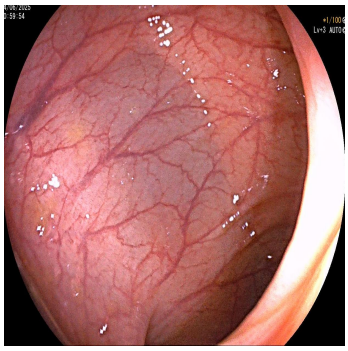

[15]

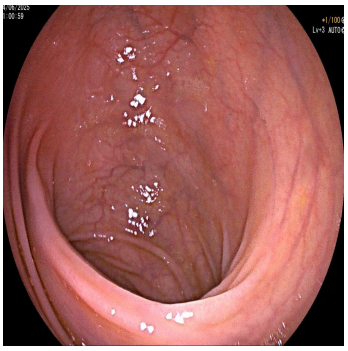

[16]

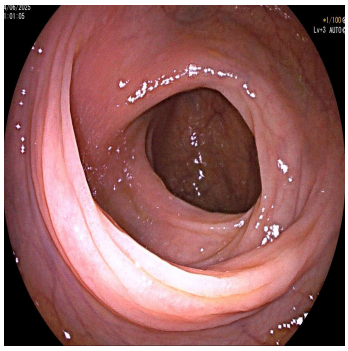

[17]

Signature

พญ.เขมิสรา ฤกษ์สุดแสน

Reported by EndoCAPTURE