



โรงพยาบาลเลย

32/1 ถ.มลิวรรณ หมู่ 1 ตำบล/แขวง กุดป่อง อำเภอ/เขต เมืองเลย จังหวัด
เลย 42000

HN : 0690674

Name : นายล้าภู สายคำเอื้อง

Gender : ชาย

Age : 59 ปี

Operation Date : 14-06-2568 (14:29:13)

โครงการคัดกรองมะเร็งลำไส้ (Colonoscopy Screening)
Screening Report (Colonoscopy)

ENDOSCOPIST

นพปฐมพงษ์ ตั้งจิตธรรม

ASSISTANTS

N/A

ATTENDENT

PATIENT IN: 14:29:08

OPERATION TIME : 14:29:13 - 14:57:10 (27
Minutes)

WITHDRAWAL TIME :

INSERTION TIME :

PLACE :

ENDOSCOPE USED : medica SN 00000 [medica]

BRIEF HISTORY :

INDICATION : Fit Positive

ANESTHESIA : N/A

MEDICATION : N/A

Boston Bowel Prep Score : -

BOWEL PREPARATION : Good

TECHNIQUE : None

FINDINGS:

Anal canal: Normal

Rectum: Normal

Sigmoid Colon: Normal

Descending Colon: NICE2 polyp at 50cm AV

Splenic flexure: Normal

Transverse Colon: Normal

Hepatic flexure: Normal

Ascending Colon: Normal

Appendiceal Orifice: Normal

Cecum: Normal

Terminal ileum: Normal

POST-DIAGNOSTIC

K635 Colonic polyp

PROCEDURE

4523 Colonoscopy

4542 Polypectomy

Polypectomy with Hot snare

COMPLICATION : None Complication

ESTIMATED BLOOD LOSS : N/A

BLOOD TRANSFUSION : N/A

PLAN : N/A



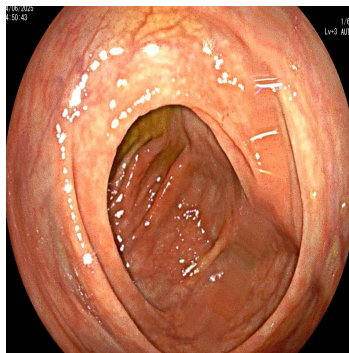

[1]Cecum



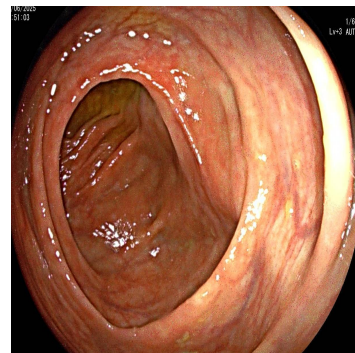

[2]Ascending Colon



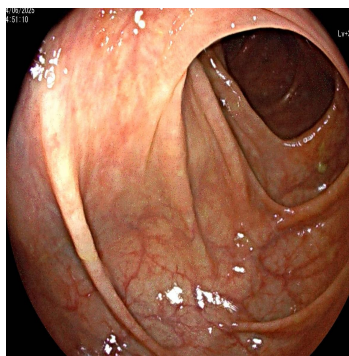

[3]Ascending Colon



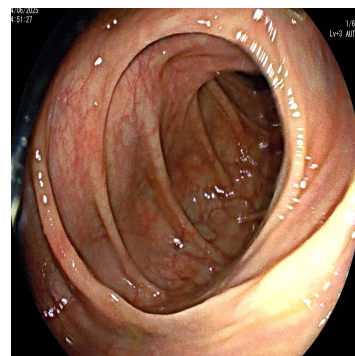

[4]Hepatic flexure



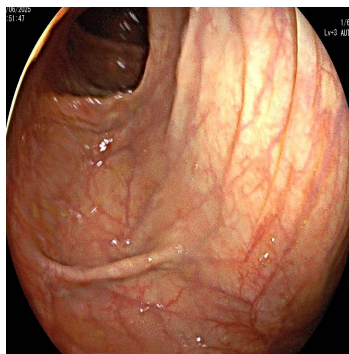

[5]Transverse Colon



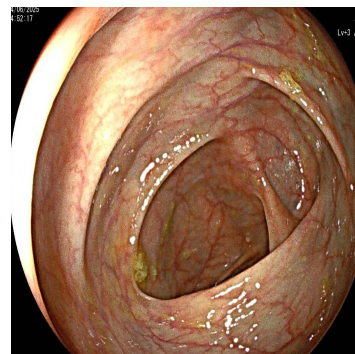

[6]Transverse Colon



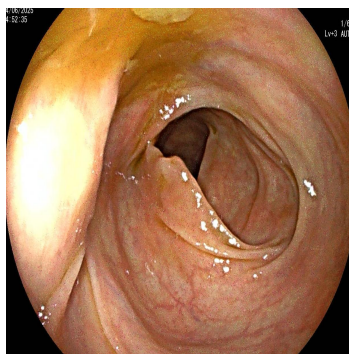

[7]Transverse Colon



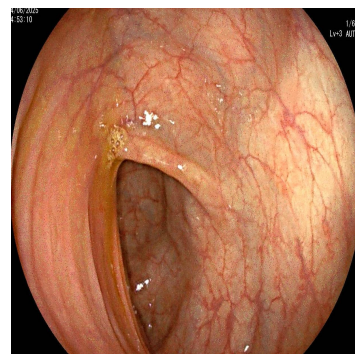

[8]Splenic flexure

Signature

นพปฐมพงษ์ ตั้งจิตธรรม

Reported by EndoCAPTURE



โรงพยาบาลเลย

32/1 ถ.มลิวรรณ หมู่ 1 ตำบล/แขวง กุดป่อง อำเภอ/เขต เมืองเลย จังหวัด
เลย 42000

HN : 0690674

Name : นายล้าภู สายคำเอื้อง

Gender : ชาย

Age : 59 ปี

Operation Date : 14-06-2568 (14:29:13)

โครงการคัดกรองมะเร็งลำไส้ (Colonoscopy Screening)
Screening Report (Colonoscopy)



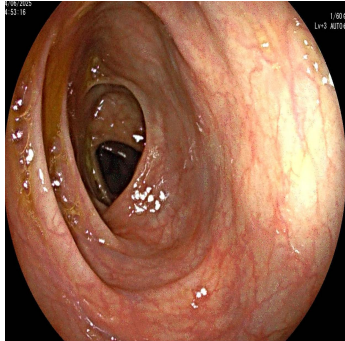

[9] Descending Colon



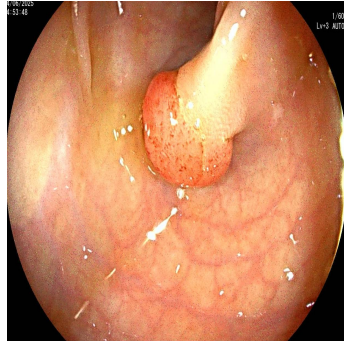

[10] Descending Colon



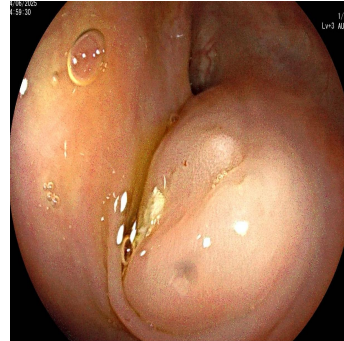

[11] Descending Colon



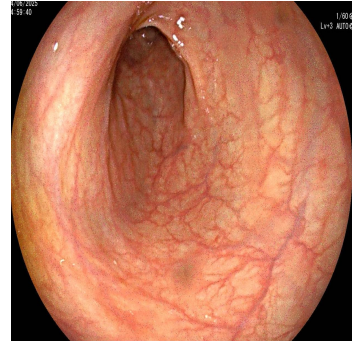

[12] Descending Colon



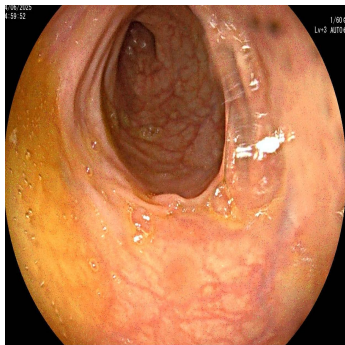

[13] Sigmoid Colon



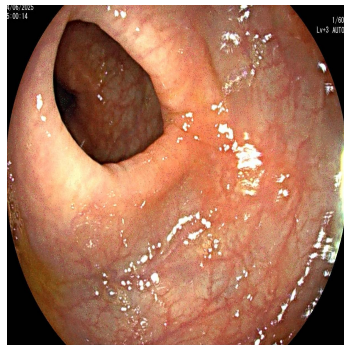

[14] Sigmoid Colon



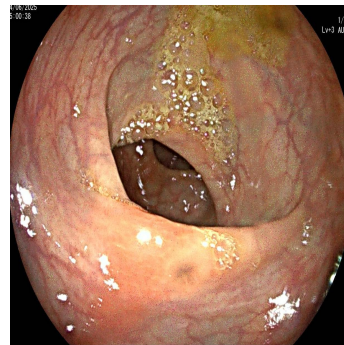

[15] Rectum



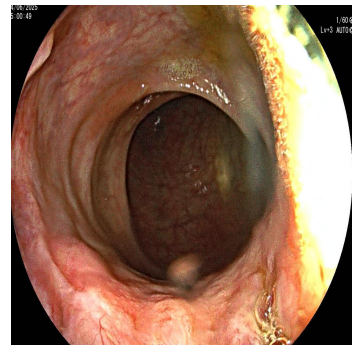

[16] Anal canal

Signature

นพปฐมพงษ์ ตั้งจิตธรรม

Reported by EndoCAPTURE