



โรงพยาบาลเลย

32/1 ถ.มลิวรรณ หมู่ 1 ตำบล/แขวง กุดป่อง อำเภอ/เขต เมืองเลย จังหวัด
เลย 42000

HN : 0690677

Name : นายอุทาน ตันทอง

Gender : ชาย

Age : 53 ปี

Operation Date : 14-06-2568 (15:27:34)

โครงการคัดกรองมะเร็งลำไส้ (Colonoscopy Screening)

Screening Report (Colonoscopy)

ENDOSCOPIST

พ.ญ.สุชาวดี ไตรภักษกุล

ASSISTANTS

N/A

ATTENDENT

PATIENT IN: 15:27:34

OPERATION TIME : 15:27:34 - 15:37:14 (9 Minutes)

WITHDRAWAL TIME :

INSERTION TIME :

PLACE :

ENDOSCOPE USED : medica SN 00000 [medica]

BRIEF HISTORY :

INDICATION :

ANESTHESIA : N/A

MEDICATION : N/A

Boston Bowel Prep Score : -

BOWEL PREPARATION : Fair

TECHNIQUE : None

FINDINGS:

Anal canal:

Normal

Rectum:

Normal

Sigmoid Colon:

diverticulosis, no
complication

Descending Colon:

Normal

Splenic flexure:

Normal

Transverse Colon:

Normal

Hepatic flexure:

Normal

Ascending Colon:

Normal

Appendiceal Orifice:

Normal

Cecum:

Normal

Terminal ileum:

N/A

POST-DIAGNOSTIC

K573 Diverticulitis/Diverticulosis/Diverticulum

PROCEDURE

None Other Procedure

COMPLICATION : No Immediate Complication

ESTIMATED BLOOD LOSS : N/A

BLOOD TRANSFUSION : N/A

PLAN : N/A



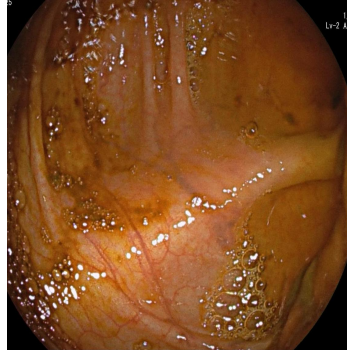

[1]Cecum



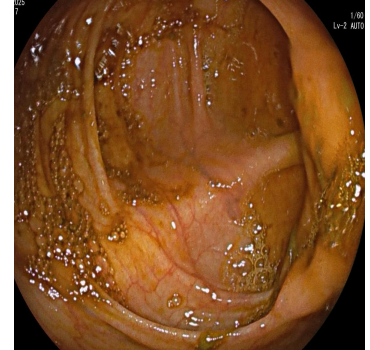

[2]Cecum



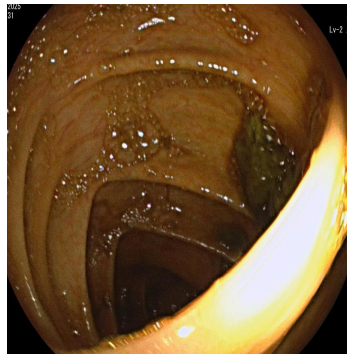

[3]Ascending Colon



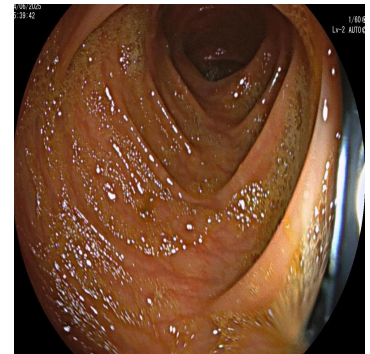

[4]Ascending Colon



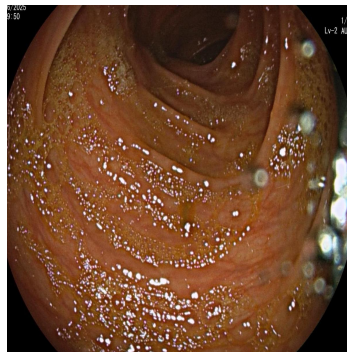

[5]Transverse Colon



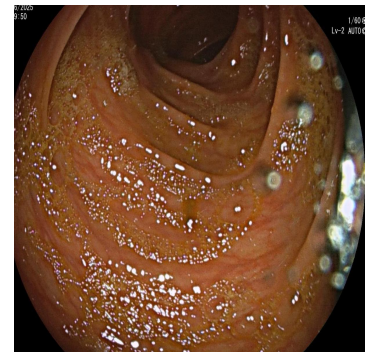

[6]Transverse Colon



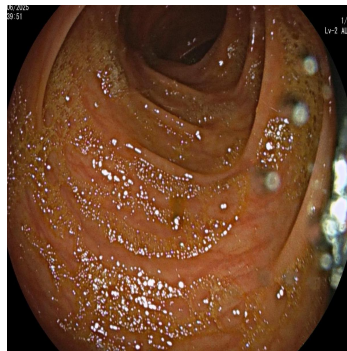

[7]Transverse Colon



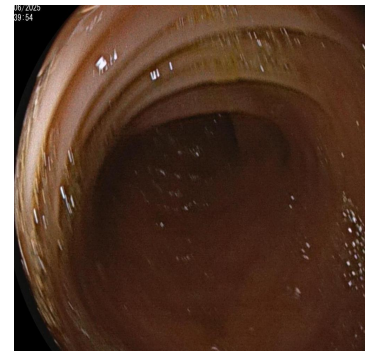

[8]Transverse Colon

Signature

พ.ญ.สุชาวดี ไตรภักษกุล

Reported by EndoCAPTURE



โรงพยาบาลเลย

32/1 ถ.มลิวรรณ หมู่ 1 ตำบล/แขวง กุดป่อง อำเภอ/เขต เมืองเลย จังหวัด
เลย 42000

HN : 0690677

Name : นายอูทาน ตันทอง

Gender : ชาย

Age : 53 ปี

Operation Date : 14-06-2568 (15:27:34)

โครงการคัดกรองมะเร็งลำไส้ (Colonoscopy Screening)
Screening Report (Colonoscopy)



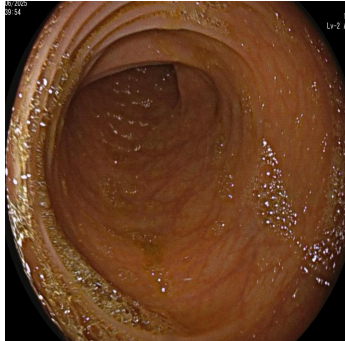

[9] Transverse Colon



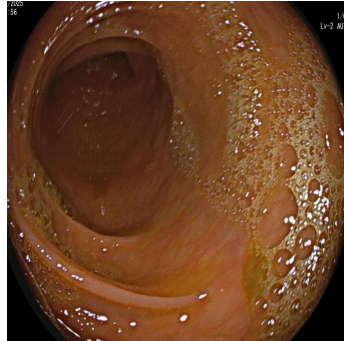

[10] Transverse Colon



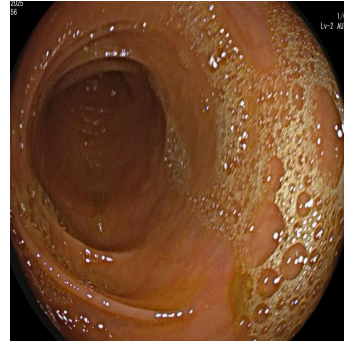

[11] Transverse Colon



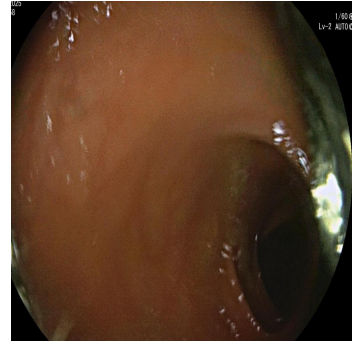

[12] Splenic flexure



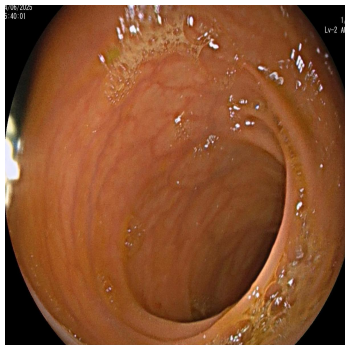

[13] Descending Colon



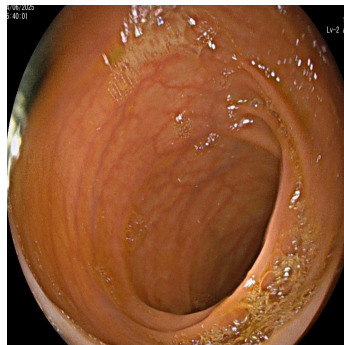

[14] Descending Colon



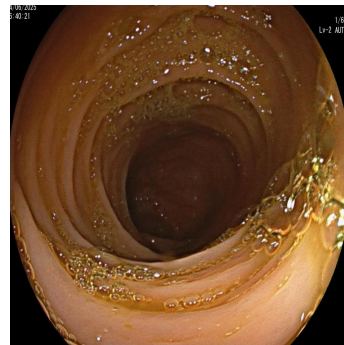

[15] Descending Colon



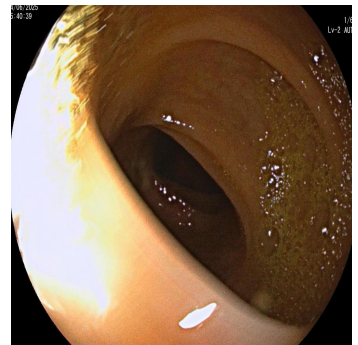

[16] Descending Colon



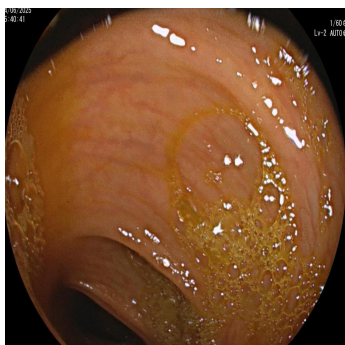

[17] Descending Colon



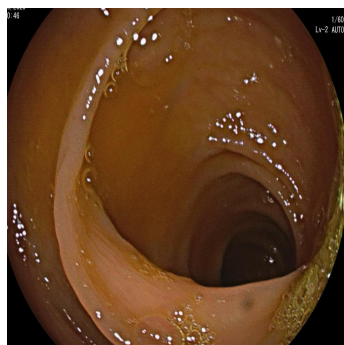

[18] Sigmoid Colon



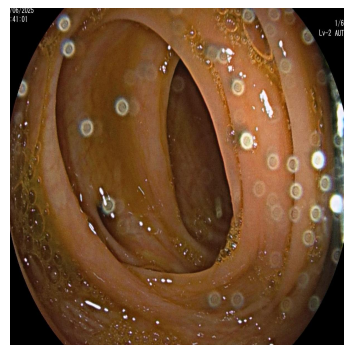

[19] Sigmoid Colon



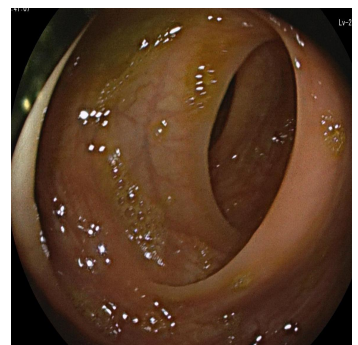

[20] Sigmoid Colon



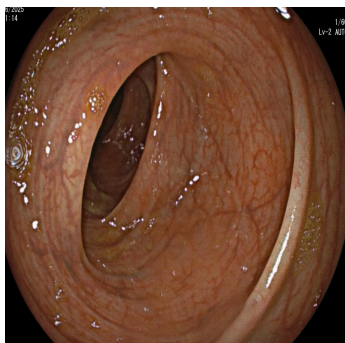

[21] Rectum



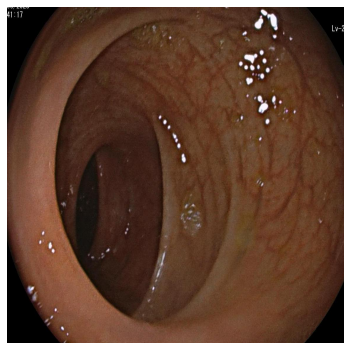

[22] Rectum

Signature

พ.ญ.สุชาวดี ไตรรักษาสุภา

Reported by EndoCAPTURE