



โรงพยาบาลเลย

32/1 ถ.มลิวรรณ หมู่ 1 ตำบล/แขวง กุดป่อง อำเภอ/เขต เมืองเลย จังหวัด  
เลย 42000

HN : 0690769

Name : นางหา บุตะหา

Gender : หญิง

Age : 59 ปี

Operation Date : 14-06-2568 (14:14:54)

## โครงการคัดกรองมะเร็งลำไส้ (Colonoscopy Screening)

### Screening Report (Colonoscopy)

#### ENDOSCOPIST

นพ.พิรพงษ์ อินทร์เภา

#### ASSISTANTS

N/A

#### ATTENDENT

PATIENT IN: 14:14:54

OPERATION TIME : 14:14:54 - 14:27:13 ( 12  
Minutes )

WITHDRAWAL TIME :

INSERTION TIME :

PLACE :

ENDOSCOPE USED : medica SN 00000 [medica]

BRIEF HISTORY : fit +

INDICATION : CRC screening

ANESTHESIA : N/A

MEDICATION : N/A

PRE-DIAGNOSTIC : fit +

Boston Bowel Prep Score : -

BOWEL PREPARATION : Good

TECHNIQUE : None

#### FINDINGS:

|                      |                                              |
|----------------------|----------------------------------------------|
| Anal canal:          | Normal                                       |
| Rectum:              | Normal                                       |
| Sigmoid Colon:       | Normal                                       |
| Descending Colon:    | Normal                                       |
| Splenic flexure:     | Normal                                       |
| Transverse Colon:    | sessile polyp 5 mm cold<br>snare polypectomy |
| Hepatic flexure:     | Normal                                       |
| Ascending Colon:     | Normal                                       |
| Appendiceal Orifice: | Normal                                       |
| Cecum:               | Normal                                       |
| Terminal ileum:      | N/A                                          |

#### POST-DIAGNOSTIC

K635 Colonic polyp

#### PROCEDURE

4523 Colonoscopy

4542 Polypectomy

Hemoclip 1 pcs.

COMPLICATION : None Complication

ESTIMATED BLOOD LOSS : N/A

BLOOD TRANSFUSION : N/A

PLAN : N/A



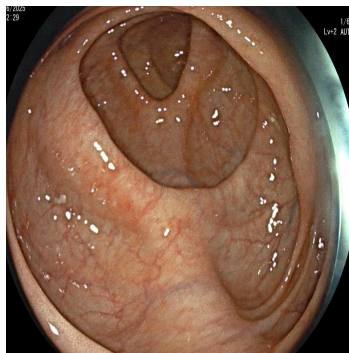

[1]



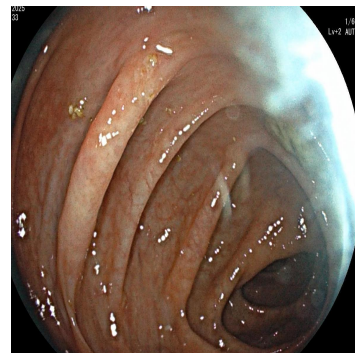

[2]



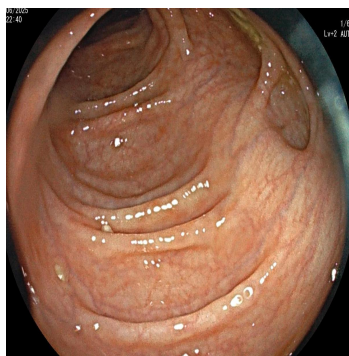

[3]



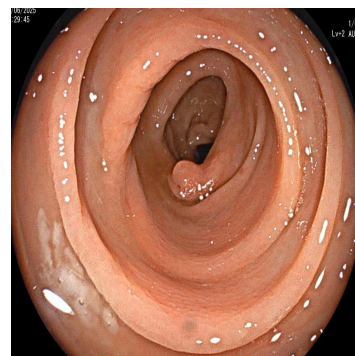

[4]



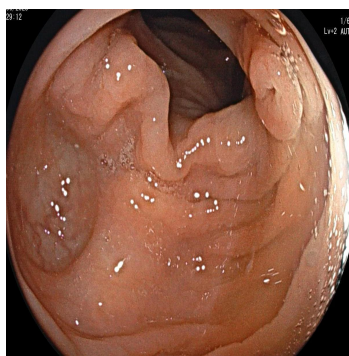

[5]



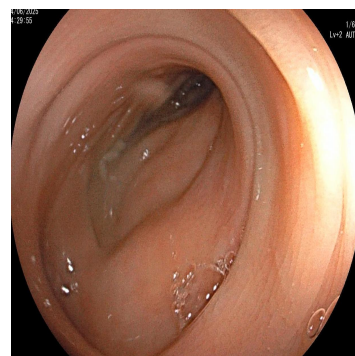

[6]



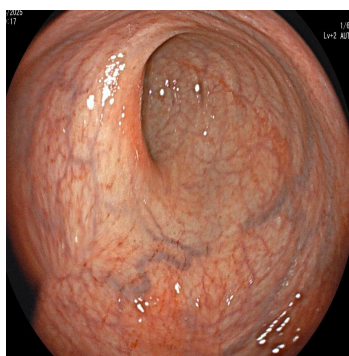

[7]



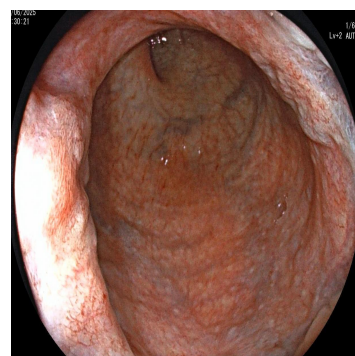

[8]

Signature

นพ.พิรพงษ์ อินทร์เภา

Reported by EndoCAPTURE