



โรงพยาบาลเลย

32/1 ถ.มลิวรรณ หมู่ 1 ตำบล/แขวง กุดป่อง อำเภอ/เขต เมืองเลย จังหวัด
เลย 42000

HN : 0690906

Name : นายทองมา จิกชาติ

Gender : ชาย

Age : 67 ปี

Operation Date : 15-06-2568 (12:49:20)

โครงการคัดกรองมะเร็งลำไส้ (Colonoscopy Screening)
Screening Report (Colonoscopy)

ENDOSCOPIST

พญ.สุพรรณ ทองปลิว

ASSISTANTS

N/A

ATTENDENT

PATIENT IN: 12:49:20

OPERATION TIME : 12:49:20 - 13:15:04 (25
Minutes)

WITHDRAWAL TIME :

INSERTION TIME :

PLACE : Station 1

ENDOSCOPE USED : medica SN 00000 [medica]

BRIEF HISTORY :

INDICATION : Fit Positive

ANESTHESIA : IV sedation

MEDICATION : N/A

Boston Bowel Prep Score : B (SUCCESS)

BOWEL PREPARATION : Good

TECHNIQUE : None

FINDINGS:

Anal canal:

Normal

Rectum:

Normal

Sigmoid Colon:

Normal

Descending Colon:

Normal

Splenic flexure:

Normal

Transverse Colon:

Sessile polyps size 0.1-0.2
cm, NICE I-II, Bx and
polypectomy with
hemoclip x 1

Hepatic flexure:

Normal

Ascending Colon:

Normal

Appendiceal Orifice:

Normal

Cecum:

Diverticulosis

Terminal ileum:

NA

POST-DIAGNOSTIC

Colonic polyp at transverse colon

Diverticulitis/Diverticulosis/Diverticulum at
cecum

PROCEDURE

4523 Colonoscopy

4525 Biopsy

4542 Polypectomy

Hemoclip 1 pcs.

SPECIMEN : transverse volon 1 Bottle

COMPLICATION : None Complication

ESTIMATED BLOOD LOSS : N/A

BLOOD TRANSFUSION : N/A

PLAN : N/A



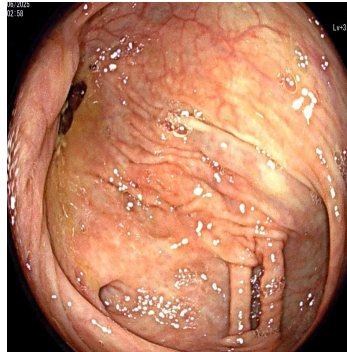

[1]Cecum



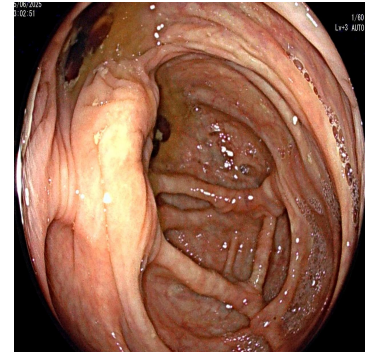

[2]Cecum



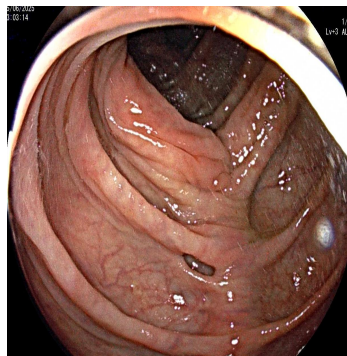

[3]Ascending Colon



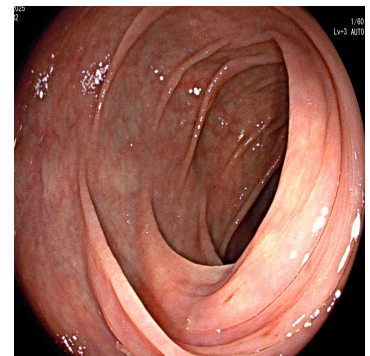

[4]Ascending Colon



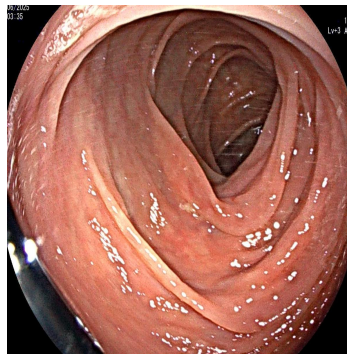

[5]Hepatic flexure



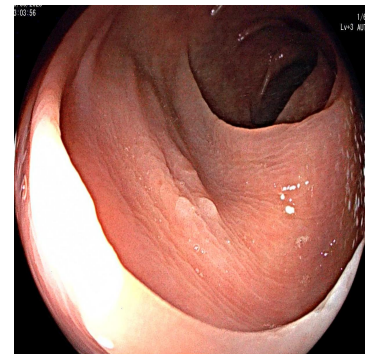

[6]Transverse Colon



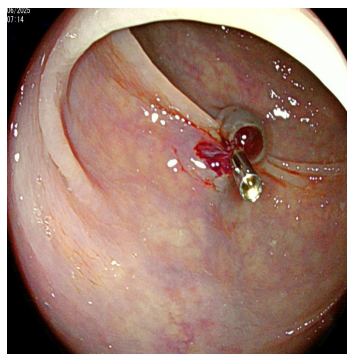

[7]Transverse Colon



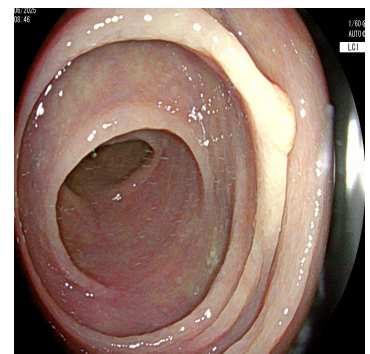

[8]Transverse Colon

Signature _____ พญ.สุพรรณ ทองปลิว

Reported by EndoCAPTURE



โรงพยาบาลเลย

32/1 ถ.มลิวรรณ หมู่ 1 ตำบล/แขวง กุดป่อง อำเภอ/เขต เมืองเลย จังหวัด
เลย 42000

HN : 0690906

Name : นายทองมา จิกชาติ

Gender : ชาย

Age : 67 ปี

Operation Date : 15-06-2568 (12:49:20)

โครงการคัดกรองมะเร็งลำไส้ (Colonoscopy Screening)

Screening Report (Colonoscopy)



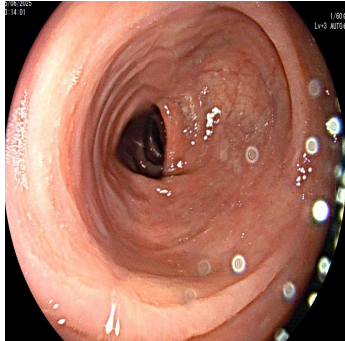

[9] Transverse Colon



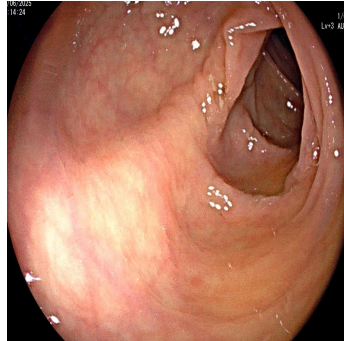

[10] Splenic flexure



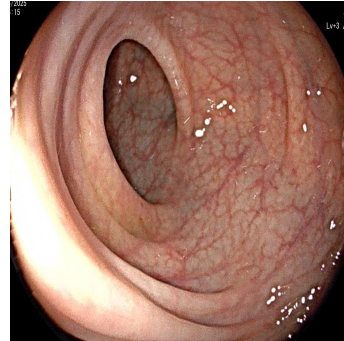

[11] Descending Colon



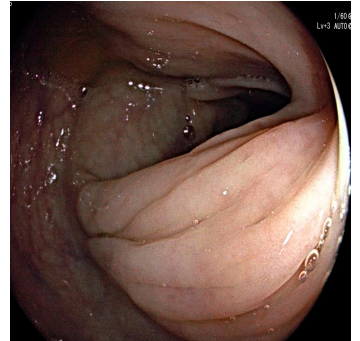

[12] Sigmoid Colon



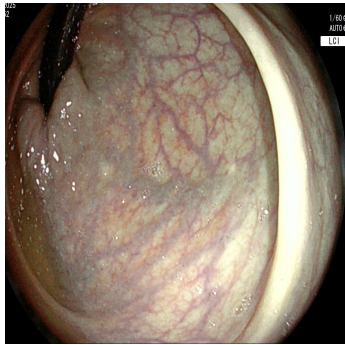

[13] Rectum



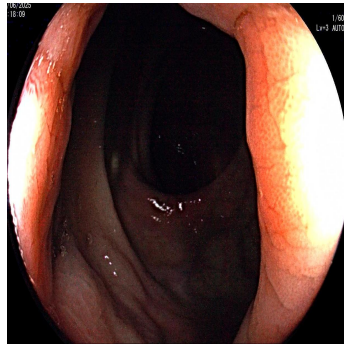

[14] Anal canal

Signature _____ พญ.สุพรรณ ทองปลิว

Reported by EndoCAPTURE