



โรงพยาบาลเลย

32/1 ถ.มลิวรรณ หมู่ 1 ตำบล/แขวง กุดป่อง อำเภอ/เขต เมืองเลย จังหวัด
เลย 42000

HN : 0690915

Name : นายพาส พละพา

Gender : ชาย

Age : 64 ปี

Operation Date : 15-06-2568 (09:14:20)

โครงการคัดกรองมะเร็งลำไส้ (Colonoscopy Screening)

Screening Report (Colonoscopy)

ENDOSCOPIST

นพ.กฤตยา อุ้วีเชียส

ASSISTANTS

N/A

ATTENDENT

PATIENT IN: 09:14:20

OPERATION TIME : 09:14:20 - 09:26:35 (12
Minutes)

WITHDRAWAL TIME :

INSERTION TIME :

PLACE :

ENDOSCOPE USED : medica SN 00000 [medica]

BRIEF HISTORY : คัดกรองมะเร็งลำไส้ใหญ่

INDICATION : Fit Positive

ANESTHESIA : MAC

MEDICATION : N/A

PRE-DIAGNOSTIC : None Pre-Diagnosis

Boston Bowel Prep Score : A (SUCCESS)

BOWEL PREPARATION : Good

TECHNIQUE : None

FINDINGS:

Anal canal:	Normal
Rectum:	Normal
Sigmoid Colon:	Normal
Descending Colon:	Normal
Splenic flexure:	Normal
Transverse Colon:	Normal
Hepatic flexure:	Normal
Ascending Colon:	polyp*2
Appendiceal Orifice:	Normal
Cecum:	Diverticulum
Terminal ileum:	Normal

POST-DIAGNOSTIC

K635 Colonic polyp

K573 Diverticulitis/Diverticulosis/Diverticulum

PROCEDURE

4523 Colonoscopy

Polyectomy with Hot snare

COMPLICATION : No Immediate Complication

ESTIMATED BLOOD LOSS : N/A

BLOOD TRANSFUSION : N/A

PLAN : N/A



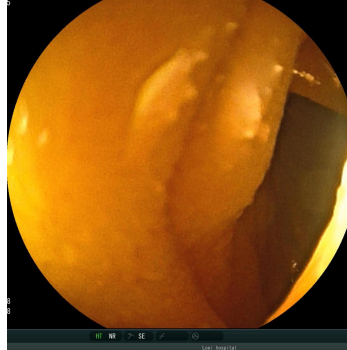

[1]Terminal ileum



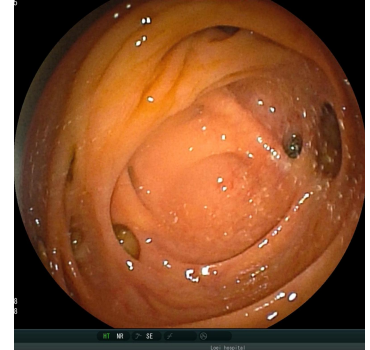

[2]Cecum



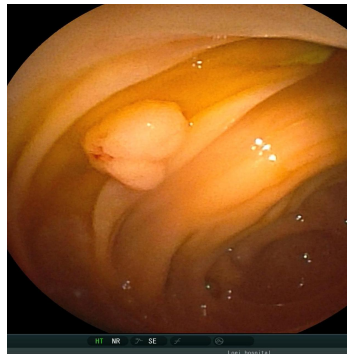

[3]Ascending Colon



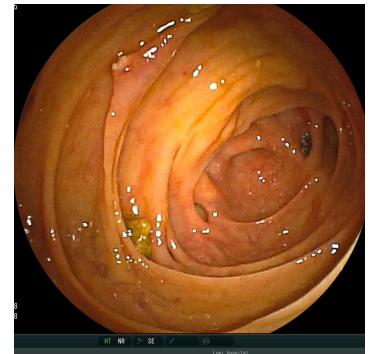

[4]Ascending Colon



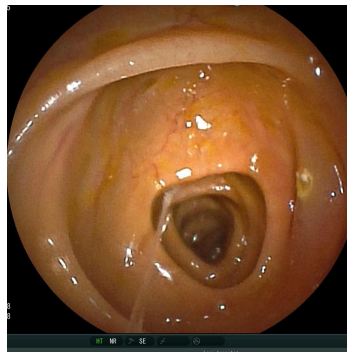

[5]Transverse Colon



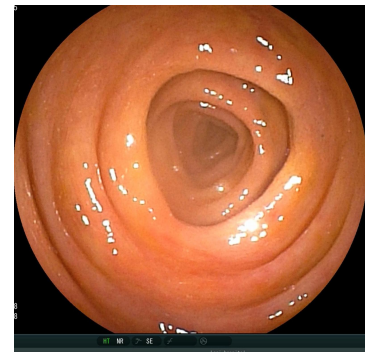

[6]Transverse Colon



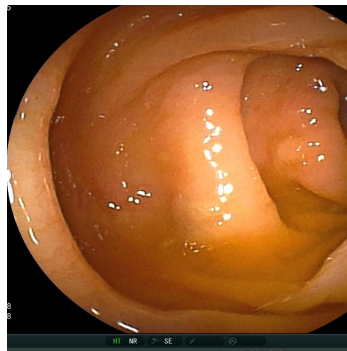

[7]Sigmoid Colon



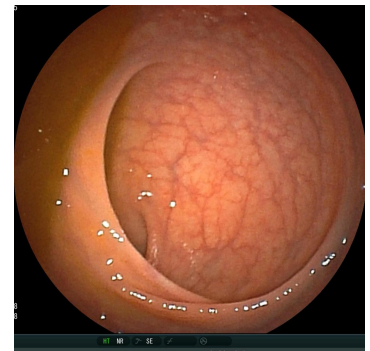

[8]

Signature _____ นพ.กฤตยา อุ้วีเชียส

Reported by EndoCAPTURE