



โรงพยาบาลเลย

32/1 ถ.มลิวรรณ หมู่ 1 ตำบล/แขวง กุดป่อง อำเภอ/เขต เมืองเลย จังหวัด
เลย 42000

HN : 0690918

Name : นายบรรลุ นิลอ้วน

Gender : ชาย

Age : 63 ปี

Operation Date : 15-06-2568 (08:44:33)

โครงการคัดกรองมะเร็งลำไส้ (Colonoscopy Screening)
Screening Report (Colonoscopy)

ENDOSCOPIST

นพ.พิรพงษ์ อินทร์เลา

ASSISTANTS

N/A

ATTENDENT

PATIENT IN: 08:44:33

OPERATION TIME : 08:44:33 - 08:54:35 (10
Minutes)

WITHDRAWAL TIME :

INSERTION TIME :

PLACE :

ENDOSCOPE USED : medica SN 00000 [medica]

BRIEF HISTORY : fit +

INDICATION : CRC screening

ANESTHESIA : N/A

MEDICATION : N/A

PRE-DIAGNOSTIC : fit +

Boston Bowel Prep Score : -

BOWEL PREPARATION : Good

TECHNIQUE : None

FINDINGS:

Anal canal:	Normal
Rectum:	Normal
Sigmoid Colon:	Normal
Descending Colon:	Normal
Splenic flexure:	Normal
Transverse Colon:	Normal
Hepatic flexure:	Normal
Ascending Colon:	Normal
Appendiceal Orifice:	Normal
Cecum:	Normal
Terminal ileum:	N/A

POST-DIAGNOSTIC

Normal Colonoscopy

PROCEDURE

4523 Colonoscopy

COMPLICATION : None Complication

ESTIMATED BLOOD LOSS : N/A

BLOOD TRANSFUSION : N/A

PLAN : N/A



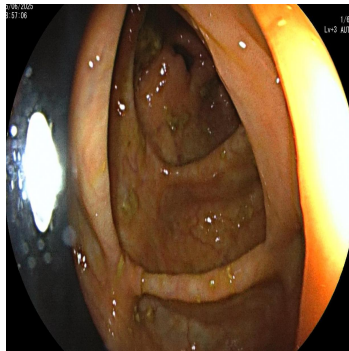

[1]Cecum



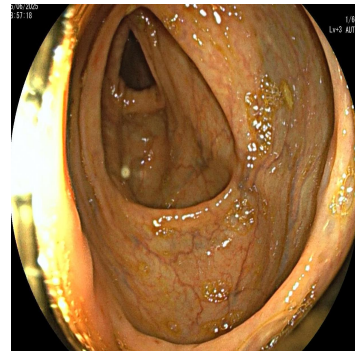

[2]Ascending Colon



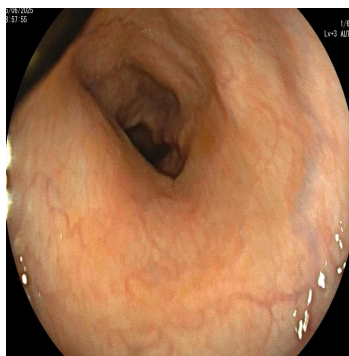

[3]Transverse Colon



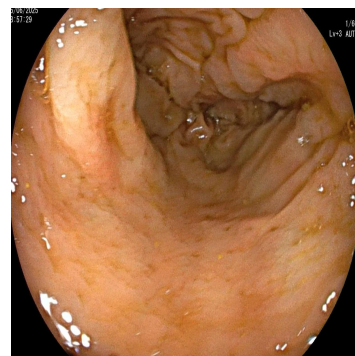

[4]Descending Colon



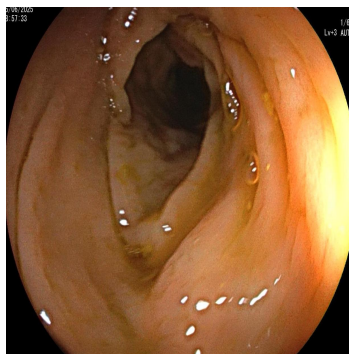

[5]Descending Colon



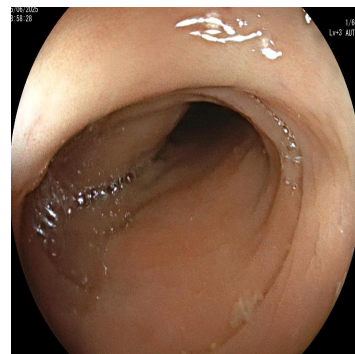

[6]Sigmoid Colon



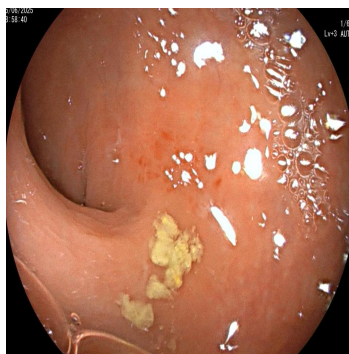

[7]Sigmoid Colon



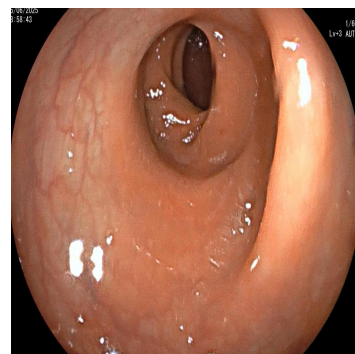

[8]Rectum

Signature

นพ.พิรพงษ์ อินทร์เลา

Reported by EndoCAPTURE