



โรงพยาบาลเลย

32/1 ถ.มลิวรรณ หมู่ 1 ตำบล/แขวง กุดป่อง อำเภอ/เขต เมืองเลย จังหวัด  
เลย 42000

HN : 0690929

Name : นายสุสันต์ ประเสริฐสุด

Gender : ชาย

Age : 55 ปี

Operation Date : 15-06-2568 (09:39:43)

## โครงการคัดกรองมะเร็งลำไส้ (Colonoscopy Screening) Screening Report (Colonoscopy)

### ENDOSCOPIST

นพ.สามารถ ภูวไพริศริตา

### ASSISTANTS

N/A

### ATTENDENT

PATIENT IN: 09:39:43

OPERATION TIME : 09:39:43 - 09:53:03 ( 13  
Minutes )

WITHDRAWAL TIME :

INSERTION TIME :

PLACE : Station 1

ENDOSCOPE USED : medica SN 00000 [medica]

BRIEF HISTORY : CRC screening

INDICATION : CRC screening

ANESTHESIA : IV sedation

MEDICATION : Fentanyl 50 mcg.  
Propofol

PRE-DIAGNOSTIC : CRC screening

Boston Bowel Prep Score : B (SUCCESS)

BOWEL PREPARATION : Excellent PEG 3000

TECHNIQUE : None

### FINDINGS:

Anal canal:

Normal

Rectum:

sessile polyp NICE II 0.2  
cm at 40 and 25 cm from  
AV --> CSP

Sigmoid Colon:

two sessile polyp NICE II  
0.2 cm lower rectum -->  
Bx

Descending Colon:

Few diverticula

Splenic flexure:

Few diverticula

Transverse Colon:

Few diverticula

Hepatic flexure:

Few diverticula

Ascending Colon:

Few diverticula

Appendiceal Orifice:

Normal

Cecum:

Multiple diverticula

Terminal ileum:

Normal

### POST-DIAGNOSTIC

K635 Colonic polyp

K621 Rectal polyp

K573 Diverticulitis/Diverticulosis/Diverticulum

### PROCEDURE

Polypectomy with Cold snare 4525 Biopsy

SPECIMEN : polyp at S-Colon x2 polyps polyp at  
rectum x1 (total 2 bottles) 2 Bottle

COMPLICATION : No Immediate Complication

ESTIMATED BLOOD LOSS : N/A

BLOOD TRANSFUSION : N/A

PLAN : N/A



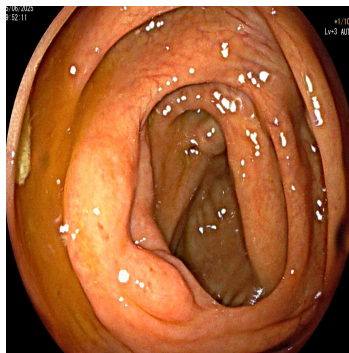

[1]



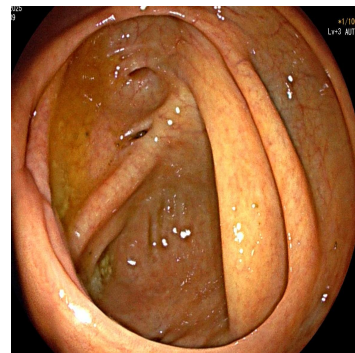

[2]



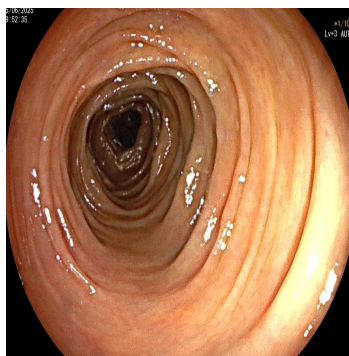

[3]



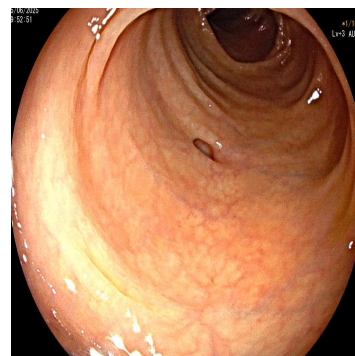

[4]



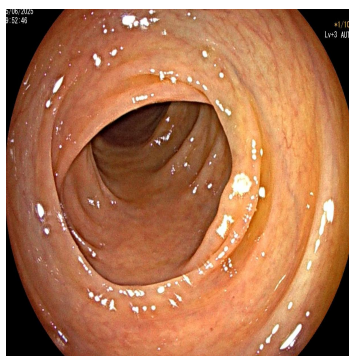

[5]



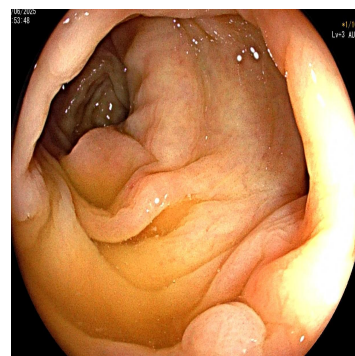

[6]



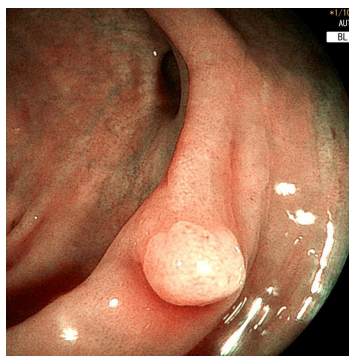

[7]



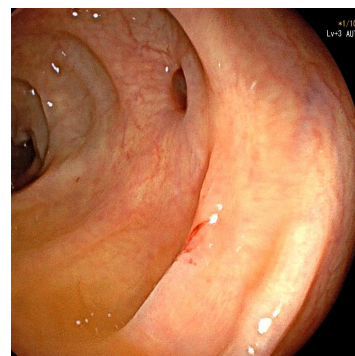

[8]

Signature

นพ.สามารถ ภูวไพริศริตา

Reported by EndoCAPTURE



โรงพยาบาลเลย

32/1 ถ.มลิวรรณ หมู่ 1 ตำบล/แขวง กุดป่อง อำเภอ/เขต เมืองเลย จังหวัด  
เลย 42000

HN : 0690929

Name : นายสุขสันต์ ประเสริฐสุด

Gender : ชาย

Age : 55 ปี

Operation Date : 15-06-2568 (09:39:43)

## โครงการคัดกรองมะเร็งลำไส้ (Colonoscopy Screening)

### Screening Report (Colonoscopy)



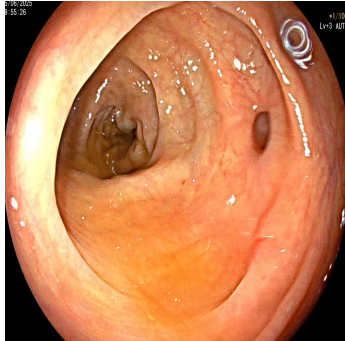

[9]



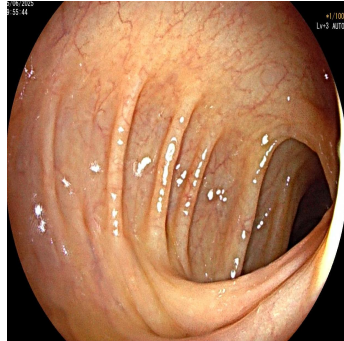

[10]



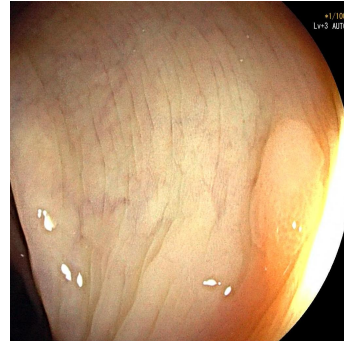

[11]



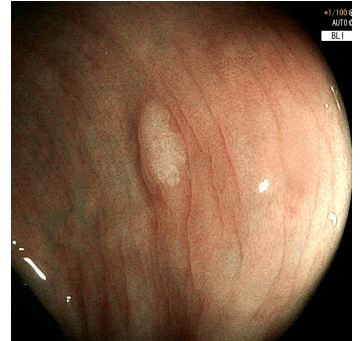

[12]



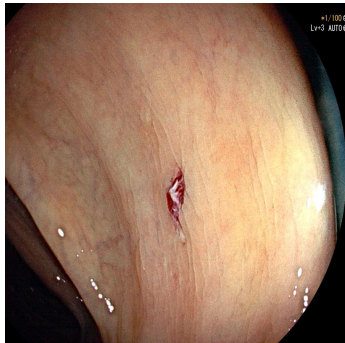

[13]



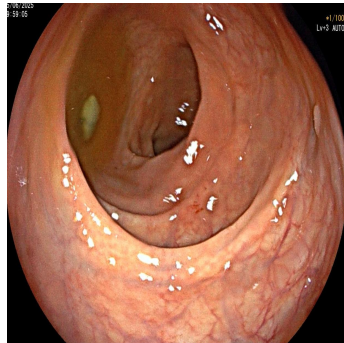

[14]



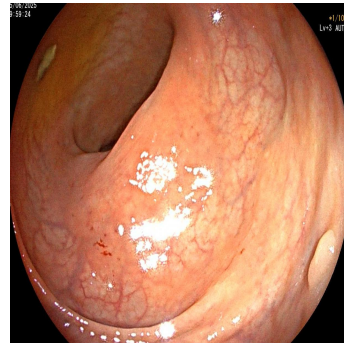

[15]



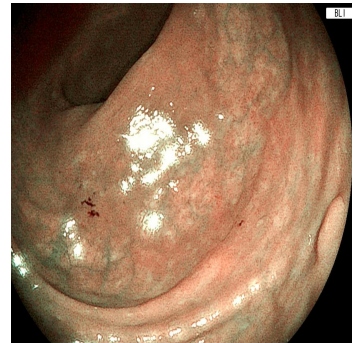

[16]



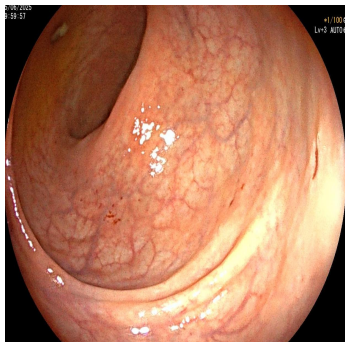

[17]

Signature

*Sam Sorn*

นพ.สามารถ ภูวไพริศิตา

Reported by EndoCAPTURE