



โรงพยาบาลเลย

32/1 ถ.มลิวรรณ หมู่ 1 ตำบล/แขวง กุดป่อง อำเภอ/เขต เมืองเลย จังหวัด
เลย 42000

HN : 0690931

Name : นายทีก จันทิหล้า

Gender : ชาย

Age : 73 ปี

Operation Date : 15-06-2568 (11:06:53)

โครงการคัดกรองมะเร็งลำไส้ (Colonoscopy Screening) Screening Report (Colonoscopy)

ENDOSCOPIST

นพ.สามารถ ภูพรศิริศา

ASSISTANTS

N/A

ATTENDENT

PATIENT IN: 11:06:53

OPERATION TIME : 11:06:53 - 12:31:45 (84
Minutes)

WITHDRAWAL TIME :

INSERTION TIME :

PLACE : Station 1

ENDOSCOPE USED : medica SN 00000 [medica]

BRIEF HISTORY : CRC screening

INDICATION : CRC screening

CRC screening

ANESTHESIA : IV sedation

MEDICATION : Fentanyl 50 mcg.
Propofol

PRE-DIAGNOSTIC : CRC screening

Boston Bowel Prep Score : B (SUCCESS)

BOWEL PREPARATION : Excellent PEG 3000

TECHNIQUE : None

FINDINGS:

Anal canal:

Normal

Rectum:

Sessile polyp 2 cm with
chicken skin sign (R/O
malignant polyp) --->
piecemeal EMR with clip x
5 + Tattooing with
methylene blue two side
just distal to lesion

Sigmoid Colon:

Sessile polyp 1.5 cm with
chicken skin sign (R/O
malignant polyp) at 20
cm from AV ---> EMR with
clip x 6 + Tattooing with
methylene blue two side
just distal to lesion

Descending Colon:

Two sessile polyp 0.2-0.3
cm NICE II at 50 cm from
AV---> CSP

Splenic flexure:

Normal

Transverse Colon:

Normal

Hepatic flexure:

sessile polyp 0.3 cm NICE
II 60 cm from AV---> CSP

Ascending Colon:

Normal

Appendiceal Orifice:

Normal

Cecum:

Normal

Terminal ileum:

Normal

POST-DIAGNOSTIC

K635 Colonic polyp

K621 Rectal polyp

PROCEDURE

4836 EMR

Polypectomy with Cold snare Hemoclip 11 pcs.

SPECIMEN : polyp at Hepatic flexure x 1, polyp at
descending x2, polyp at rectosigmoid(20 cm) x1,
polyp at upper rectum (10 cm) x 11, total 4 bottles
4 Bottle

COMPLICATION : No Immediate Complication

ESTIMATED BLOOD LOSS : N/A

BLOOD TRANSFUSION : N/A

PLAN : N/A



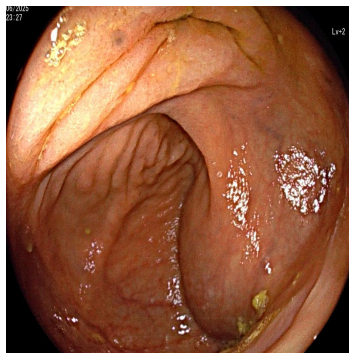

[1]



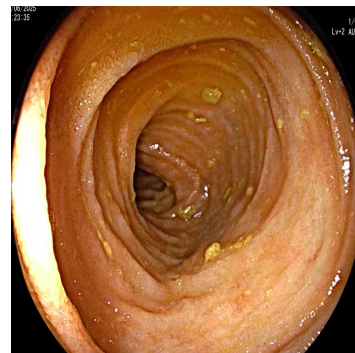

[2]



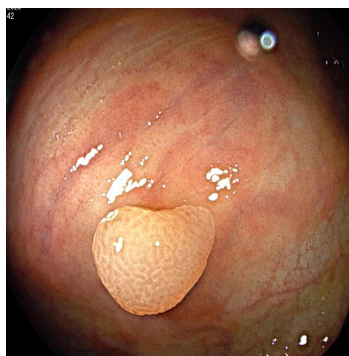

[3]



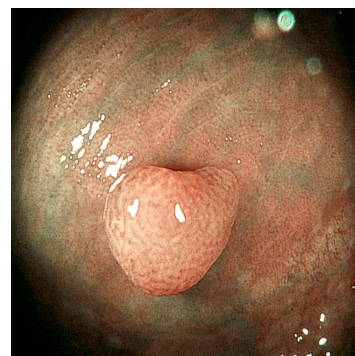

[4]



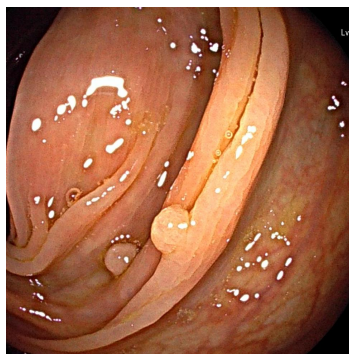

[5]



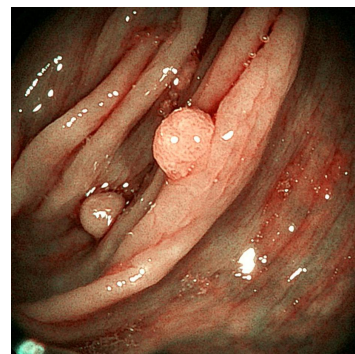

[6]



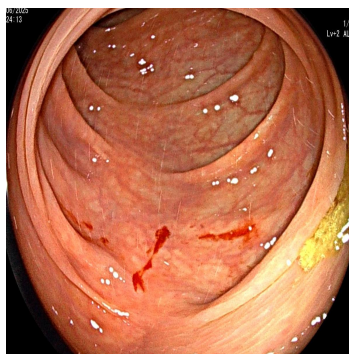

[7]



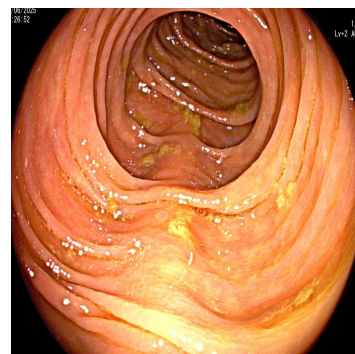

[8]

Signature

นพ.สามารถ ภูพรศิริศา

Reported by EndoCAPTURE



โรงพยาบาลเลย

32/1 ถ.มลิวรรณ หมู่ 1 ตำบล/แขวง กุดป่อง อำเภอ/เขต เมืองเลย จังหวัด
เลย 42000

HN : 0690931

Name : นายทีก จันทิหล้า

Gender : ชาย

Age : 73 ปี

Operation Date : 15-06-2568 (11:06:53)

โครงการคัดกรองมะเร็งลำไส้ (Colonoscopy Screening)
Screening Report (Colonoscopy)



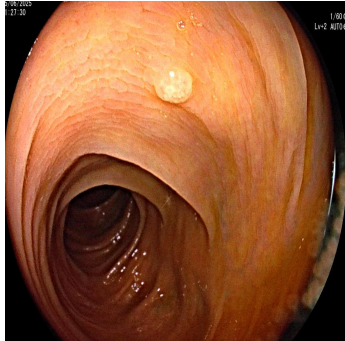

[9]



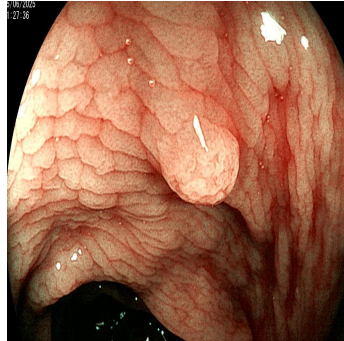

[10]



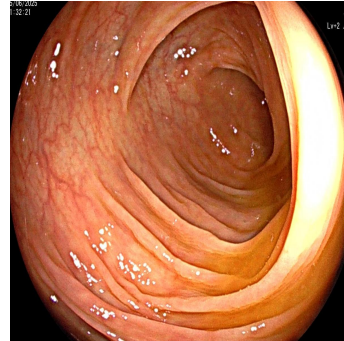

[11]



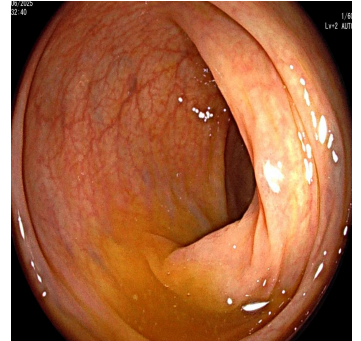

[12]



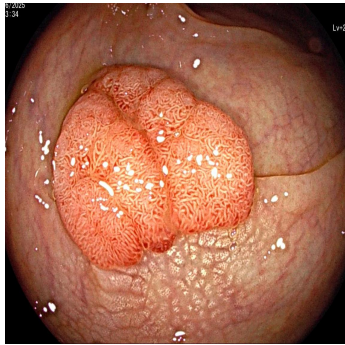

[13]



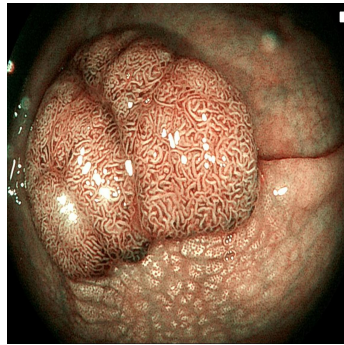

[14]



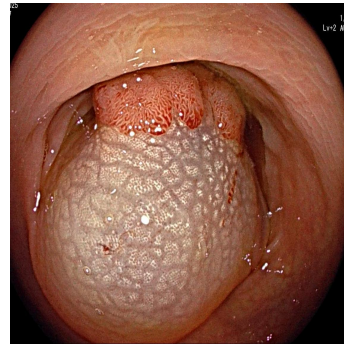

[15]



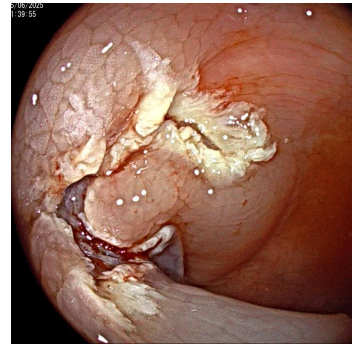

[16]



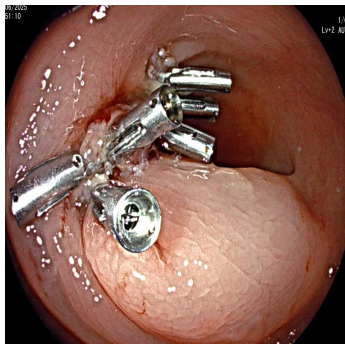

[17]



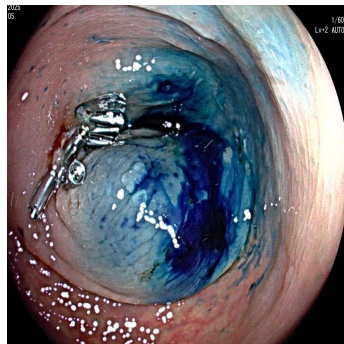

[18]



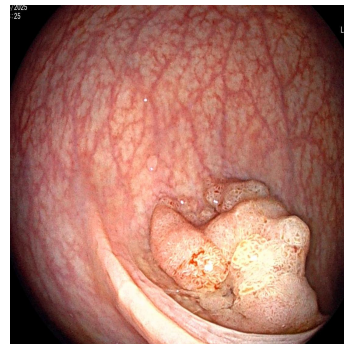

[19]



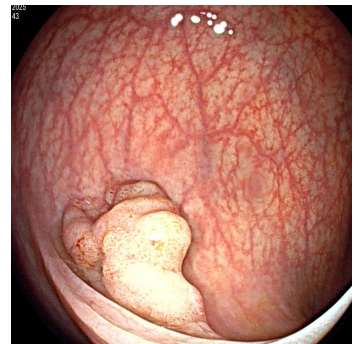

[20]



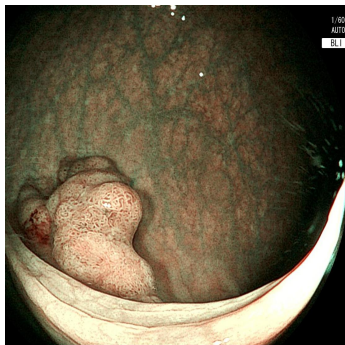

[21]



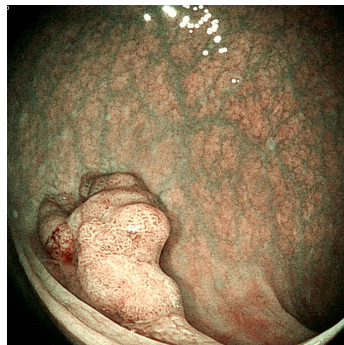

[22]



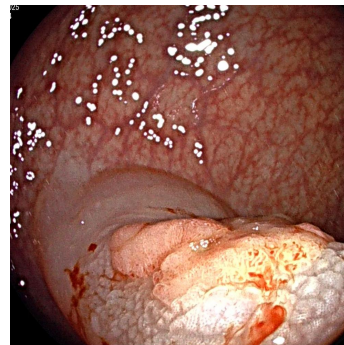

[23]



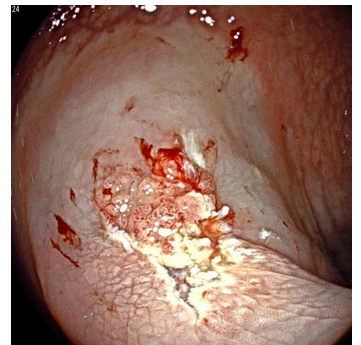

[24]

Signature

Sam Sam

พว.สามารถ ภูวไพริศริตา

Reported by EndoCAPTURE





โรงพยาบาลเลย

32/1 ถ.มลิวรรณ หมู่ 1 ตำบล/แขวง กุดป่อง อำเภอ/เขต เมืองเลย จังหวัด
เลย 42000

HN : 0690931

Name : นายทีก จันทิหล้า

Gender : ชาย

Age : 73 ปี

Operation Date : 15-06-2568 (11:06:53)

โครงการคัดกรองมะเร็งลำไส้ (Colonoscopy Screening)

Screening Report (Colonoscopy)



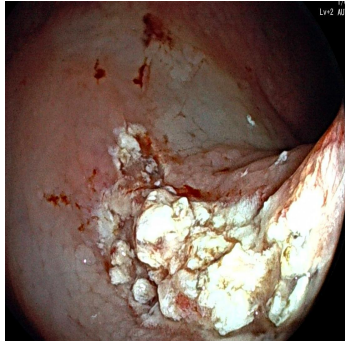

[25]



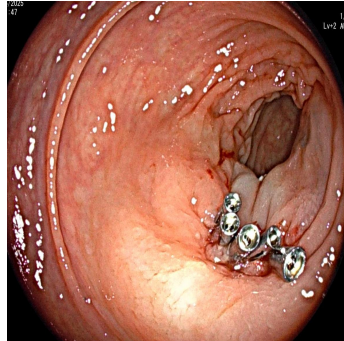

[26]



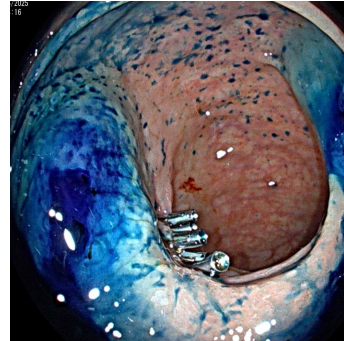

[27]



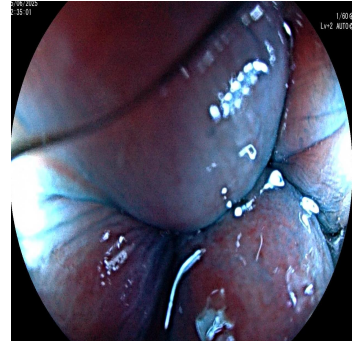

[28]

Signature

Sam Sornw...

นพ.สามารถ ภูวไพริศริศา

Reported by EndoCAPTURE