



โรงพยาบาลเลย

32/1 ถ.มลิวรรณ หมู่ 1 ตำบล/แขวง กุดป่อง อำเภอ/เขต เมืองเลย จังหวัด
เลย 42000

HN : 0690937

Name : นายบรรจง แพทกลาง

Gender : ชาย

Age : 66 ปี

Operation Date : 15-06-2568 (09:10:51)

โครงการคัดกรองมะเร็งลำไส้ (Colonoscopy Screening)

Screening Report (Colonoscopy)

ENDOSCOPIST

นพ.สามารถ ภูวไพริศริศา

ASSISTANTS

N/A

ATTENDENT

PATIENT IN: 09:10:51

OPERATION TIME : 09:10:51 - 09:32:53 (22
Minutes)

WITHDRAWAL TIME :

INSERTION TIME :

PLACE : Station 1

ENDOSCOPE USED : medica SN 00000 [medica]

BRIEF HISTORY : CRC screening

INDICATION : CRC screening

CRC screening

ANESTHESIA : IV sedation

MEDICATION : Fentanyl 50 mcg.
Propofol

PRE-DIAGNOSTIC : CRC screening

Boston Bowel Prep Score : B (SUCCESS)

BOWEL PREPARATION : Excellent PEG 3000

TECHNIQUE : None

FINDINGS:

Anal canal:

Normal

Rectum:

Normal

Sigmoid Colon:

Two sessile polyp 0.2-0.3
cm NICE II--> CSP with
clip

Descending Colon:

Normal

Splenic flexure:

Normal

Transverse Colon:

Normal

Hepatic flexure:

Sessile polyp 0.2 cm NICE
II--> Bx

Ascending Colon:

Two sessile polyp 0.2-0.3
cm NICE II--> CSP

Appendiceal Orifice:

Normal

Cecum:

Normal

Terminal ileum:

Normal

POST-DIAGNOSTIC

K635 Colonic polyp

PROCEDURE

4542 Polypectomy

4525 Biopsy

Hemoclip 2 pcs.

SPECIMEN : polyp at A-colon x2 polyps, polyp at
H-colon x1 polyp, polyp at S-colon x 2 polyps (total 3
bottle) 3 Bottle

COMPLICATION : None Complication

ESTIMATED BLOOD LOSS : N/A

BLOOD TRANSFUSION : N/A

PLAN : N/A



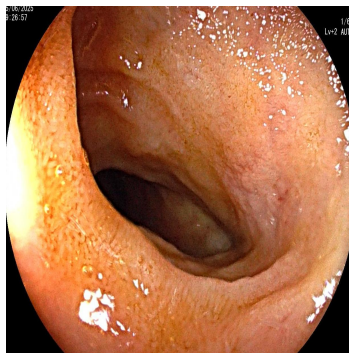

[1]



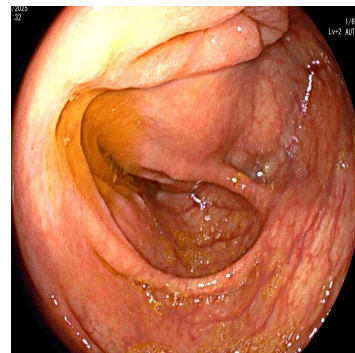

[2]



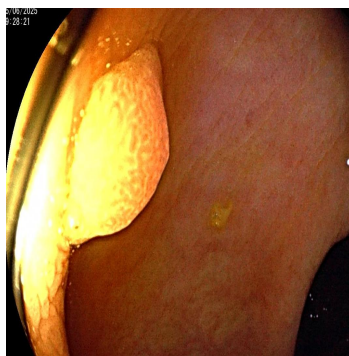

[3]



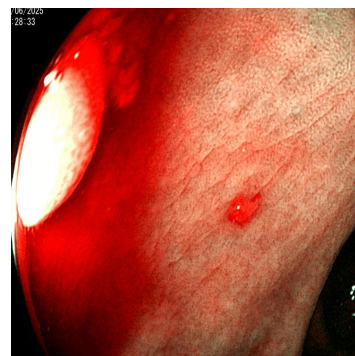

[4]



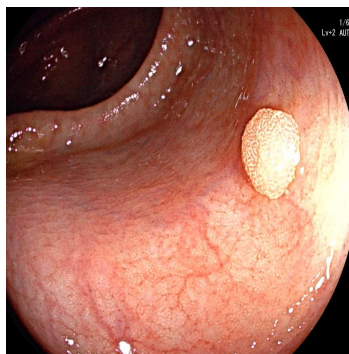

[5]



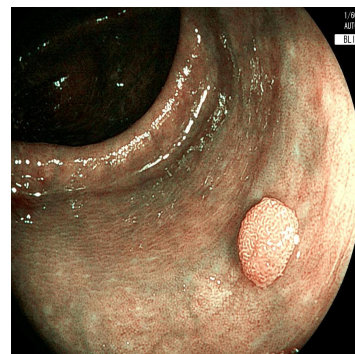

[6]



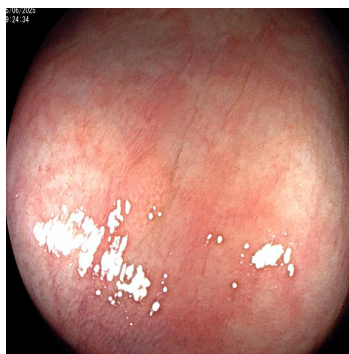

[7]



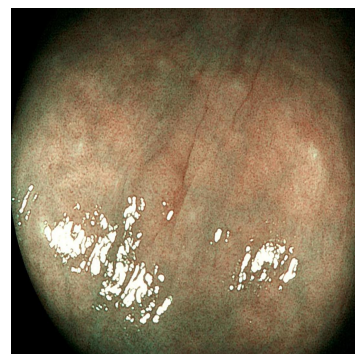

[8]

Signature

นพ.สามารถ ภูวไพริศริศา

Reported by EndoCAPTURE



โรงพยาบาลเลย

32/1 ถ.มลิวรรณ หมู่ 1 ตำบล/แขวง กุดป่อง อำเภอ/เขต เมืองเลย จังหวัด
เลย 42000

HN : 0690937

Name : นายบรรจง แพกลาง

Gender : ชาย

Age : 66 ปี

Operation Date : 15-06-2568 (09:10:51)

โครงการคัดกรองมะเร็งลำไส้ (Colonoscopy Screening)

Screening Report (Colonoscopy)



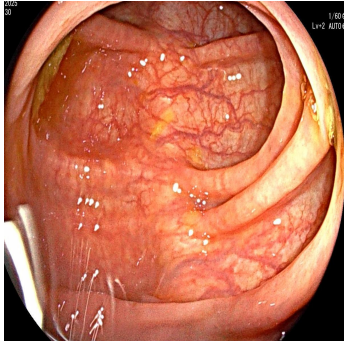

[9]



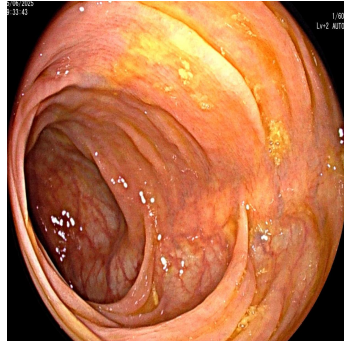

[10]



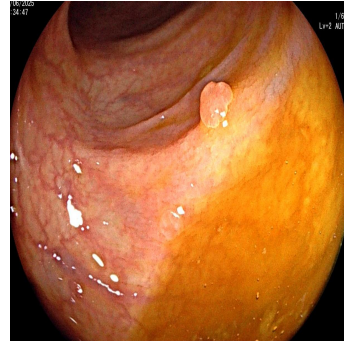

[11]



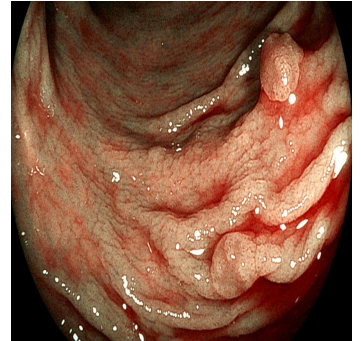

[12]



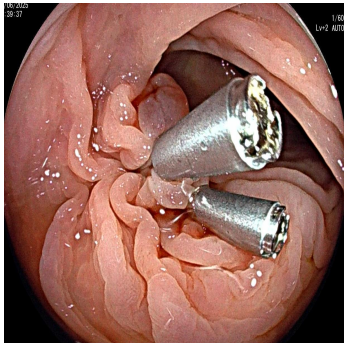

[13]



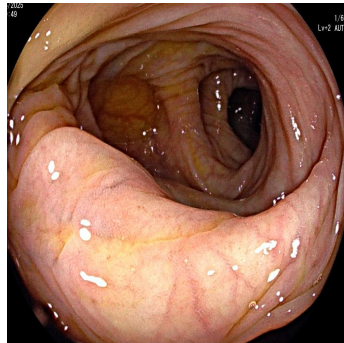

[14]



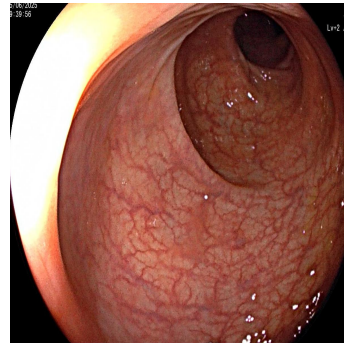

[15]



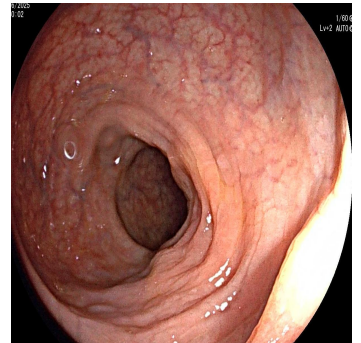

[16]



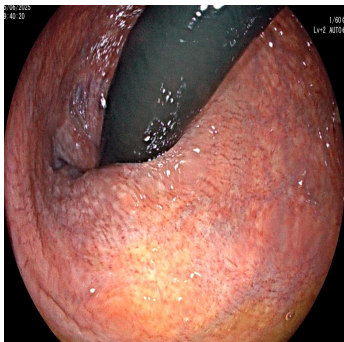

[17]



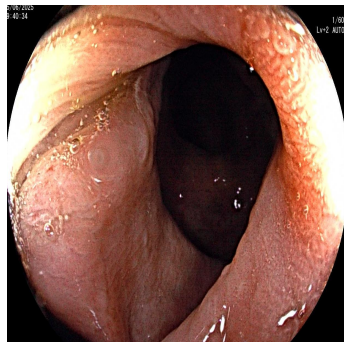

[18]

Signature

Sam Sornmu

นพ.สามารถ ภูวไพริศริทา

Reported by EndoCAPTURE