



โรงพยาบาลกำแพงเพชร

428 ราชดำเนิน 1 ตำบล ในเมือง อำเภอเมืองกำแพงเพชร กำแพงเพชร 62000

HN : 3420900363526

Name : นางกลีบบัว อรศรี

Gender : หญิง

Age : 63 ปี

Operation Date : 17-05-2568 (09:33:11)

โครงการคัดกรองมะเร็งลำไส้ (Colonoscopy Screening)

Screening Report (Colonoscopy)

ENDOSCOPIST

นพ.ปวิชัย ผู้ภักดี

ASSISTANTS

N/A

ATTENDENT

PATIENT IN: 09:33:11

OPERATION TIME : 09:33:11 - 09:45:10 (11 Minutes)

WITHDRAWAL TIME :

INSERTION TIME :

PLACE :

ENDOSCOPE USED : medica SN 00000 [medica]

BRIEF HISTORY :

INDICATION : Fit Positive

ANESTHESIA : IV sedation

MEDICATION : N/A

BOWEL PREPARATION : Fair

TECHNIQUE : None

FINDINGS:

Anal canal:	Normal
Rectum:	Normal
Sigmoid Colon:	Normal
Descending Colon:	Normal
Splenic flexure:	Normal
Transverse Colon:	Normal
Hepatic flexure:	Normal
Ascending Colon:	Normal
Appendiceal Orifice:	Normal
Cecum:	scope to cecum 80 cm from AV
Terminal ileum:	Normal

POST-DIAGNOSTIC

Normal Colonoscopy

PROCEDURE

4523 Colonoscopy

COMPLICATION : No Immediate Complication

ESTIMATED BLOOD LOSS : N/A

BLOOD TRANSFUSION : N/A

PLAN : N/A



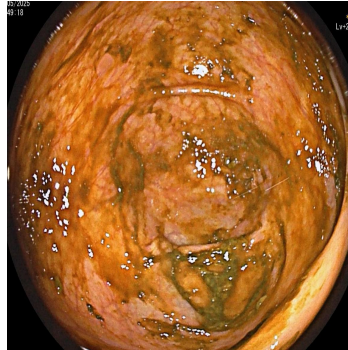

[1]Cecum



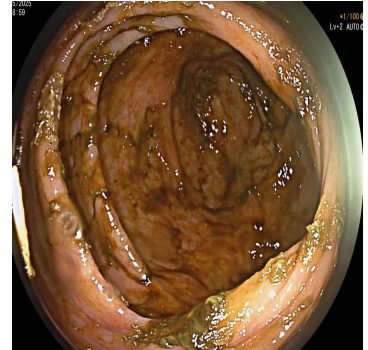

[2]Ascending Colon



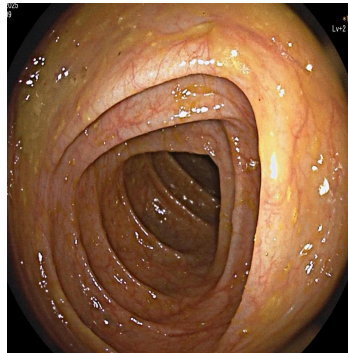

[3]Transverse Colon



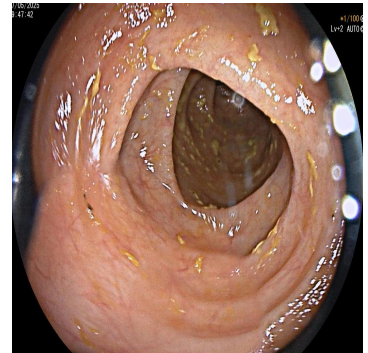

[4]Transverse Colon



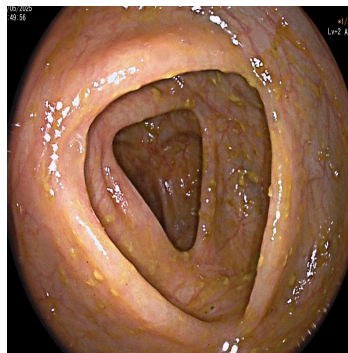

[5]Descending Colon



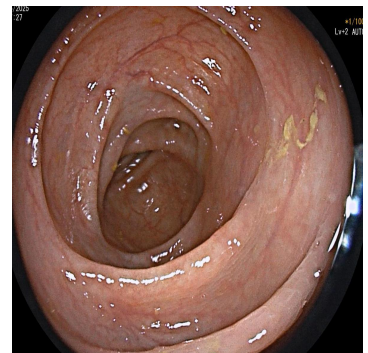

[6]Descending Colon



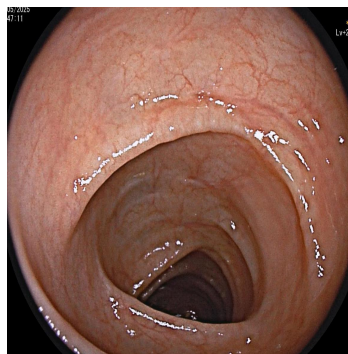

[7]Sigmoid Colon



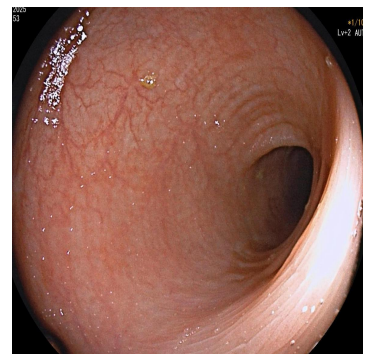

[8]Rectum

Signature

นพ.ปวิชัย ผู้ภักดี

Reported by EndoCAPTURE