



โรงพยาบาลกำแพงเพชร

428 ราชดำเนิน 1 ตำบล ในเมือง อำเภอเมืองกำแพงเพชร กำแพงเพชร
62000

HN : TEST20250516

Name : นายtest test

Gender : ชาย

Age : 7 ปี

Operation Date : 16-05-2568 (18:30:12)

โครงการคัดกรองมะเร็งลำไส้ (Colonoscopy Screening)

Screening Report (Colonoscopy)

ENDOSCOPIST

Medica Healthcare

ASSISTANTS

N/A

ATTENDENT

PATIENT IN: 18:30:12

OPERATION TIME : 18:30:12 - 18:31:38 (1 Minutes)

WITHDRAWAL TIME :

INSERTION TIME :

PLACE :

ENDOSCOPE USED : medica SN 00000 [medica]

BRIEF HISTORY :

INDICATION :

ANESTHESIA : N/A

MEDICATION : N/A

BOWEL PREPARATION : None

TECHNIQUE : None

FINDINGS:

Anal canal:

Rectum:

Sigmoid Colon:

Descending Colon:

Splenic flexure:

Transverse Colon:

Hepatic flexure:

Ascending Colon:

Appendiceal Orifice:

Cecum:

Terminal ileum:

POST-DIAGNOSTIC

PROCEDURE

COMPLICATION : None Complication

ESTIMATED BLOOD LOSS : N/A

BLOOD TRANSFUSION : N/A

PLAN : N/A

Unremarkable

Unremarkable

Unremarkable

Unremarkable

Unremarkable

Unremarkable

Unremarkable

Unremarkable

Unremarkable

Unremarkable

Unremarkable



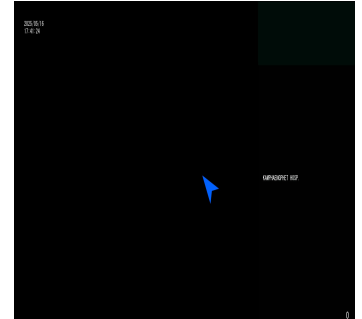

[1]



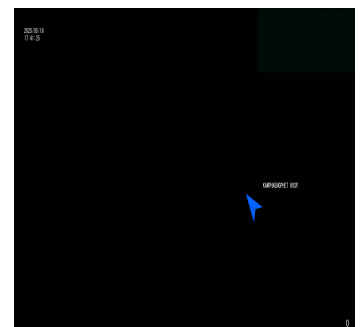

[2]



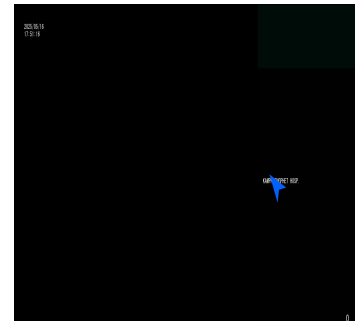

[3]



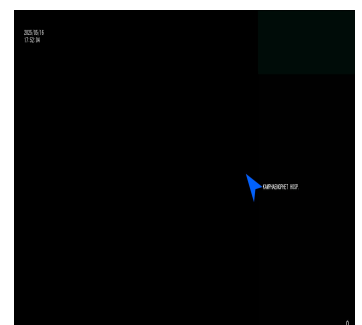

[4]

Signature_____ Medica Healthcare

Reported by EndoCAPTURE



โรงพยาบาลกำแพงเพชร

428 ราชดำเนิน 1 ตำบล ในเมือง อำเภอเมืองกำแพงเพชร กำแพงเพชร
62000

HN : TEST20250516

Name : นายtest test

Gender : ชาย

Age : 7 ปี

Operation Date : 16-05-2568 (18:30:12)

โครงการคัดกรองมะเร็งลำไส้ (Colonoscopy Screening)

Screening Report (Colonoscopy)



[5]



[6]



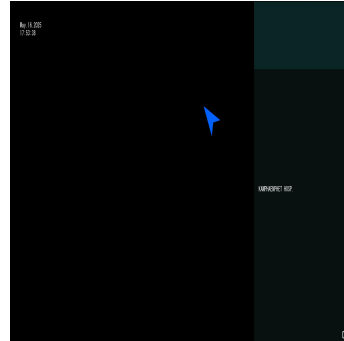

[7]



[8]



[9]



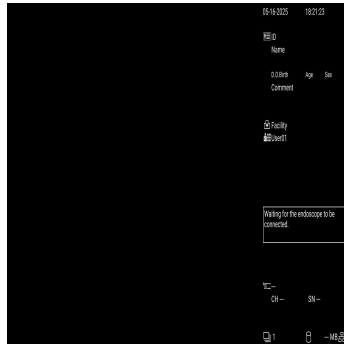

[10]



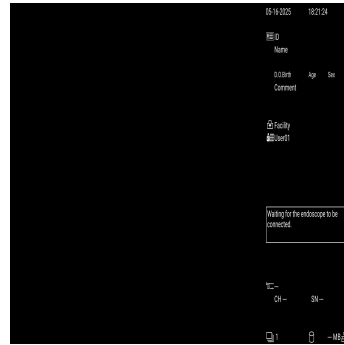

[11]



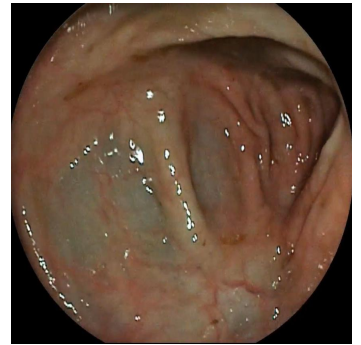

[12]



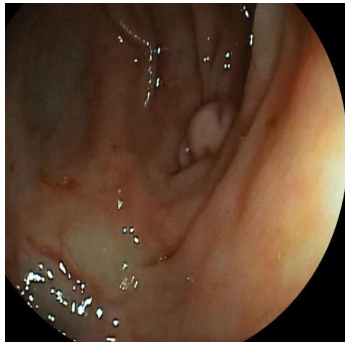

[13]



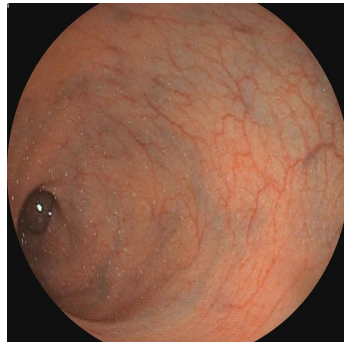

[14]



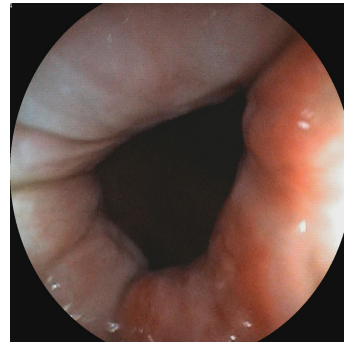

[15]

Signature_____ Medica Healthcare

Reported by EndoCAPTURE