



Image not found or type unknown

HN : **TEST20250516**

Name : นายtest test

Gender : ชาย

Age : 7 ปี

Operation Date : 16-05-2568 (08:49:50)

โครงการคัดกรองมะเร็งลำไส้ (Colonoscopy Screening)

Screening Report (Colonoscopy)

ENDOSCOPIST

Medica Healthcare

ASSISTANTS

N/A

ATTENDENT

PATIENT IN: 08:49:50

OPERATION TIME : 08:49:50 - 08:50:05 (0 Minutes)

WITHDRAWAL TIME :

INSERTION TIME :

PLACE :

ENDOSCOPE USED : medica SN 00000 [medica]

BRIEF HISTORY :

INDICATION :

ANESTHESIA : N/A

MEDICATION : N/A

BOWEL PREPARATION : None

TECHNIQUE : None

FINDINGS:

Anal canal:

Rectum:

Sigmoid Colon:

Descending Colon:

Splenic flexure:

Transverse Colon:

Hepatic flexure:

Ascending Colon:

Appendiceal Orifice:

Cecum:

Terminal ileum:

POST-DIAGNOSTIC

PROCEDURE

COMPLICATION : None Complication

ESTIMATED BLOOD LOSS : N/A

BLOOD TRANSFUSION : N/A

PLAN : N/A

Unremarkable

Unremarkable

Unremarkable

Unremarkable

Unremarkable

Unremarkable

Unremarkable

Unremarkable

Unremarkable

Unremarkable

Unremarkable



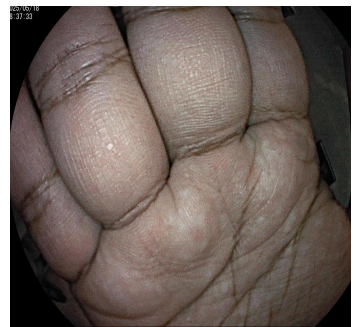

[1]



[2]



[3]

Signature _____ Medica Healthcare

Reported by EndoCAPTURE



HN : **TEST20250516**

Name : นายtest test

Gender : ชาย

Age : 7 ปี

Operation Date : 16-05-2568 (08:49:50)

โครงการคัดกรองมะเร็งลำไส้ (Colonoscopy Screening)
Screening Report (**Colonoscopy**)



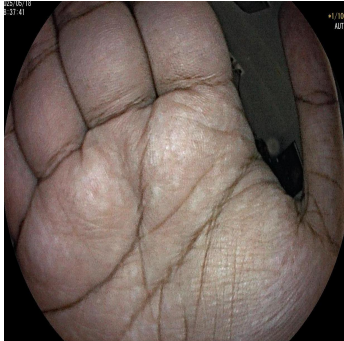

[5]



[6]



[7]



[8]