โรงพยาบาลศรีสังวรสุโขทัย
ถ.จรดวิถีถ่อง หมู่ 8 ตำบล/แขวง คลองตาล อำเภอ/เขต ศรีสำโรง จังหวัด สุโขทัย 64120

HN : 0024949
Name : นางประไพ ไทยเลื่อม
Gender : หญิง
Age : 56 ปี
Operation Date : 24-05-2568 (08:29:55)

โครงการคัดกรองมะเร็งลำไส้ (Colonoscopy Screening)
Screening Report (Colonoscopy)

ENDOSCOPIST นายแพทย์วรวิทย์ ตันติพลาผล
ASSISTANTS N/A
ATTENDENT

PATIENT IN: 08:29:55
OPERATION TIME : 08:29:55 - 08:50:38 (20 Minutes)
WITHDRAWAL TIME :
INSERTION TIME :
PLACE :
ENDOSCOPE USED : medica SN 00000 [medica]
BRIEF HISTORY : Fit+ve
INDICATION : CRC screening
ANESTHESIA : Topical
MEDICATION : Dormicum 2.5 mg. Fentanyl 50 mcg.
PRE-DIAGNOSTIC :
BOWEL PREPARATION : Good
TECHNIQUE : None
FINDINGS:

Anal canal:	Normal
Rectum:	Normal
Sigmoid Colon:	Normal
Descending Colon:	Normal
Splenic flexure:	Normal
Transverse Colon:	Normal
Hepatic flexure:	Normal
Ascending Colon:	Normal
Appendiceal Orifice:	Normal
Cecum:	Normal
Terminal ileum:	Normal

POST-DIAGNOSTIC
PROCEDURE
4523 Colonoscopy

COMPLICATION : None Complication
ESTIMATED BLOOD LOSS : N/A
BLOOD TRANSFUSION : N/A
PLAN : N/A

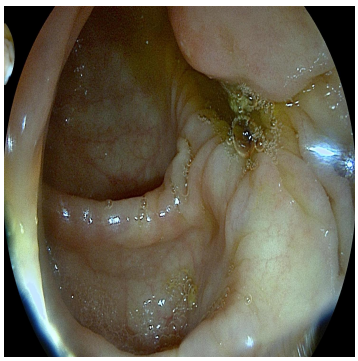
[1]Cecum

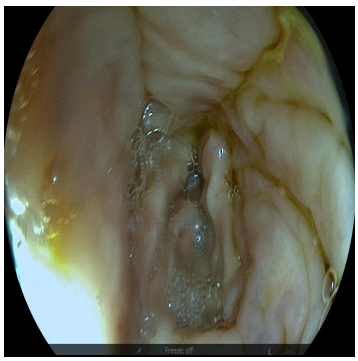
[2]Ascending Colon

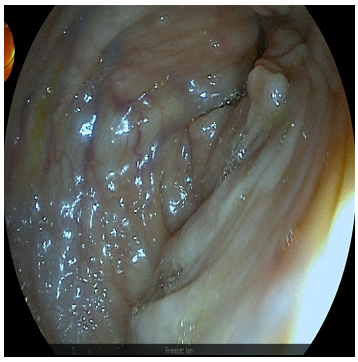
[3]Hepatic flexure

[4]Transverse Colon

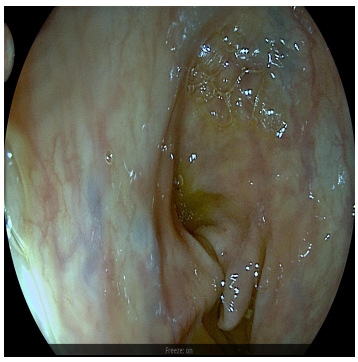
[5]Splenic flexure

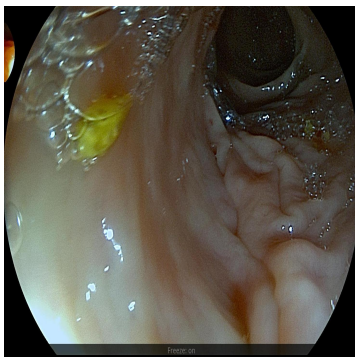
[6]Sigmoid Colon

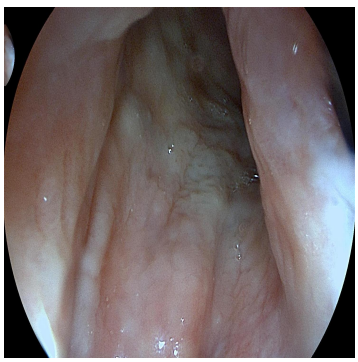
[7]Rectum

Signature_____ นายแพทย์วรวิทย์ ตันติพลาผล

Reported by EndoCAPTURE