



โรงพยาบาลศรีสังวรสุโขทัย

ถ.จรดวิถีถ่อง หมู่ 8 ตำบล/แขวง คลองตาล อำเภอ/เขต ศรีสำโรง จังหวัด
สุโขทัย 64120

HN : 0087520

Name : นายบุญรอด วงษ์ญาติ

Gender : ชาย

Age : 54 ปี

Operation Date : 21-06-2568 (09:32:32)

โครงการคัดกรองมะเร็งลำไส้ (Colonoscopy Screening)

Screening Report (Colonoscopy)

ENDOSCOPIST

นายแพทย์เกตุ ชูพันธ์

ASSISTANTS

N/A

ATTENDENT

PATIENT IN: 09:32:32

OPERATION TIME : 09:32:32 - 09:45:47 (13
Minutes)

WITHDRAWAL TIME :

INSERTION TIME :

PLACE : Station 1

ENDOSCOPE USED : medica SN 00000 [medica]

BRIEF HISTORY : FIT test +ve

INDICATION : Fit Positive

ANESTHESIA : IV sedation

MEDICATION : Dormicum 2.5 mg.
Fentanyl 25 mcg.

PRE-DIAGNOSTIC : FIT test +ve

Boston Bowel Prep Score : -

BOWEL PREPARATION : Excellent

TECHNIQUE : None

FINDINGS:

Anal canal: Normal
Rectum: Normal
Sigmoid Colon: Polyp; Polypectomy; clip 2
Descending Colon: Normal
Splenic flexure: Normal
Transverse Colon: Normal
Hepatic flexure: Normal
Ascending Colon: Normal
Appendiceal Orifice: Normal
Cecum: Diverticuli
Terminal ileum: Normal

POST-DIAGNOSTIC

Colonic polyp at sigmoid

Diverticulum

PROCEDURE

4523 Colonoscopy

4542 Polypectomy

Hemoclip 2 pcs.

COMPLICATION : No Immediate Complication

ESTIMATED BLOOD LOSS : N/A

BLOOD TRANSFUSION : N/A

PLAN : N/A



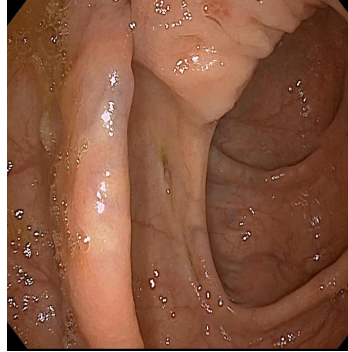

[1]Cecum
Diverticuli



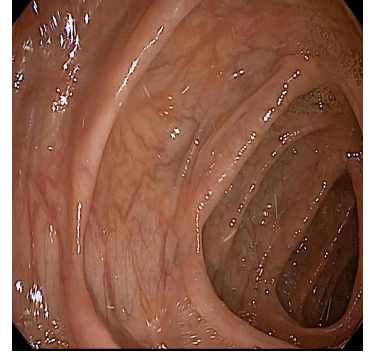

[2]



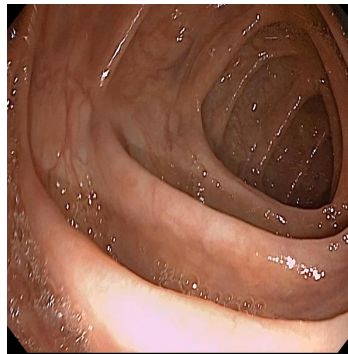

[3]



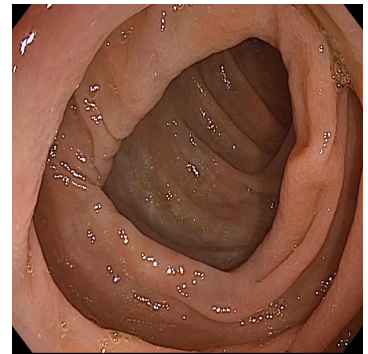

[4]



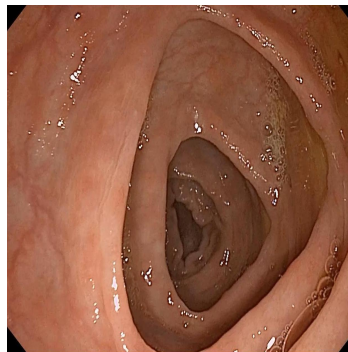

[5]



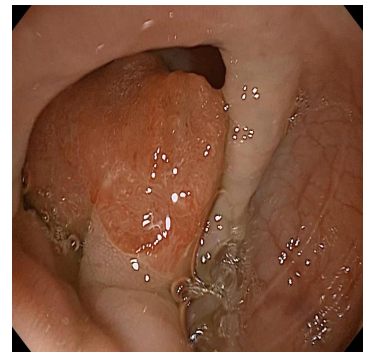

[6]Sigmoid Colon
Polyp



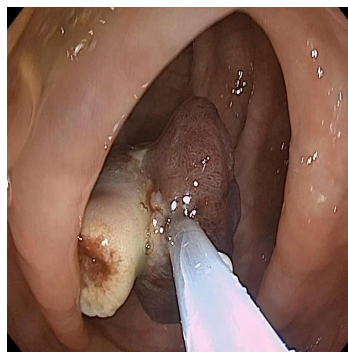

[7]



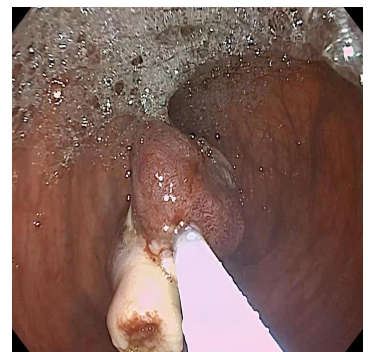

[8]

Signature

เกตุ ชูพันธ์

นายแพทย์เกตุ ชูพันธ์

Reported by EndoCAPTURE