



โรงพยาบาลศรีสังวรสุโขทัย

ถ.จระเข้ก้อง หมู่ 8 ตำบล/แขวง คลองตาล อำเภอ/เขต ศรีสำโรง จังหวัด
สุโขทัย 64120

HN : 0133657

Name : นางสาวพร ไขโย

Gender : หญิง

Age : 62 ปี

Operation Date : 05-07-2568 (09:34:37)

โครงการคัดกรองมะเร็งลำไส้ (Colonoscopy Screening)

Screening Report (Colonoscopy)

ENDOSCOPIST

นพ.รณชัย พูลล้น

ASSISTANTS

N/A

ATTENDENT

PATIENT IN: 09:34:37

OPERATION TIME : 09:34:37 - 10:00:44 (26
Minutes)

WITHDRAWAL TIME :

INSERTION TIME :

PLACE :

ENDOSCOPE USED : medica SN 00000 [medica]

BRIEF HISTORY : FIT test positive

INDICATION : Fit Positive

ANESTHESIA : IV sedation

MEDICATION : Dormicum 2.5 mg.
Fentanyl 2 mcg.

PRE-DIAGNOSTIC : FIT test positive

Boston Bowel Prep Score : C (FAILURE)

BOWEL PREPARATION : None

TECHNIQUE : CO2 Sufflation

FINDINGS:

Anal canal: Unremarkable
Rectum: Unremarkable
Sigmoid Colon: Unremarkable
Descending Colon: 50 % circumferential
mass at 70 cm from AV
Splenic flexure: Unremarkable
Transverse Colon: Unremarkable
Hepatic flexure: Unremarkable
Ascending Colon: Unremarkable
Appendiceal Orifice: Unremarkable
Cecum: Unremarkable
Terminal ileum: N/A

POST-DIAGNOSTIC

Mass at descending colon

PROCEDURE

4525 Biopsy

COMPLICATION : No Immediate Complication

ESTIMATED BLOOD LOSS : N/A

BLOOD TRANSFUSION : N/A

PLAN : N/A



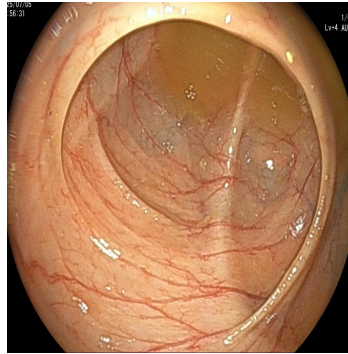

[1]Cecum



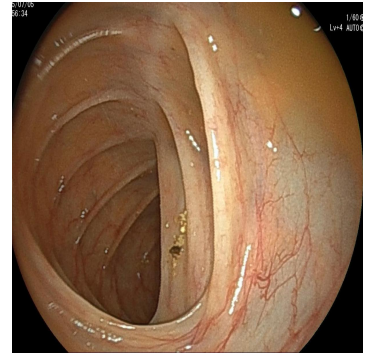

[2]Ascending Colon



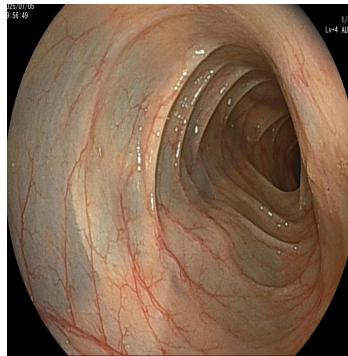

[3]Transverse Colon



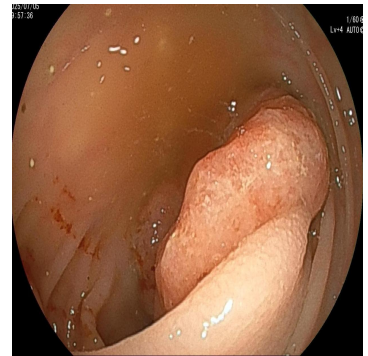

[4]Descending Colon



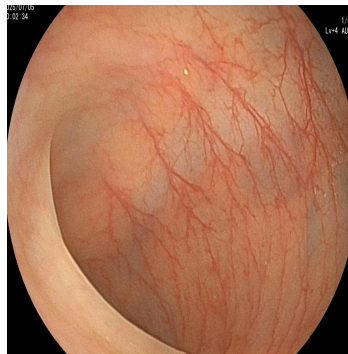

[5]Splenic flexure



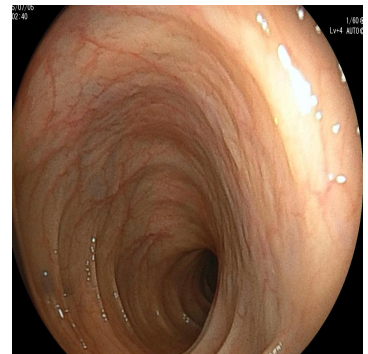

[6]Descending Colon



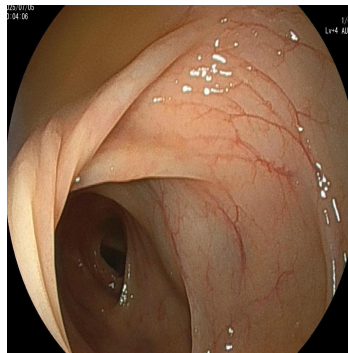

[7]Sigmoid Colon



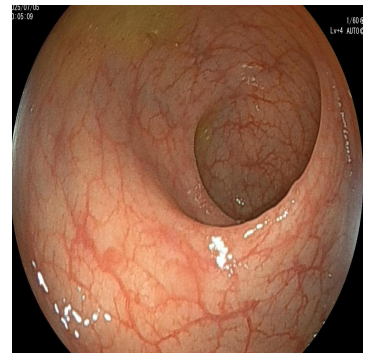

[8]Rectum

Signature

นพ.รณชัย พูลล้น

Reported by EndoCAPTURE