



โรงพยาบาลศิริราชสุโขทัย

ถ.จระเข้กึ่งห้อง หมู่ 8 ตำบล/แขวง คลองตาล อำเภอ/เขต ศรีสำโรง จังหวัด
สุโขทัย 64120

HN : 0141592

Name : นางสาวสิริพรรณ น่วมแหลม

Gender : หญิง

Age : 58 ปี

Operation Date : 24-05-2568 (11:05:25)

โครงการคัดกรองมะเร็งลำไส้ (Colonoscopy Screening)

Screening Report (Colonoscopy)

ENDOSCOPIST

นพ.รณชัย พูลล้น

ASSISTANTS

N/A

ATTENDENT

PATIENT IN: 11:05:25

OPERATION TIME : 11:05:25 - 11:29:50 (24
Minutes)

WITHDRAWAL TIME :

INSERTION TIME :

PLACE :

ENDOSCOPE USED : medica SN 00000 [medica]

BRIEF HISTORY : FIT test positive , no symptom

INDICATION : Fit Positive

ANESTHESIA : IV sedation

MEDICATION : Dormicum 2.5 mg.

Fentanyl 25 mcg.

PRE-DIAGNOSTIC : FIT test positive

BOWEL PREPARATION : Good

TECHNIQUE : None

FINDINGS:

Anal canal:	Unremarkable
Rectum:	Unremarkable
Sigmoid Colon:	Unremarkable
Descending Colon:	Unremarkable
Splenic flexure:	Small sessile polyp
Transverse Colon:	Unremarkable
Hepatic flexure:	Unremarkable
Ascending Colon:	Unremarkable
Appendiceal Orifice:	Unremarkable
Cecum:	Unremarkable
Terminal ileum:	N/A

POST-DIAGNOSTIC

K635 Colonic polyp

PROCEDURE

4542 Polypectomy

1 Bottle

COMPLICATION : None Complication

ESTIMATED BLOOD LOSS : N/A

BLOOD TRANSFUSION : N/A

PLAN : N/A



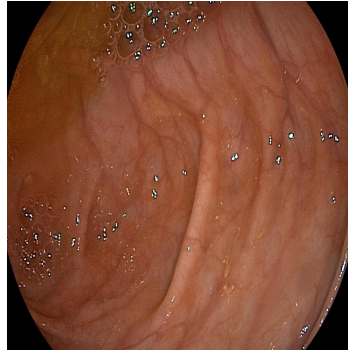

[1]Cecum



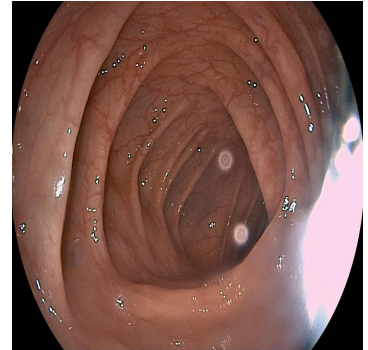

[2]Ascending Colon



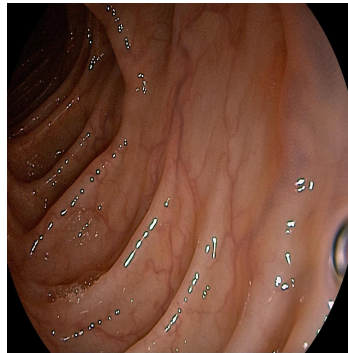

[3]Hepatic flexure



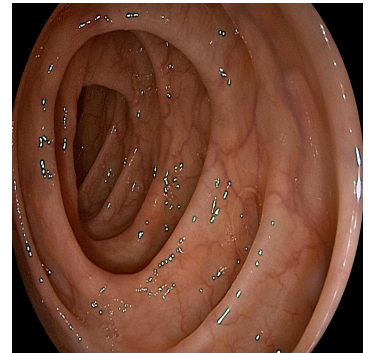

[4]Transverse Colon



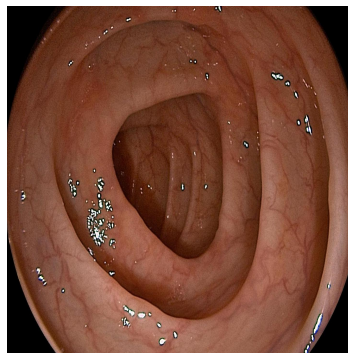

[5]Splenic flexure



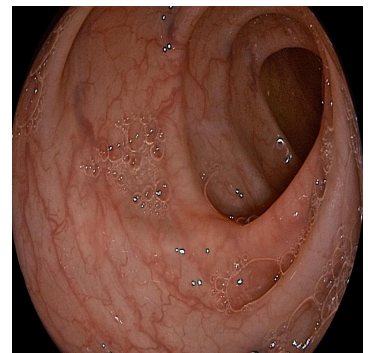

[6]Sigmoid Colon



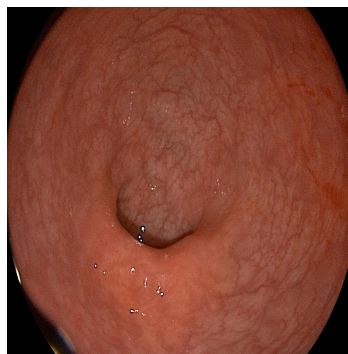

[7]Rectum

Signature _____ นพ.รณชัย พูลล้น

Reported by EndoCAPTURE