



โรงพยาบาลศรีสังวรสุโขทัย

ถ.จรดวิถีถ่อง หมู่ 8 ตำบล/แขวง คลองตาล อำเภอ/เขต ศรีสำโรง จังหวัด
สุโขทัย 64120

HN : 0159971

Name : นายจาลิ ไชใหญ่

Gender : ชาย

Age : 61 ปี

Operation Date : 05-07-2568 (12:24:30)

โครงการคัดกรองมะเร็งลำไส้ (Colonoscopy Screening)

Screening Report (Colonoscopy)

ENDOSCOPIST

นพ.รณชัย พูลล้น

ASSISTANTS

N/A

ATTENDENT

PATIENT IN: 12:24:30

OPERATION TIME : 12:24:30 - 12:50:20 (25
Minutes)

WITHDRAWAL TIME :

INSERTION TIME :

PLACE :

ENDOSCOPE USED : medica SN 00000 [medica]

BRIEF HISTORY : FIT test positive, no symptom

INDICATION : Fit Positive

ANESTHESIA : IV sedation

MEDICATION : Dormicum 2.5 mg.

Fentanyl 25 mcg.

PRE-DIAGNOSTIC : FIT test positive

Boston Bowel Prep Score : A (SUCCESS)

BOWEL PREPARATION : None

TECHNIQUE : CO2 Sufflation

FINDINGS:

Anal canal:

Internal hemorrhoid
grade II

Rectum:

Unremarkable

Sigmoid Colon:

small pedunculated polyp

Descending Colon:

small sessile polyp

Splenic flexure:

Unremarkable

Transverse Colon:

Unremarkable

Hepatic flexure:

Unremarkable

Ascending Colon:

Unremarkable

Appendiceal Orifice:

Unremarkable

Cecum:

parasite was found

Terminal ileum:

N/A

POST-DIAGNOSTIC

K635 Colonic polyp

Tape worm in colon

I842 Internal hemorrhoids without
complication

PROCEDURE

4523 Colonoscopy

4542 Polypectomy

Hemoclip 1 pcs.

COMPLICATION : No Immediate Complication

ESTIMATED BLOOD LOSS : 1 ml.

BLOOD TRANSFUSION : N/A

PLAN : N/A



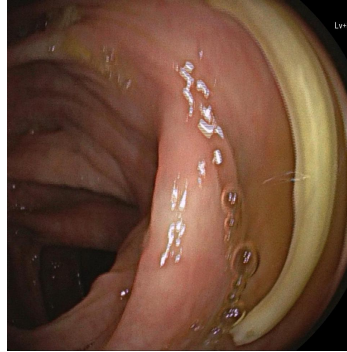

[1]Ascending Colon



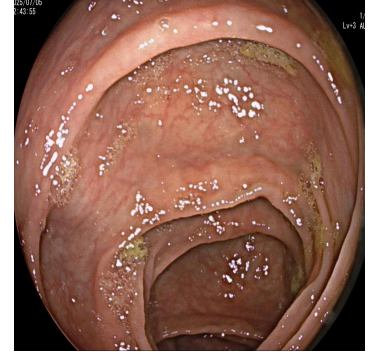

[2]Hepatic flexure



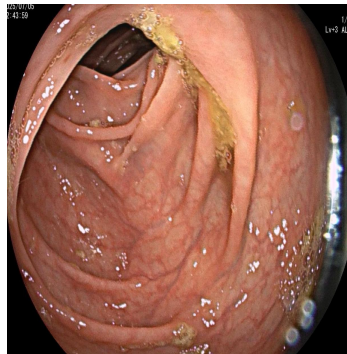

[3]Transverse Colon



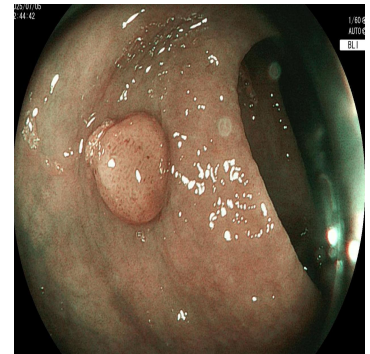

[4]Descending Colon



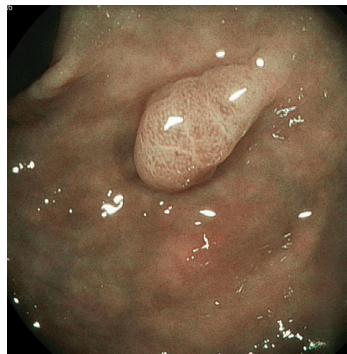

[5]Sigmoid Colon



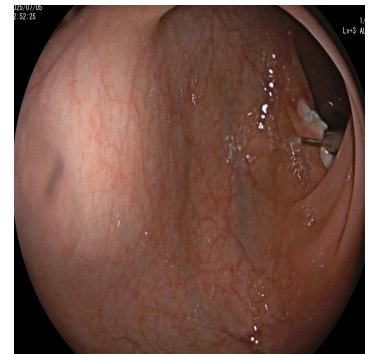

[6]Sigmoid Colon
S/P polypectomy



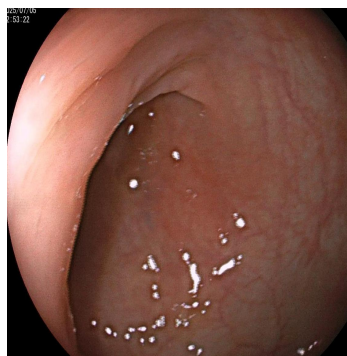

[7]rectum

Signature

นพ.รณชัย พูลล้น

Reported by EndoCAPTURE