



โรงพยาบาลศรีสังวรสุโขทัย

ถ.จรตวิสิทธิ์ถ่อง หมู่ 8 ตำบล/แขวง คลองตาล อำเภอ/เขต ศรีสำโรง จังหวัด
สุโขทัย 64120

HN : 0191720

Name : นายวายุ อรุณเกล้า

Gender : ชาย

Age : 56 ปี

Operation Date : 05-07-2568 (14:03:46)

โครงการคัดกรองมะเร็งลำไส้ (Colonoscopy Screening)

Screening Report (Colonoscopy)

ENDOSCOPIST

นพ.รณชัย พูลล้น

ASSISTANTS

N/A

ATTENDENT

PATIENT IN: 14:03:46

OPERATION TIME : 14:03:46 - 14:31:20 (27
Minutes)

WITHDRAWAL TIME :

INSERTION TIME :

PLACE :

ENDOSCOPE USED : medica SN 00000 [medica]

BRIEF HISTORY : FIT test positive, no symptom

INDICATION : Fit Positive

ANESTHESIA : IV sedation

MEDICATION : Dormicum 2.5 mg.
Fentanyl 25 mcg.

PRE-DIAGNOSTIC : FIT test positive

Boston Bowel Prep Score : A (SUCCESS)

BOWEL PREPARATION : None

TECHNIQUE : CO2 Sufflation

FINDINGS:

Anal canal:

sessile polyp at rectum

Rectum:

Unremarkable

Sigmoid Colon:

Unremarkable

Descending Colon:

Unremarkable

Splenic flexure:

Unremarkable

Transverse Colon:

Unremarkable

Hepatic flexure:

Unremarkable

Ascending Colon:

Unremarkable

Appendiceal Orifice:

Unremarkable

Cecum:

Unremarkable

Terminal ileum:

N/A

POST-DIAGNOSTIC

K621 Rectal polyp

PROCEDURE

4542 Polypectomy

SPECIMEN : 1 Bottle

COMPLICATION : No Immediate Complication

ESTIMATED BLOOD LOSS : 1 ml.

BLOOD TRANSFUSION : N/A

PLAN : N/A



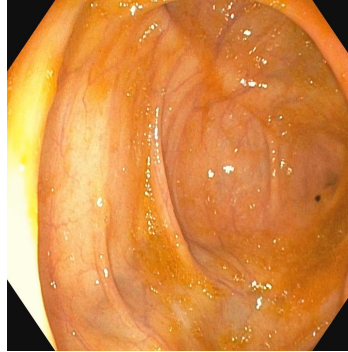

[1]Cecum



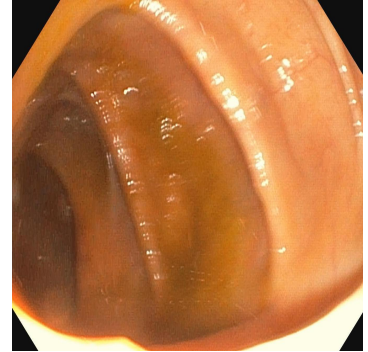

[2]Ascending Colon



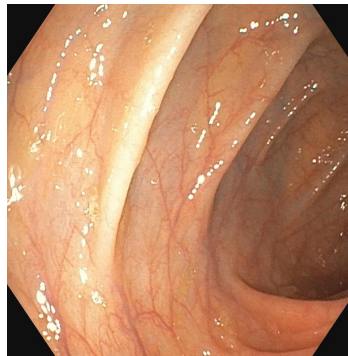

[3]Hepatic flexure



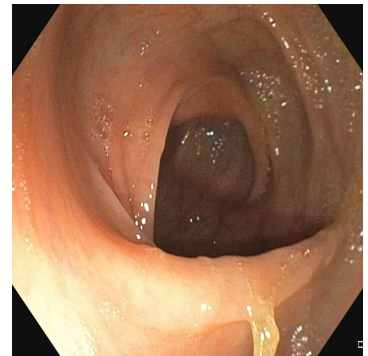

[4]Transverse Colon



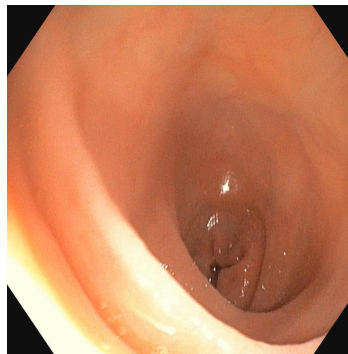

[5]Descending Colon



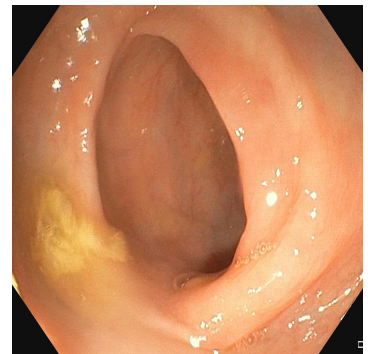

[6]Sigmoid Colon



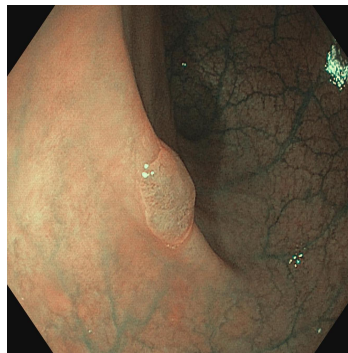

[7]Rectum

Signature

นพ.รณชัย พูลล้น

Reported by EndoCAPTURE