



โรงพยาบาลศิริราชสุโขทัย

ถ.จรัลวิถีถ้อง หมู่ 8 ตำบล/แขวง คลองตาล อำเภอ/เขต ศรีสำโรง จังหวัด
สุโขทัย 64120

HN : 0252925

Name : นายสมพงษ์ จันทรศรี

Gender : ชาย

Age : 72 ปี

Operation Date : 24-05-2568 (11:21:59)

โครงการคัดกรองมะเร็งลำไส้ (Colonoscopy Screening)

Screening Report (Colonoscopy)

ENDOSCOPIST

แพทย์หญิงฐิตินันท์ นาคน้อย N/A

ASSISTANTS

ATTENDENT

PATIENT IN: 11:21:59

OPERATION TIME : 11:21:59 - 12:02:37 (40
Minutes)

WITHDRAWAL TIME :

INSERTION TIME :

PLACE :

ENDOSCOPE USED : medica SN 00000 [medica]

BRIEF HISTORY : Fit test positive

INDICATION : Fit Positive

ANESTHESIA : IV sedation

MEDICATION : Dormicum
Fentanyl

PRE-DIAGNOSTIC : None Pre-Diagnosis

BOWEL PREPARATION : Good

TECHNIQUE : None

FINDINGS:

Anal canal: Normal
Rectum: Normal
Sigmoid Colon: Normal
Descending Colon: Normal
Splenic flexure: Normal
Transverse Colon: Normal
Hepatic flexure: Normal
Ascending Colon: circumferential wall
thickening at ascending
colon likely colitis, no
mass

Appendiceal Orifice: Normal

Cecum: Normal

Terminal ileum: Normal

POST-DIAGNOSTIC

K529 Colitis

PROCEDURE

4523 Colonoscopy

4525 Biopsy

SPECIMEN : ulcer at ascending colon 1 Bottle

COMPLICATION : No Immediate Complication

ESTIMATED BLOOD LOSS : N/A

BLOOD TRANSFUSION : N/A

PLAN : N/A



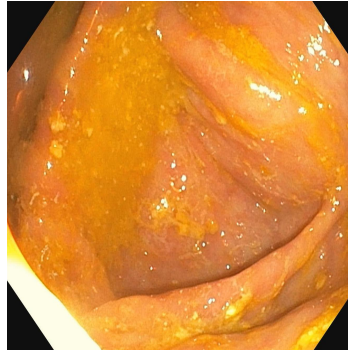

[1]Cecum



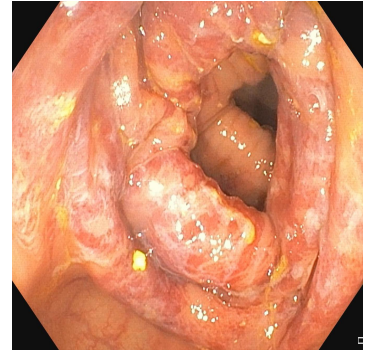

[2]Ascending Colon
Circumferential wall thickening



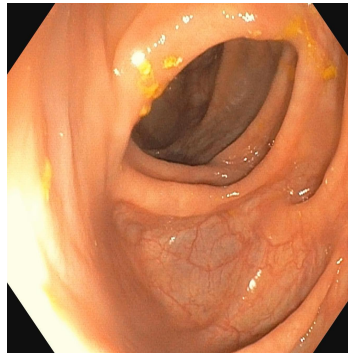

[3]Hepatic flexure



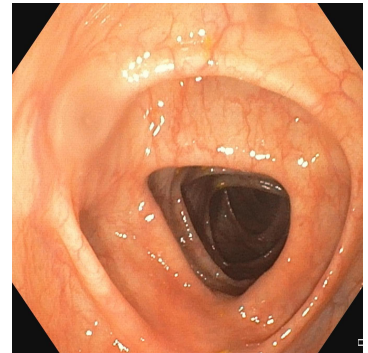

[4]Transverse Colon



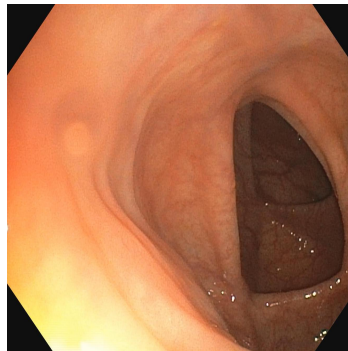

[5]Splenic flexure



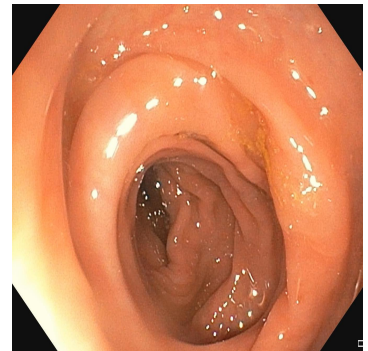

[6]Descending Colon



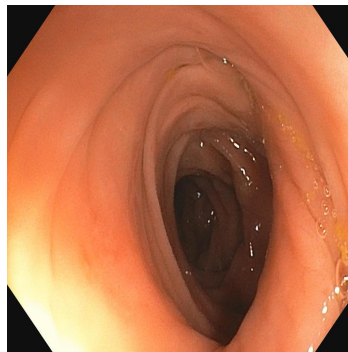

[7]Sigmoid Colon



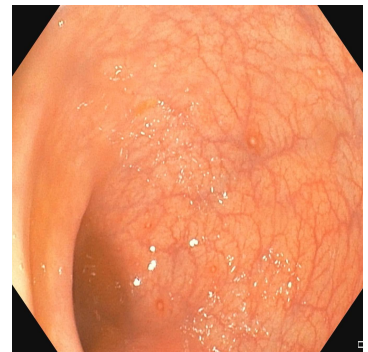

[8]Rectum

Signature _____ แพทย์หญิงฐิตินันท์ นาคน้อย

Reported by EndoCAPTURE