



โรงพยาบาลศรีสังวรสุโขทัย

ถ.จรตวิสิทธิ์ถ่อง หมู่ 8 ตำบล/แขวง คลองตาล อำเภอ/เขต ศรีสำโรง จังหวัด
สุโขทัย 64120

HN : 0254367

Name : นางพลา บุญมาจา

Gender : หญิง

Age : 69 ปี

Operation Date : 21-06-2568 (11:05:35)

โครงการคัดกรองมะเร็งลำไส้ (Colonoscopy Screening)

Screening Report (Colonoscopy)

ENDOSCOPIST

ASSISTANTS

ATTENDENT

นายแพทย์วรัญญ์ ตันติพลาผล N/A

PATIENT IN: 11:05:35

OPERATION TIME : 11:05:35 - 11:17:51 (12
Minutes)

WITHDRAWAL TIME :

INSERTION TIME :

PLACE : Station02

ENDOSCOPE USED : medica SN 00000 [medica]

BRIEF HISTORY : Fit+ve

INDICATION : Fit Positive

ANESTHESIA : N/A

MEDICATION : Dormicum 2.5 mg.
Fentanyl 25 mcg.

PRE-DIAGNOSTIC : Fit+ve

Boston Bowel Prep Score : -

BOWEL PREPARATION : None

TECHNIQUE : None

FINDINGS:

Anal canal:	Normal
Rectum:	Normal
Sigmoid Colon:	polyp at sigmoid
Descending Colon:	Normal
Splenic flexure:	Normal
Transverse Colon:	Normal
Hepatic flexure:	Normal
Ascending Colon:	Normal
Appendiceal Orifice:	Normal
Cecum:	Normal
Terminal ileum:	Normal

POST-DIAGNOSTIC

K635 Colonic polyp

PROCEDURE

COMPLICATION : None Complication

ESTIMATED BLOOD LOSS : N/A

BLOOD TRANSFUSION : N/A

PLAN : N/A



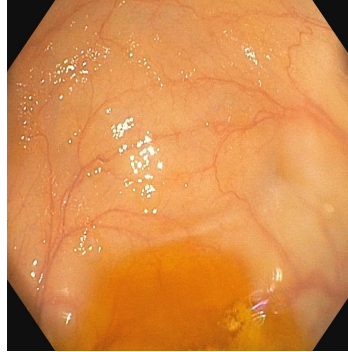

[1]Cecum



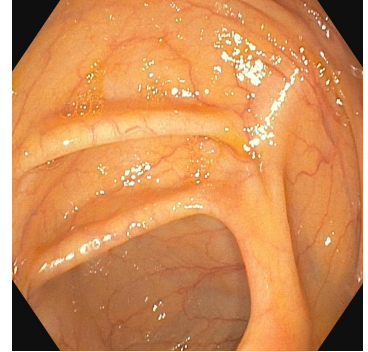

[2]Ascending Colon



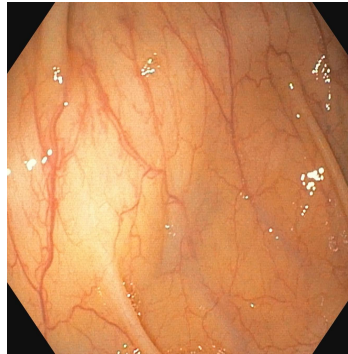

[3]Hepatic flexure



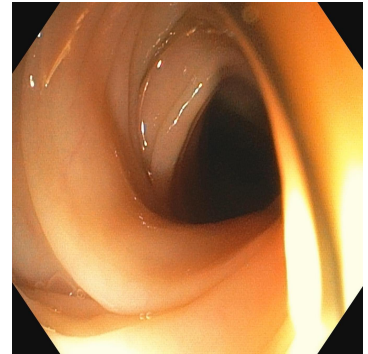

[4]Transverse Colon



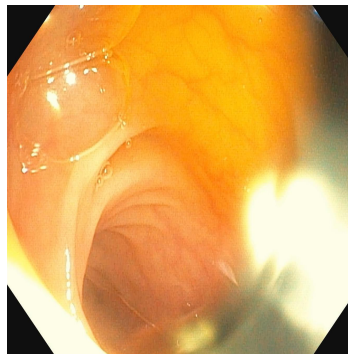

[5]Splenic flexure



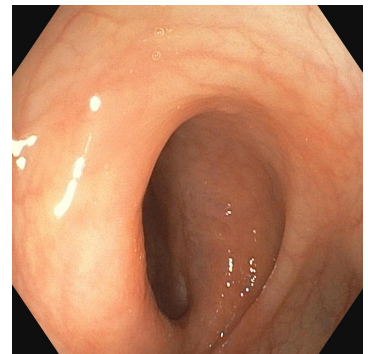

[6]Descending Colon



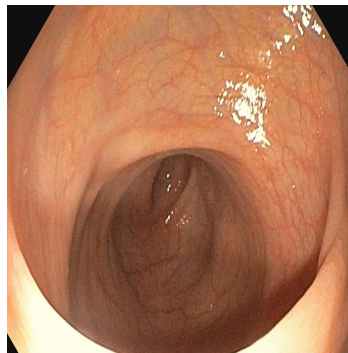

[7]Sigmoid Colon



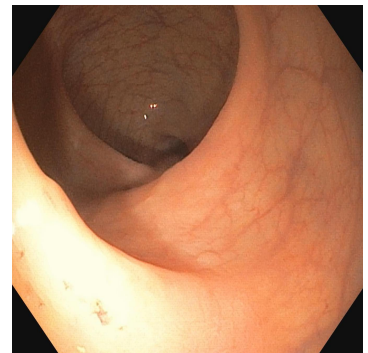

[8]Rectum

Signature

นายแพทย์วรัญญ์ ตันติพลาผล

Reported by EndoCAPTURE