



โรงพยาบาลศิริราชสุโขทัย

ถ.จระเข้ถ้อง หมู่ 8 ตำบล/แขวง คลองตาล อำเภอ/เขต ศรีสำโรง จังหวัด  
สุโขทัย 64120

HN : 0282240

Name : นางสาวไสนิตา ประทาน

Gender : หญิง

Age : 57 ปี

Operation Date : 24-05-2568 (12:09:12)

## โครงการคัดกรองมะเร็งลำไส้ (Colonoscopy Screening)

### Screening Report (Colonoscopy)

#### ENDOSCOPIST

นายแพทย์เกตุ ชูพันธ์

#### ASSISTANTS

N/A

#### ATTENDENT

PATIENT IN: 12:09:12

OPERATION TIME : 12:09:12 - 12:27:01 ( 17  
Minutes )

WITHDRAWAL TIME :

INSERTION TIME :

PLACE :

ENDOSCOPE USED : medica SN 00000 [medica]

BRIEF HISTORY : FIT test อาการทั่วไปปกติ

INDICATION : CRC screening

ANESTHESIA : IV sedation

MEDICATION : Dormicum 5 mg.  
Fentanyl 25 mcg.

PRE-DIAGNOSTIC : FIT test +ve

BOWEL PREPARATION : Excellent

TECHNIQUE : None

#### FINDINGS:

|                      |        |
|----------------------|--------|
| Anal canal:          | Normal |
| Rectum:              | Normal |
| Sigmoid Colon:       | Normal |
| Descending Colon:    | Normal |
| Splenic flexure:     | Normal |
| Transverse Colon:    | Normal |
| Hepatic flexure:     | Normal |
| Ascending Colon:     | Normal |
| Appendiceal Orifice: | Normal |
| Cecum:               | Normal |
| Terminal ileum:      | Normal |

#### POST-DIAGNOSTIC

Normal Colonoscopy

#### PROCEDURE

4523 Colonoscopy

COMPLICATION : None Complication

ESTIMATED BLOOD LOSS : N/A

BLOOD TRANSFUSION : N/A

PLAN : N/A



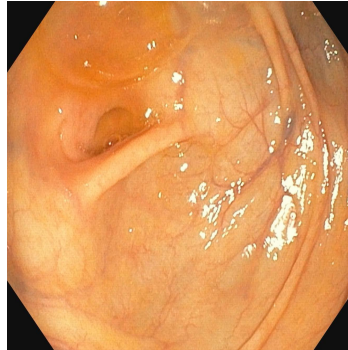

[1]



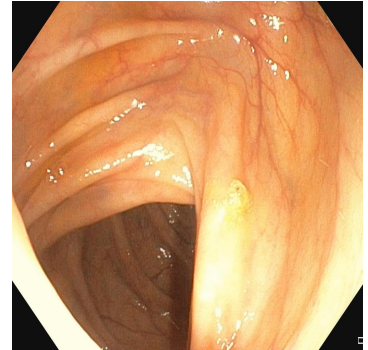

[2]



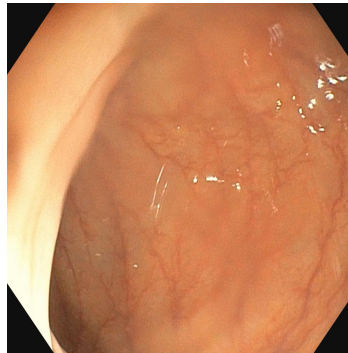

[3]



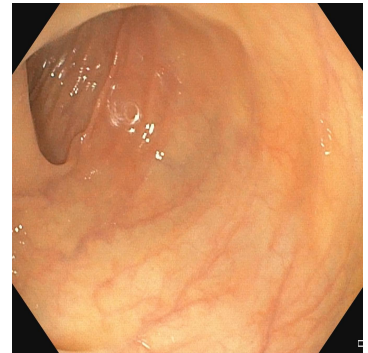

[4]



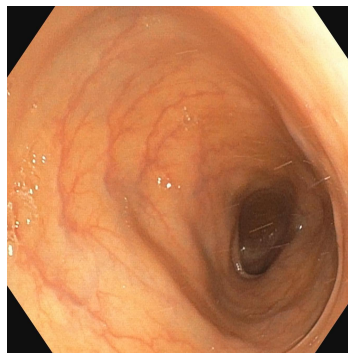

[5]



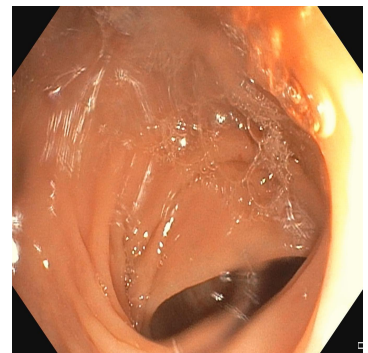

[6]



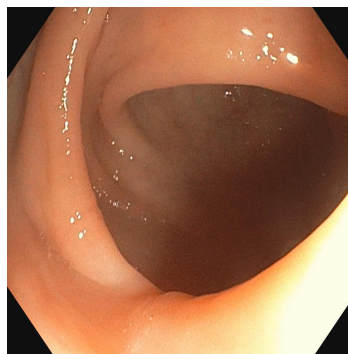

[7]



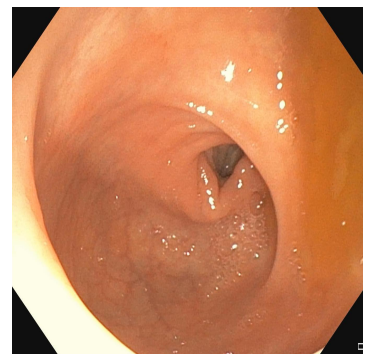

[8]

Signature \_\_\_\_\_ นายแพทย์เกตุ ชูพันธ์

Reported by EndoCAPTURE