



โรงพยาบาลศรีสังวรสุโขทัย

ถ.จรตวิสิทธิ์ หมู่ 8 ตำบล/แขวง คลองตาล อำเภอ/เขต ศรีสำโรง จังหวัด
สุโขทัย 64120

HN : 0344010

Name : นายพิง ปริมาณ

Gender : ชาย

Age : 67 ปี

Operation Date : 05-07-2568 (10:25:25)

โครงการคัดกรองมะเร็งลำไส้ (Colonoscopy Screening)

Screening Report (Colonoscopy)

ENDOSCOPIST

นพ.รณชัย พูลล้น

ASSISTANTS

N/A

ATTENDENT

PATIENT IN: 10:25:25

OPERATION TIME : 10:25:25 - 11:01:52 (36
Minutes)

WITHDRAWAL TIME :

INSERTION TIME :

PLACE :

ENDOSCOPE USED : medica SN 00000 [medica]

BRIEF HISTORY :

INDICATION :

ANESTHESIA : N/A

MEDICATION : N/A

Boston Bowel Prep Score : A (SUCCESS)

BOWEL PREPARATION : None

TECHNIQUE : CO2 Sufflation

FINDINGS:

Anal canal:

Unremarkable

Rectum:

Circumferential mass at
upper rectum 15 cm from
AV

Sigmoid Colon:

Small sessile polyp at
rectosigmoid colon

Descending Colon:

Unremarkable

Splenic flexure:

Unremarkable

Transverse Colon:

Unremarkable

Hepatic flexure:

Small sessile polyp

Ascending Colon:

Unremarkable

Appendiceal Orifice:

Unremarkable

Cecum:

Unremarkable

Terminal ileum:

N/A

POST-DIAGNOSTIC

Rectal mass

Multiple colonic polyp

PROCEDURE

4523 Colonoscopy

4542 Polypectomy

4525 Biopsy

SPECIMEN : 3 bottles Bottle

COMPLICATION : No Immediate Complication

ESTIMATED BLOOD LOSS : N/A

BLOOD TRANSFUSION : N/A

PLAN : N/A



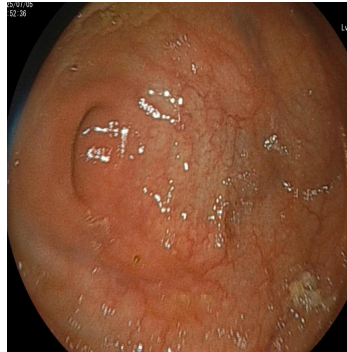

[1]Cecum



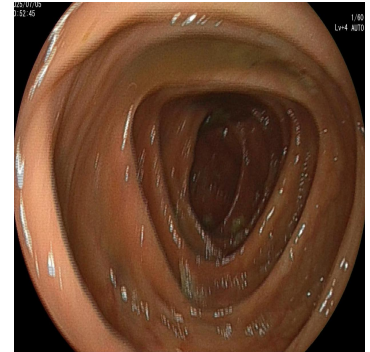

[2]Ascending Colon



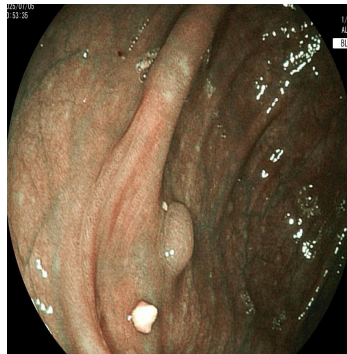

[3]Hepatic flexure



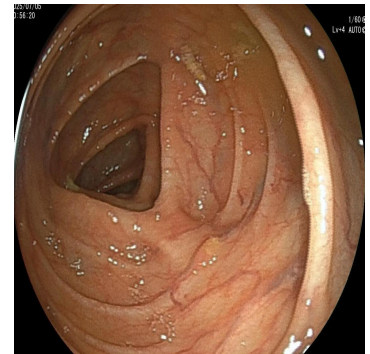

[4]Transverse Colon



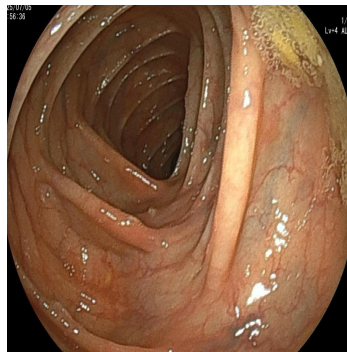

[5]Splenic flexure



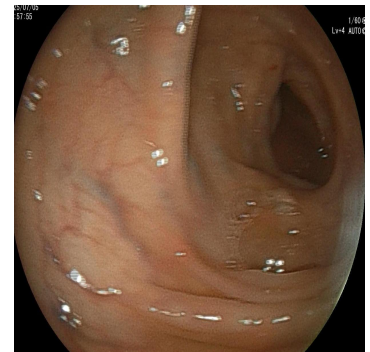

[6]Descending Colon



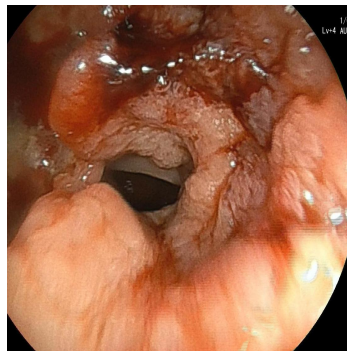

[7]Rectum
Upper rectum



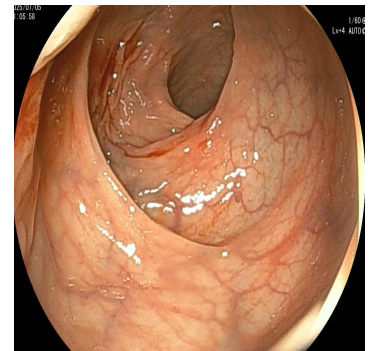

[8]Lower rectum

Signature

นพ.รณชัย พูลล้น

Reported by EndoCAPTURE