



โรงพยาบาลศรีสังวรสุโขทัย

ถ.จระดวิถีทอง หมู่ 8 ตำบล/แขวง คลองตาล อำเภอ/เขต ศรีสำโรง จังหวัด
สุโขทัย 64120

HN : 0356070

Name : นายเอกชัย พุ่มโต

Gender : ชาย

Age : 57 ปี

Operation Date : 21-06-2568 (12:36:08)

โครงการคัดกรองมะเร็งลำไส้ (Colonoscopy Screening)

Screening Report (Colonoscopy)

ENDOSCOPIST

นายแพทย์เกตุ ชูพันธ์

ASSISTANTS

N/A

ATTENDENT

PATIENT IN: 12:36:08

OPERATION TIME : 12:36:08 - 12:48:06 (11
Minutes)

WITHDRAWAL TIME :

INSERTION TIME :

PLACE : Station 1

ENDOSCOPE USED : medica SN 00000 [medica]

BRIEF HISTORY : FIT test +ve

INDICATION : Fit Positive

ANESTHESIA : IV sedation

MEDICATION : Dormicum 2.5 mg.
Fentanyl 50 mcg.

PRE-DIAGNOSTIC : FIT test +ve

Boston Bowel Prep Score : -

BOWEL PREPARATION : Good

TECHNIQUE : None

FINDINGS:

Anal canal:	Normal
Rectum:	Normal
Sigmoid Colon:	Normal
Descending Colon:	Normal
Splenic flexure:	Normal
Transverse Colon:	Normal
Hepatic flexure:	Normal
Ascending Colon:	Normal
Appendiceal Orifice:	Normal
Cecum:	Normal
Terminal ileum:	Normal

POST-DIAGNOSTIC

Normal Colonoscopy

PROCEDURE

4523 Colonoscopy

COMPLICATION : No Immediate Complication

ESTIMATED BLOOD LOSS : N/A

BLOOD TRANSFUSION : N/A

PLAN : N/A



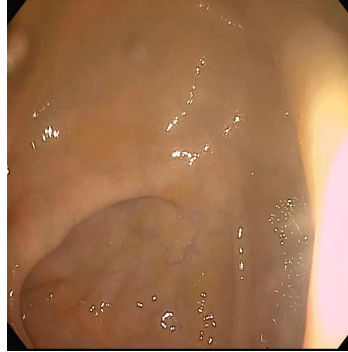

[1]



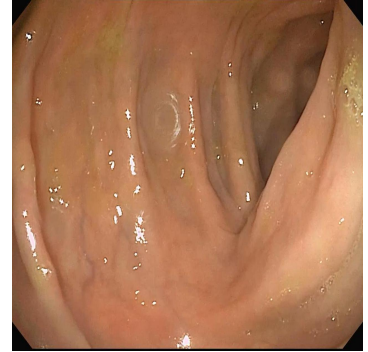

[2]



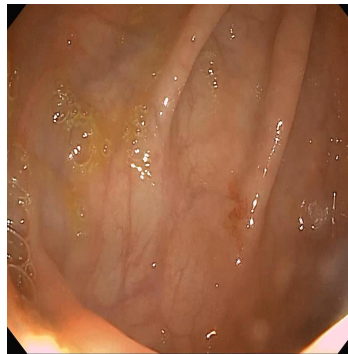

[3]



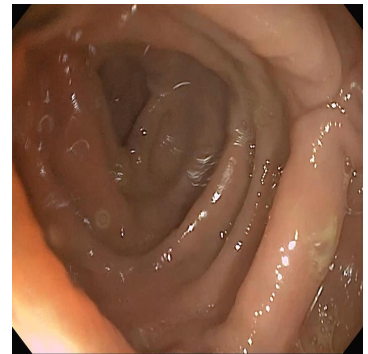

[4]



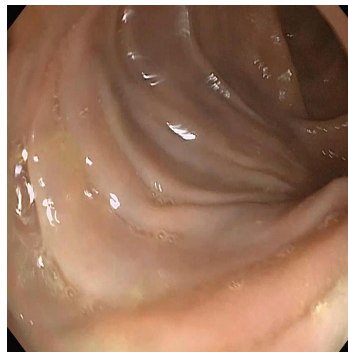

[5]



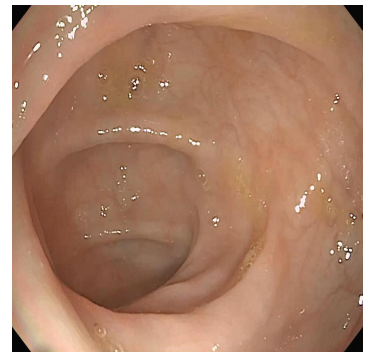

[6]



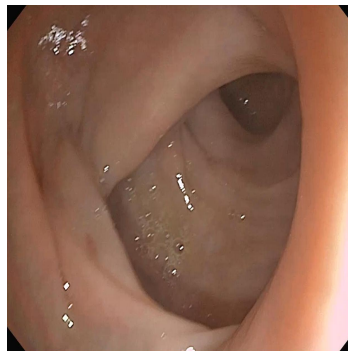

[7]



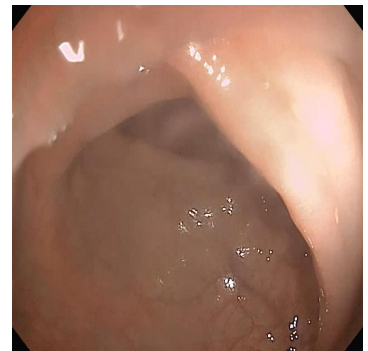

[8]

Signature _____ นายแพทย์เกตุ ชูพันธ์

Reported by EndoCAPTURE