



โรงพยาบาลศรีสังวรสุโขทัย

ถ.จรตวิสิทธิ์ถ่อง หมู่ 8 ตำบล/แขวง คลองตาล อำเภอ/เขต ศรีสำโรง จังหวัด
สุโขทัย 64120

HN : 0416199

Name : นายสมบัติ น่วมแหลม

Gender : ชาย

Age : 53 ปี

Operation Date : 24-05-2568 (13:48:49)

โครงการคัดกรองมะเร็งลำไส้ (Colonoscopy Screening)

Screening Report (Colonoscopy)

ENDOSCOPIST

นายแพทย์เกตุ ชูพันธ์

ASSISTANTS

N/A

ATTENDENT

PATIENT IN: 13:48:49

OPERATION TIME : 13:48:49 - 13:56:47 (7 Minutes)

WITHDRAWAL TIME :

INSERTION TIME :

PLACE :

ENDOSCOPE USED : medica SN 00000 [medica]

BRIEF HISTORY : FIT test +ve; อาการปกติ

INDICATION : CRC screening

ANESTHESIA : IV sedation

MEDICATION : Dormicum 2.5 mg.

Fentanyl 25 mcg.

PRE-DIAGNOSTIC : FIT test +ve

BOWEL PREPARATION : Excellent

TECHNIQUE : None

FINDINGS:

Anal canal:	Normal
Rectum:	Normal
Sigmoid Colon:	Normal
Descending Colon:	Normal
Splenic flexure:	Normal
Transverse Colon:	Normal
Hepatic flexure:	Normal
Ascending Colon:	Normal
Appendiceal Orifice:	Normal
Cecum:	Normal
Terminal ileum:	Normal

POST-DIAGNOSTIC

Normal Colonoscopy

PROCEDURE

4523 Colonoscopy

COMPLICATION : None Complication

ESTIMATED BLOOD LOSS : N/A

BLOOD TRANSFUSION : N/A

PLAN : N/A



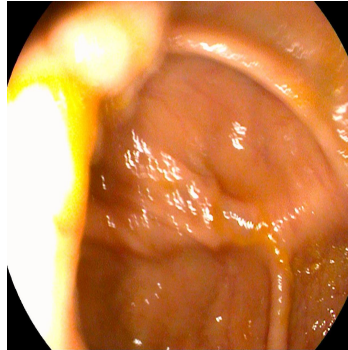

[1]Cecum



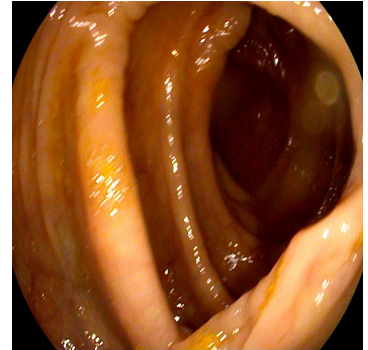

[2]Ascending Colon



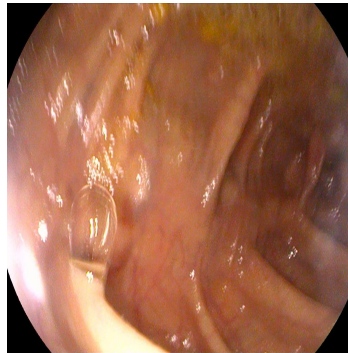

[3]Hepatic flexure



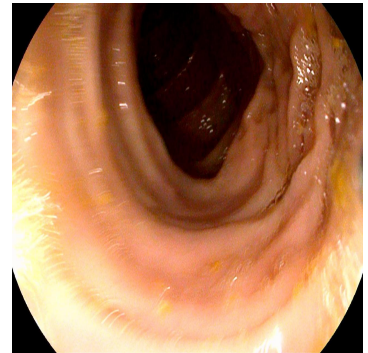

[4]Transverse Colon



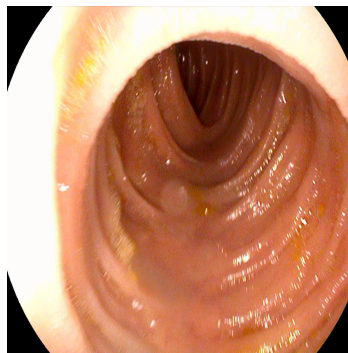

[5]Splenic flexure



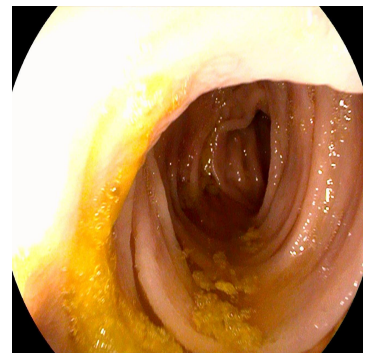

[6]Descending Colon



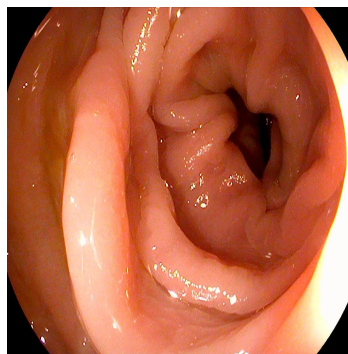

[7]Sigmoid Colon



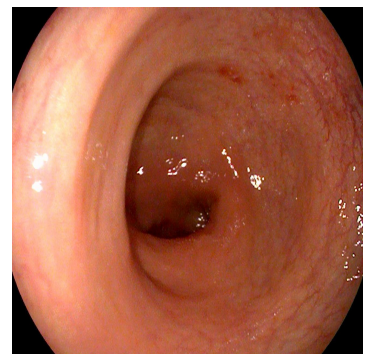

[8]Rectum

Signature _____ นายแพทย์เกตุ ชูพันธ์

Reported by EndoCAPTURE