



โรงพยาบาลศรีสังวรสุโขทัย

ถ.จรดวิถีถ่อง หมู่ 8 ตำบล/แขวง คลองตาล อำเภอ/เขต ศรีสำโรง จังหวัด
สุโขทัย 64120

HN : 0416474

Name : นางสาวองค์ ราชพริ้ง

Gender : หญิง

Age : 65 ปี

Operation Date : 05-07-2568 (11:40:28)

โครงการคัดกรองมะเร็งลำไส้ (Colonoscopy Screening)

Screening Report (Colonoscopy)

ENDOSCOPIST

นพ.รณชัย พูลล้น

ASSISTANTS

N/A

ATTENDENT

PATIENT IN: 11:40:28

OPERATION TIME : 11:40:28 - 12:10:02 (29
Minutes)

WITHDRAWAL TIME :

INSERTION TIME :

PLACE :

ENDOSCOPE USED : medica SN 00000 [medica]

BRIEF HISTORY : FIT test positive, no symptom

INDICATION : Fit Positive

ANESTHESIA : N/A

MEDICATION : Dormicum 2.5 mg.

Fentanyl 25 mcg.

PRE-DIAGNOSTIC : FIT test positive, no symptom

Boston Bowel Prep Score : A (SUCCESS)

BOWEL PREPARATION : None

TECHNIQUE : CO2 Sufflation

FINDINGS:

Anal canal:	Unremarkable
Rectum:	Unremarkable
Sigmoid Colon:	Unremarkable
Descending Colon:	Unremarkable
Splenic flexure:	Unremarkable
Transverse Colon:	Unremarkable
Hepatic flexure:	Unremarkable
Ascending Colon:	Unremarkable
Appendiceal Orifice:	Unremarkable
Cecum:	Unremarkable
Terminal ileum:	N/A

POST-DIAGNOSTIC

Normal Colonoscopy

PROCEDURE

4523 Colonoscopy

COMPLICATION : No Immediate Complication

ESTIMATED BLOOD LOSS : N/A

BLOOD TRANSFUSION : N/A

PLAN : N/A



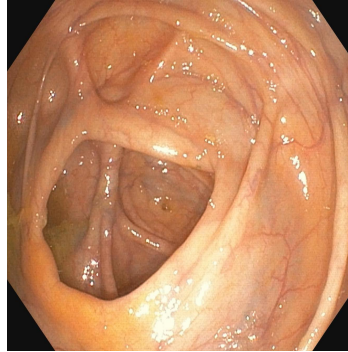

[1]Cecum



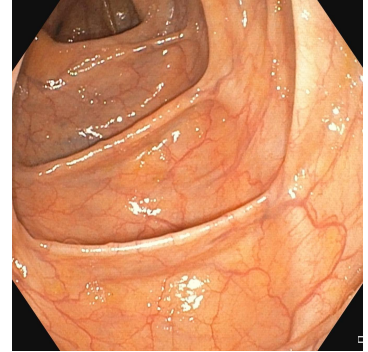

[2]Ascending Colon



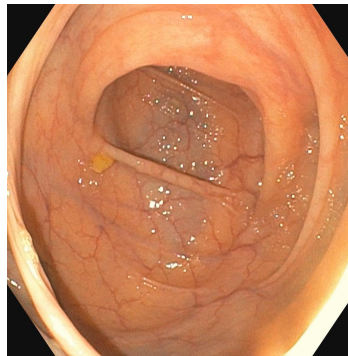

[3]Hepatic flexure



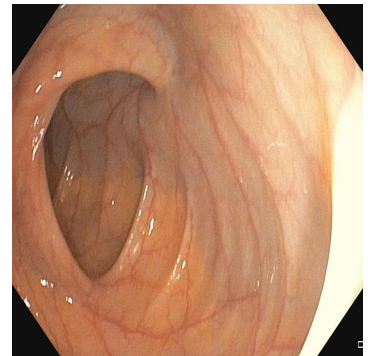

[4]Splenic flexure



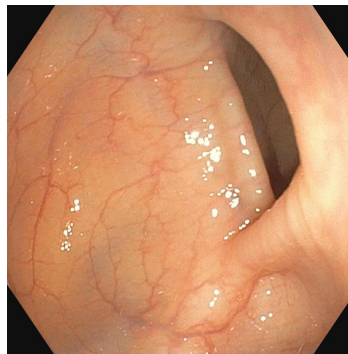

[5]Descending Colon



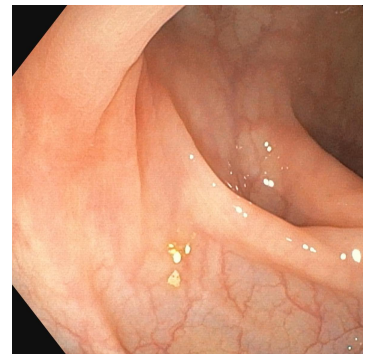

[6]Sigmoid Colon



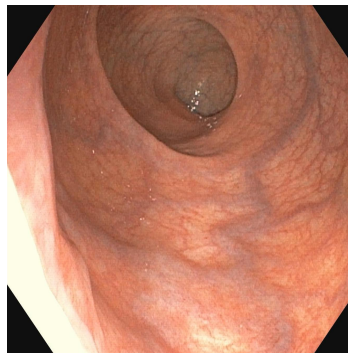

[7]Anal canal

Signature

นพ.รณชัย พูลล้น

Reported by EndoCAPTURE