



โรงพยาบาลศรีสังวรสุโขทัย

ถ.จระดวิถีทอง หมู่ 8 ตำบล/แขวง คลองตาล อำเภอ/เขต ศรีสำโรง จังหวัด
สุโขทัย 64120

HN : 0416603

Name : นางสาวประนอม เข็มขัน

Gender : หญิง

Age : 56 ปี

Operation Date : 21-06-2568 (13:28:14)

โครงการคัดกรองมะเร็งลำไส้ (Colonoscopy Screening)

Screening Report (Colonoscopy)

ENDOSCOPIST

นพ.รณชัย พูลล้น

ASSISTANTS

N/A

ATTENDENT

PATIENT IN: 13:28:14

OPERATION TIME : 13:28:14 - 13:56:41 (28
Minutes)

WITHDRAWAL TIME :

INSERTION TIME :

PLACE :

ENDOSCOPE USED : medica SN 00000 [medica]

BRIEF HISTORY : FIT test positive, no symptom

INDICATION : Fit Positive

ANESTHESIA : IV sedation

MEDICATION : Dormicum 2 mg.
Fentanyl 25 mcg.

PRE-DIAGNOSTIC : Fit test positive

Boston Bowel Prep Score : -

BOWEL PREPARATION : Good Xubil

TECHNIQUE : CO2 Sufflation

FINDINGS:

Anal canal: Normal
Rectum: Normal
Sigmoid Colon: Multiple diverticuli
Descending Colon: Polyp at descending
colon, multiple diverticuli
Splenic flexure: Normal
Transverse Colon: Normal
Hepatic flexure: Normal
Ascending Colon: Normal
Appendiceal Orifice: Normal
Cecum: Normal
Terminal ileum: Normal

POST-DIAGNOSTIC

K635 Colonic polyp

K573 Diverticulitis/Diverticulosis/Diverticulum

PROCEDURE

4542 Polypectomy

SPECIMEN : polyp at descending colon 1 Bottle

COMPLICATION : No Immediate Complication

ESTIMATED BLOOD LOSS : N/A

BLOOD TRANSFUSION : N/A

PLAN : N/A



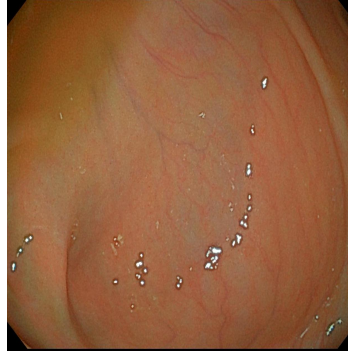

[1]Cecum



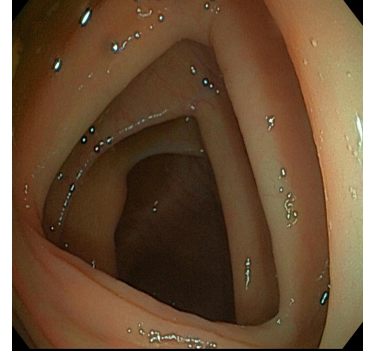

[2]Ascending Colon



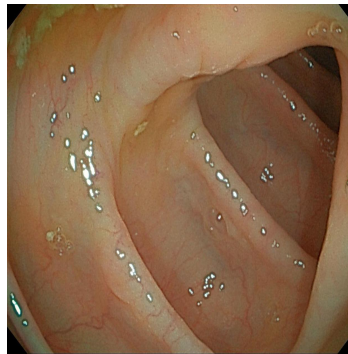

[3]Hepatic flexure



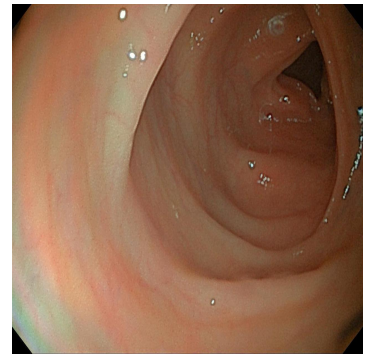

[4]Transverse Colon



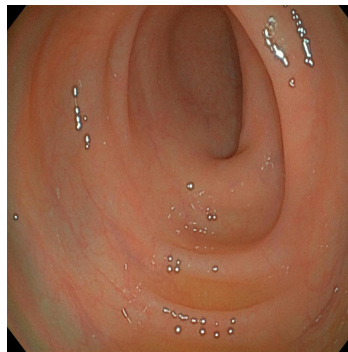

[5]Splenic flexure



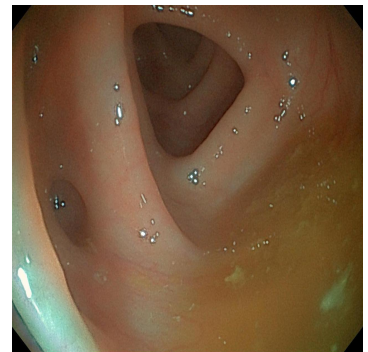

[6]Descending Colon



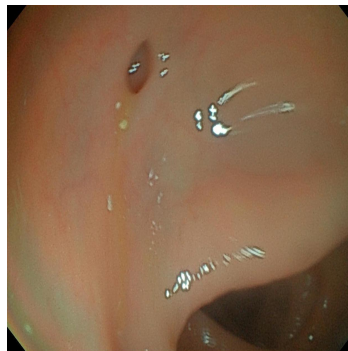

[7]Sigmoid Colon



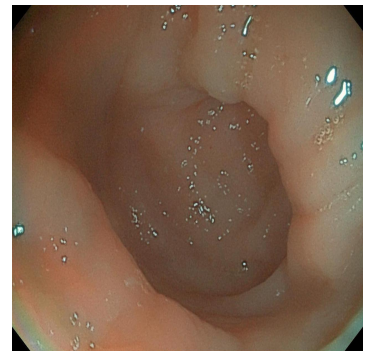

[8]Rectum

Signature _____ นพ.รณชัย พูลล้น

Reported by EndoCAPTURE