



โรงพยาบาลเพชรบูรณ์

203 ถ.สามัคคีชัย หมู่ - ตำบล/แขวง ในเมือง อำเภอ/เขต เมืองเพชรบูรณ์
จังหวัด เพชรบูรณ์ 67000

HN : 0022034

Name : นางพุดรา กำแพงงาม

Gender : หญิง

Age : 66 ปี

Operation Date : 14-06-2568 (12:51:49)

โครงการคัดกรองมะเร็งลำไส้ (Colonoscopy Screening)

Screening Report (Colonoscopy)

ENDOSCOPIST

ASSISTANTS

ATTENDENT

นพ.วรวัฒน์ แสงวิภาสณภาพ N/A

PATIENT IN: 12:51:49

OPERATION TIME : 12:51:49 - 14:33:14 (101 Minutes)

WITHDRAWAL TIME : 13:00:32 - 14:33:14 (92 Minutes)

INSERTION TIME : 12:51:49 - 13:00:32 (8 Minutes)

PLACE :

ENDOSCOPE USED : medica SN 00000 [medica]

BRIEF HISTORY :

INDICATION : Fit Positive

ANESTHESIA : N/A

MEDICATION : N/A

Boston Bowel Prep Score : A (SUCCESS)

BOWEL PREPARATION : Good Niflec

TECHNIQUE : 2nd forward view right sided colon

FINDINGS:

Anal canal:

Normal

Rectum:

Normal

Sigmoid Colon:

A 0.5 cm-sized sessile polyp (NICEII), A 2.5 cm-sized pedunculated polyp (NICEII) and A 2.5 cm-sized sessile polyp (NICE II) with LST were seen. CSP, HSP with 1-hemoclip and Piecemeal EMR with 2-hemoclip were done.

Descending Colon:

A 0.5 cm-sized sessile polyp (NICEII) was seen. CSP was done.

Splenic flexure:

A 0.5 cm-sized sessile polyp (NICEII) was seen. CSP was done.

Transverse Colon:

Eight, 0.5-1 cm-sized sessile polyps (NICEII) were seen. CSP was done all.

Hepatic flexure:

A 0.5 cm-sized sessile polyp (NICEII) was seen. CSP was done.

Ascending Colon:

Four, 0.5-1 cm-sized sessile polyps (NICEII) were seen. CSP was done all.

Appendiceal Orifice: Normal

Cecum:

Normal

Terminal ileum:

Normal

POST-DIAGNOSTIC

K635 Colonic polyp

PROCEDURE

Polypectomy with Cold snare Hemoclip 3 pcs.

4836 EMR

SPECIMEN : as above Bottle

COMPLICATION : No Immediate Complication

ESTIMATED BLOOD LOSS : N/A

BLOOD TRANSFUSION : N/A

PLAN : N/A



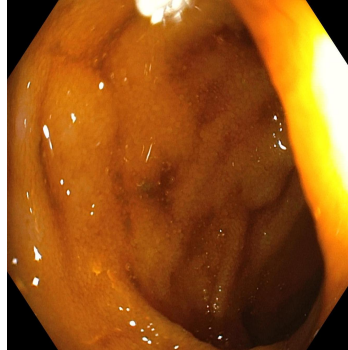

[1]Terminal ileum



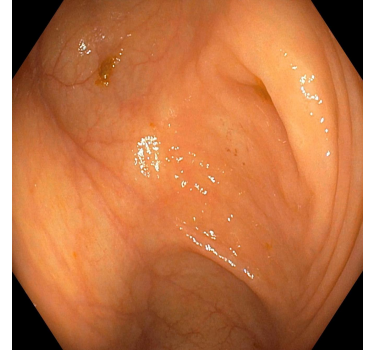

[2]Cecum



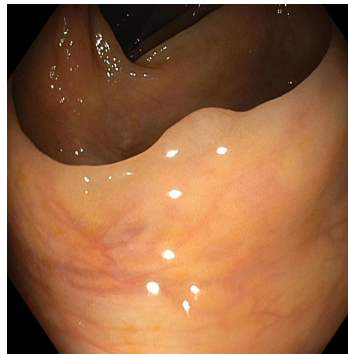

[3]Ascending Colon



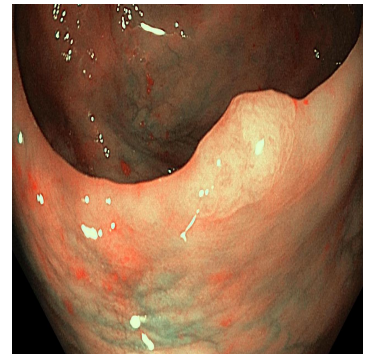

[4]Ascending Colon



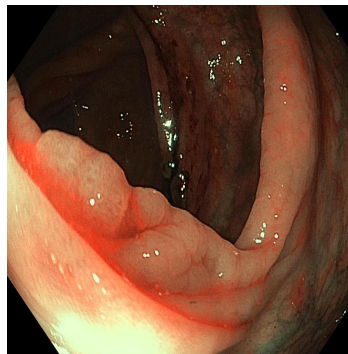

[5]Hepatic flexure



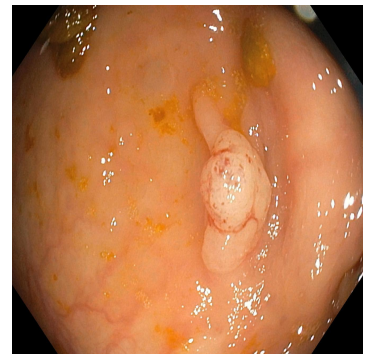

[6]Transverse Colon



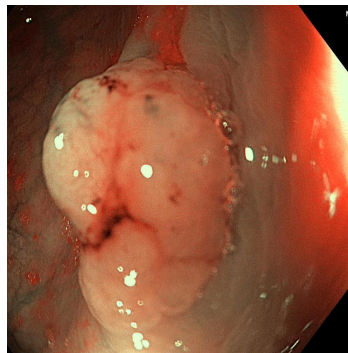

[7]Transverse Colon



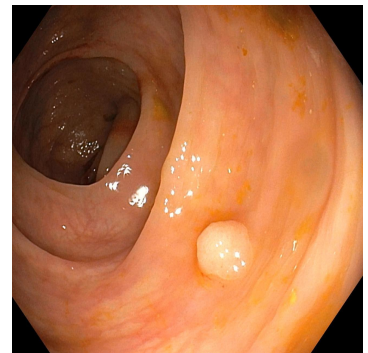

[8]Transverse Colon

Signature

นพ.วรวัฒน์ แสงวิภาสณภาพ

Reported by EndoCAPTURE



โรงพยาบาลเพชรบูรณ์

203 ถ.สามัคคีชัย หมู่ - ตำบล/แขวง ในเมือง อำเภอ/เขต เมืองเพชรบูรณ์
จังหวัด เพชรบูรณ์ 67000

HN : 0022034

Name : นางพุดรา กำแพงงาม

Gender : หญิง

Age : 66 ปี

Operation Date : 14-06-2568 (12:51:49)

โครงการคัดกรองมะเร็งลำไส้ (Colonoscopy Screening)
Screening Report (Colonoscopy)



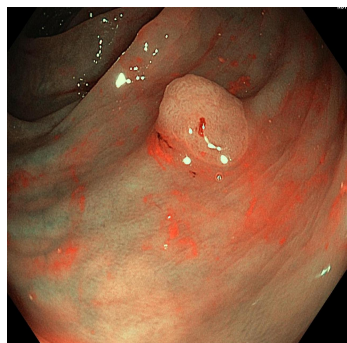

[9] Transverse Colon



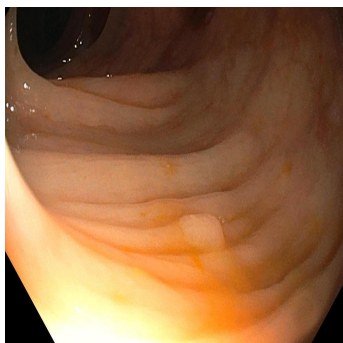

[10] Transverse Colon



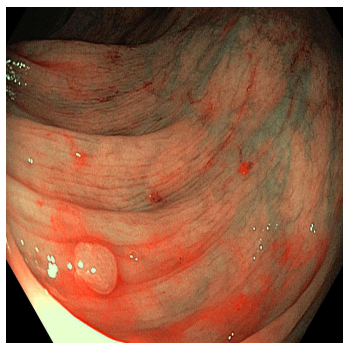

[11] Transverse Colon



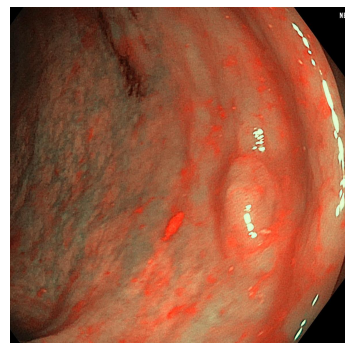

[12] Transverse Colon



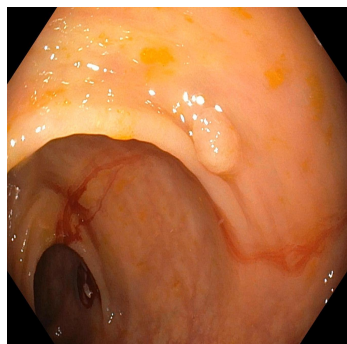

[13] Transverse Colon



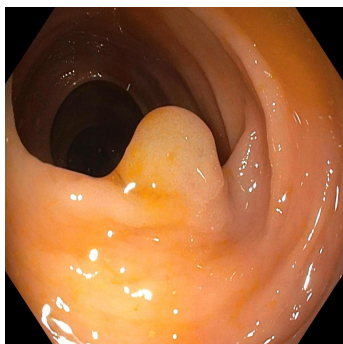

[14] Transverse Colon



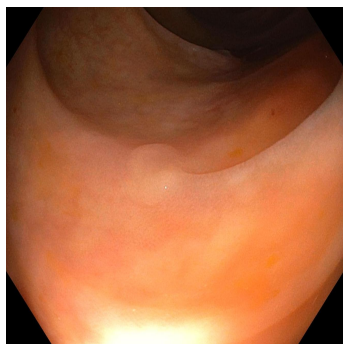

[15] Splenic flexure



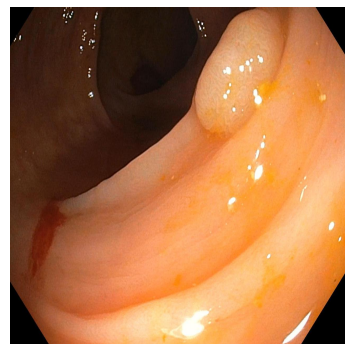

[16] Descending Colon



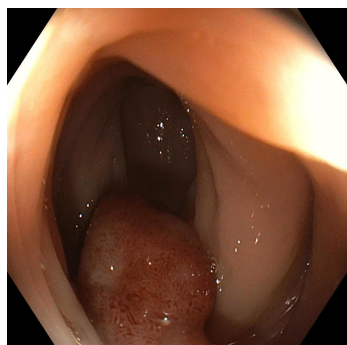

[17] Sigmoid Colon



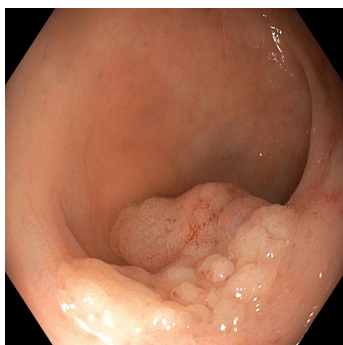

[18] Sigmoid Colon



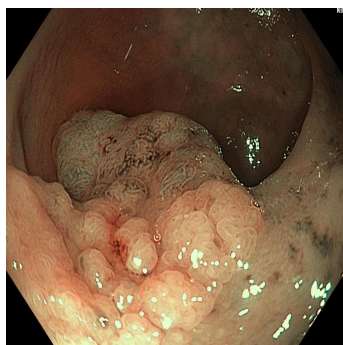

[19] Sigmoid Colon



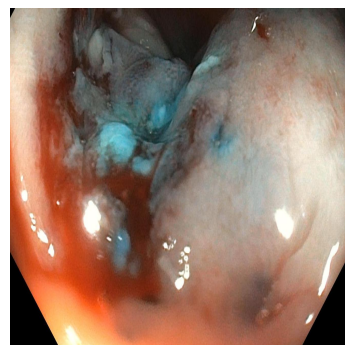

[20] Sigmoid Colon



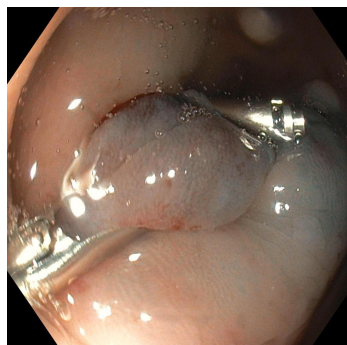

[21] Sigmoid Colon



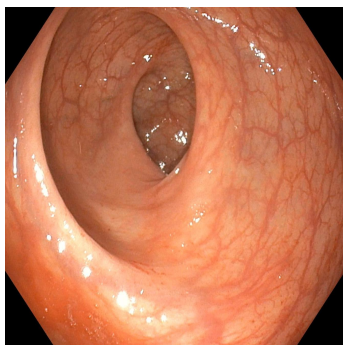

[22] Rectum



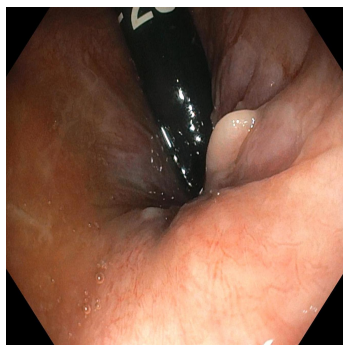

[23] Rectum

Signature

พ.ว.รวิวัฒน์ แสงวิภาสภาวส

Reported by EndoCAPTURE